

肺科临床读片

(下 册)

(胸 片 部 分)

许学受 编著

592
593
2
2.51

人民卫生出版社

肺科临床读片

(下 册)

胸 片 部 分

许 学 受 编 著

人 民 卫 生 出 版 社



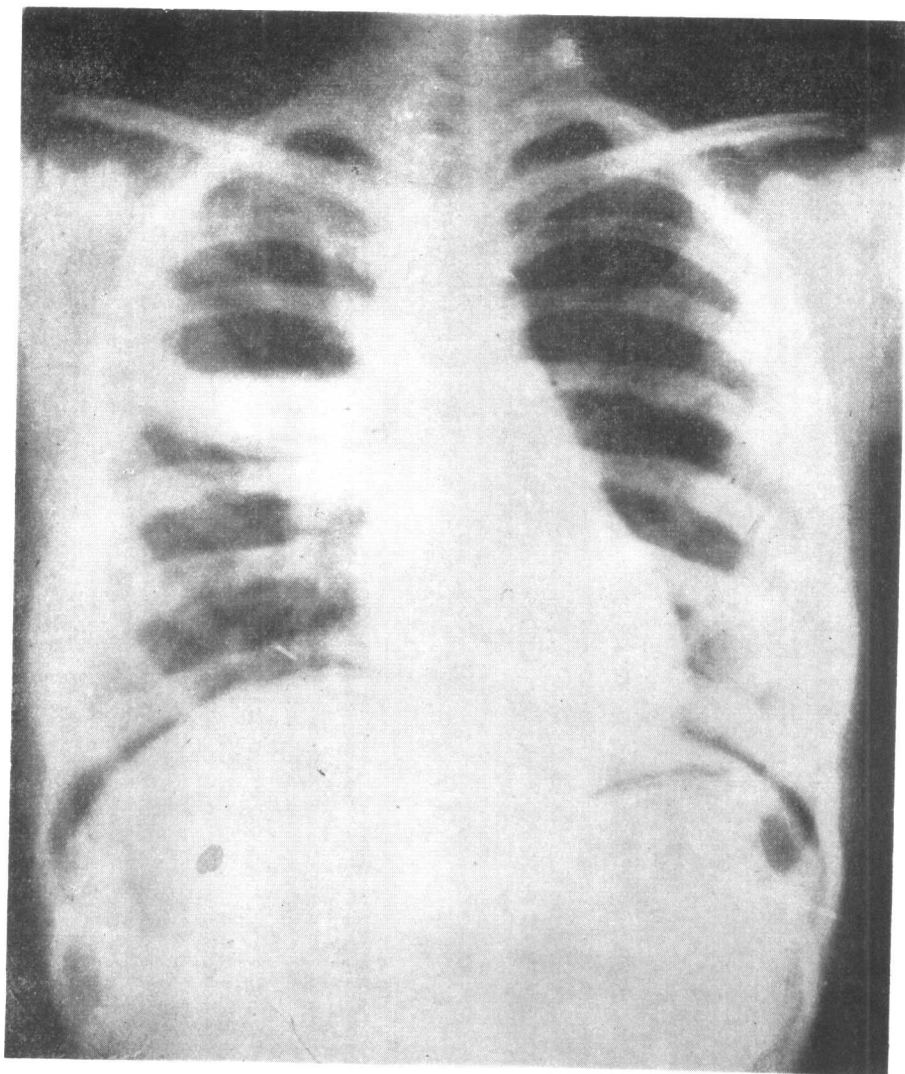

胸片 1



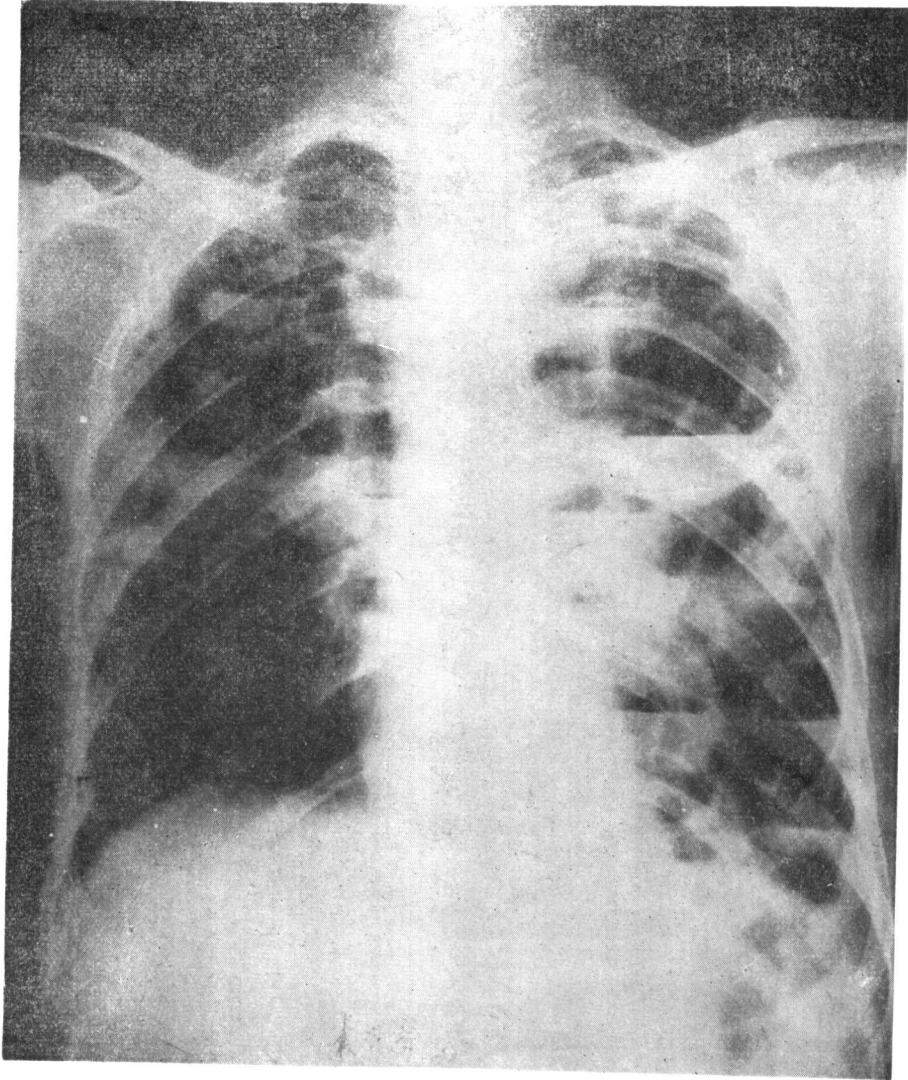

胸片 2



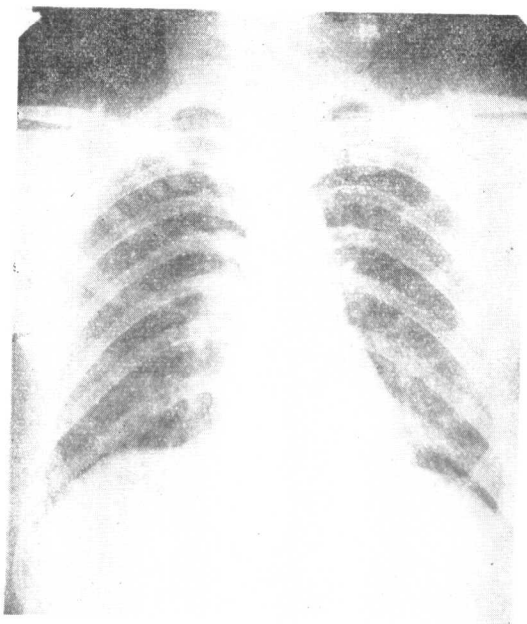

胸片 3



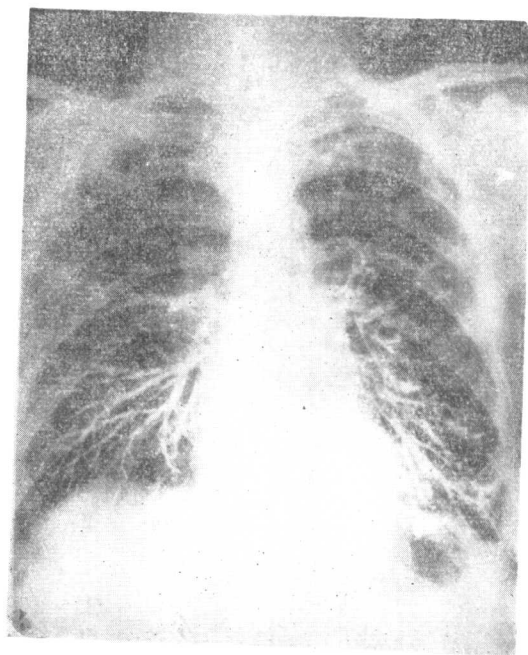

胸片 4



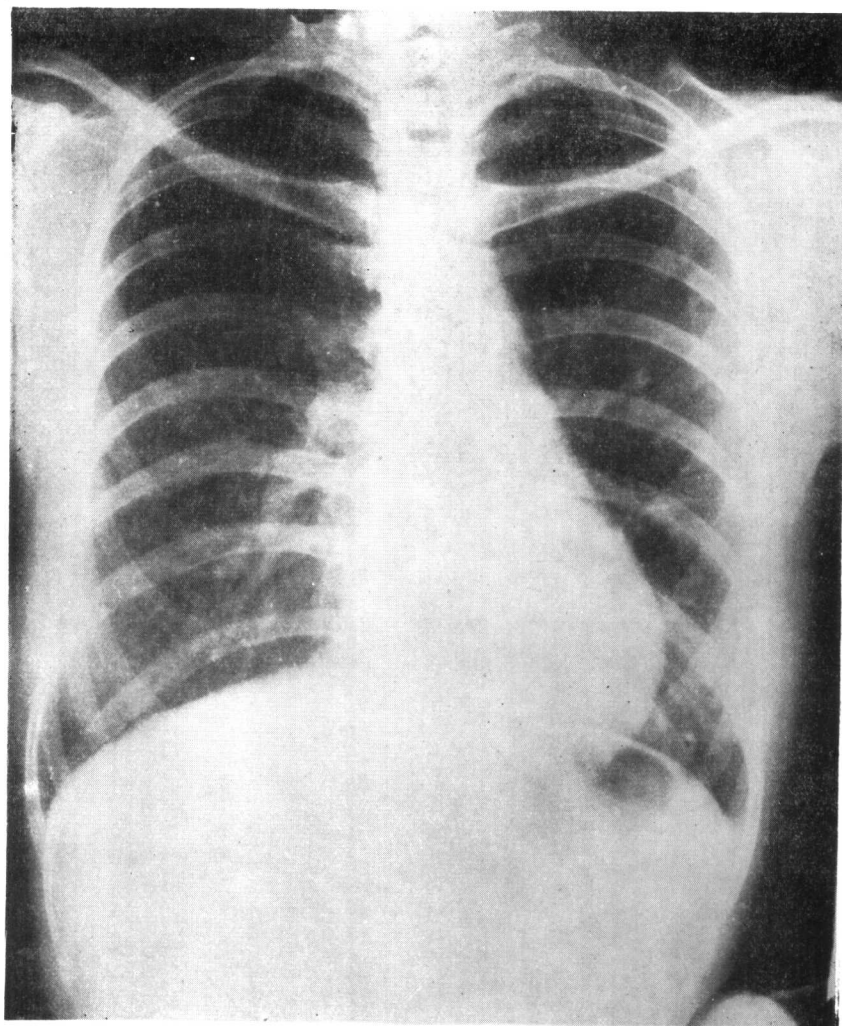

胸片 5



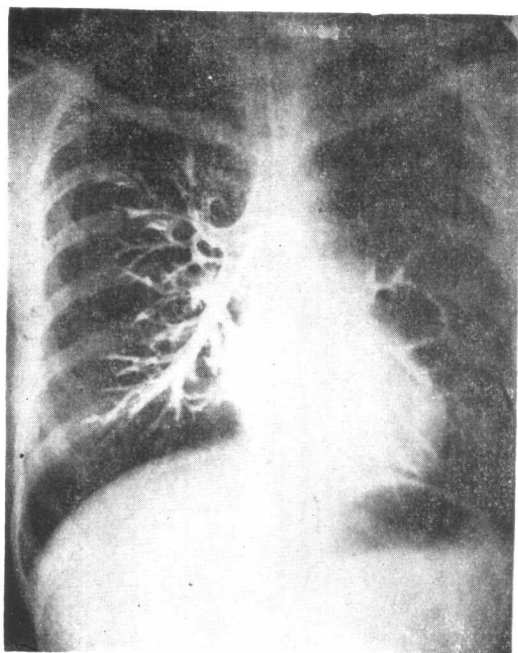

胸片 6



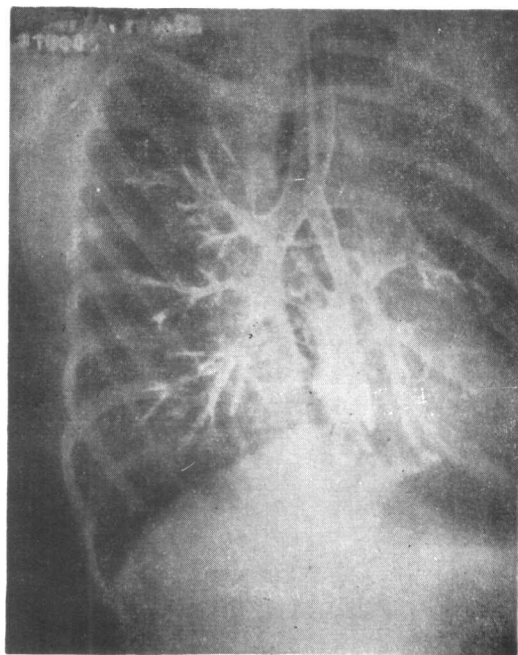

胸片 7



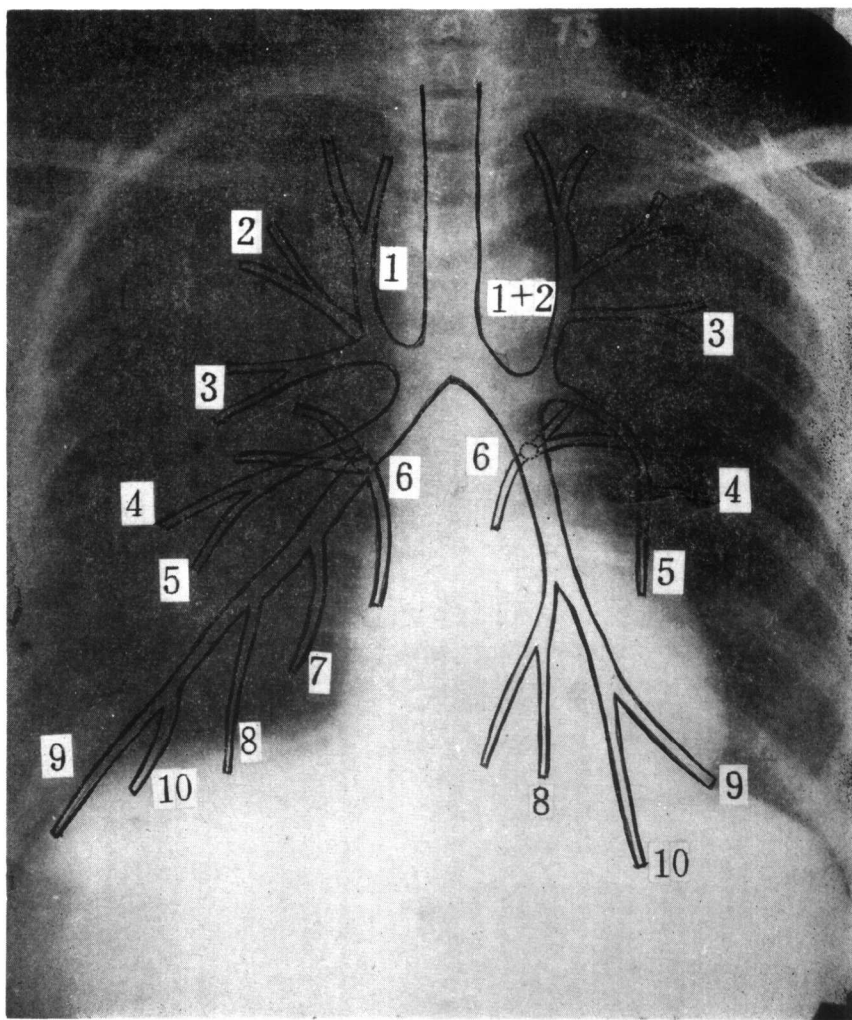

胸片 8 正常支气管分支的大概位置，后前位



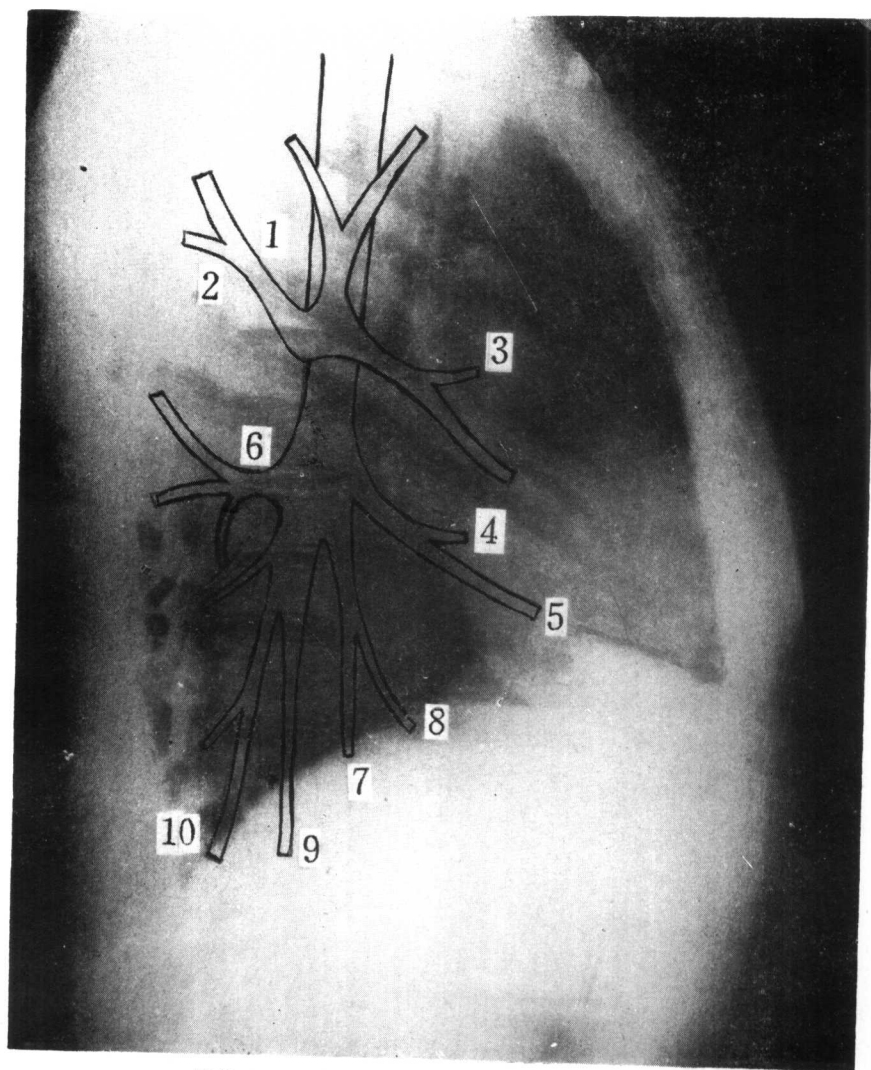

胸片 9 正常支气管分支的大概位置，右侧位



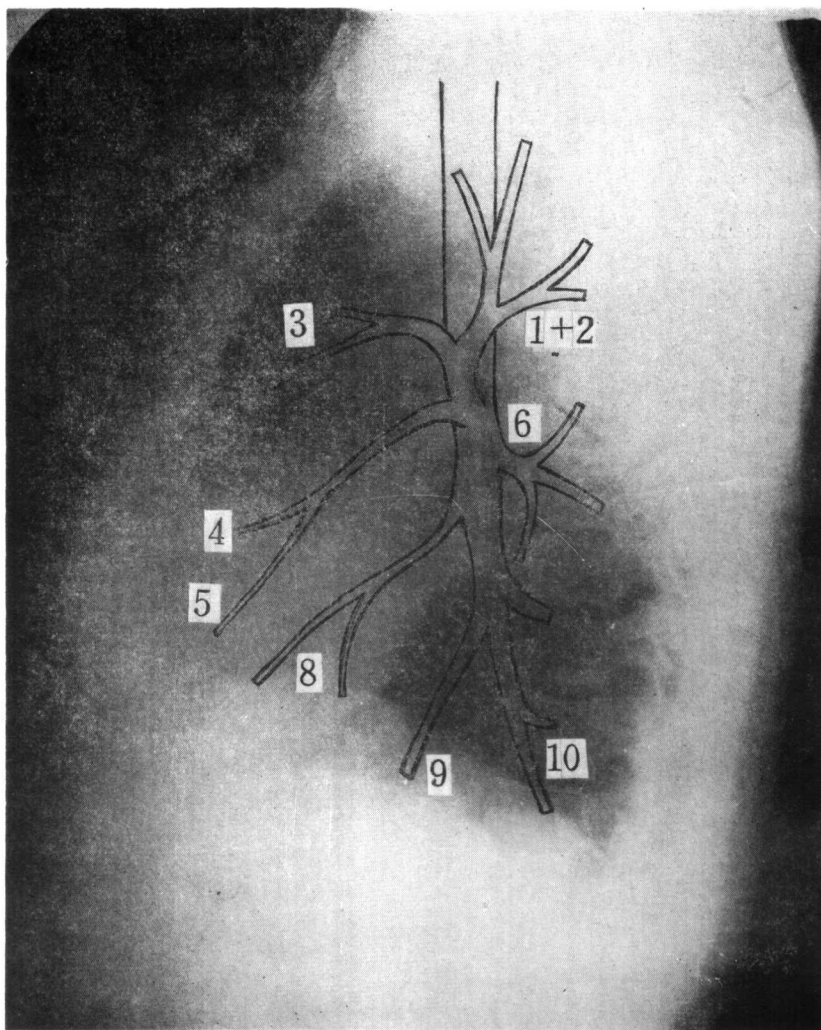

胸片 10 正常支气管分支的大概位置，左侧位



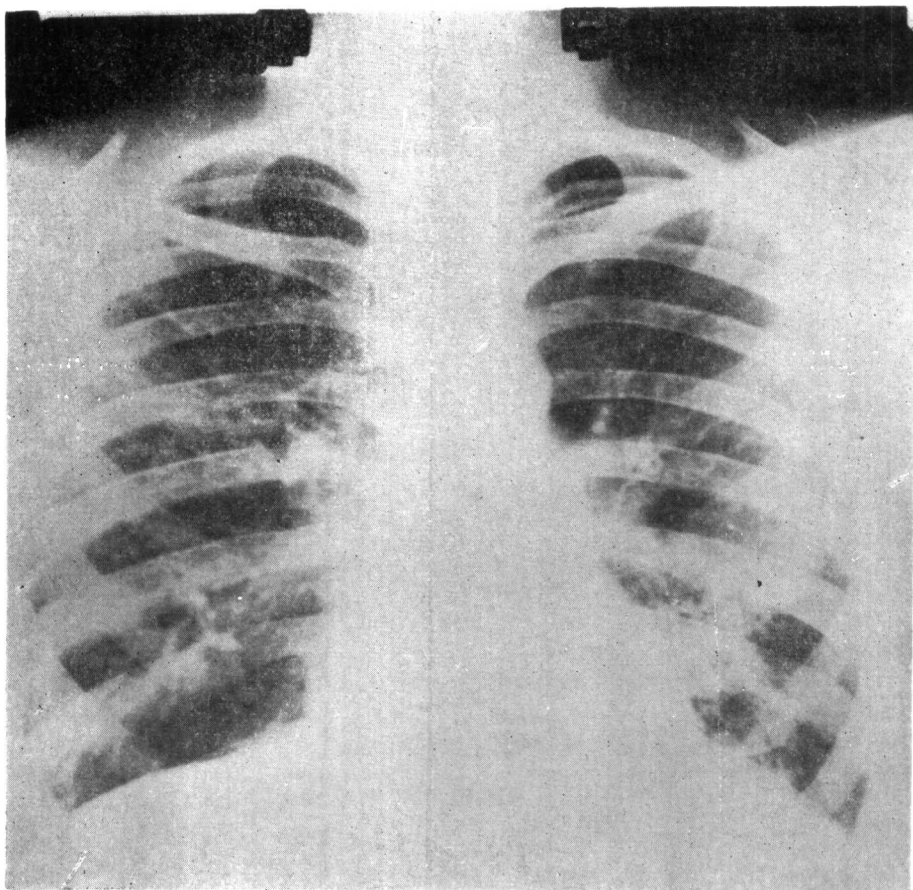

胸片 11



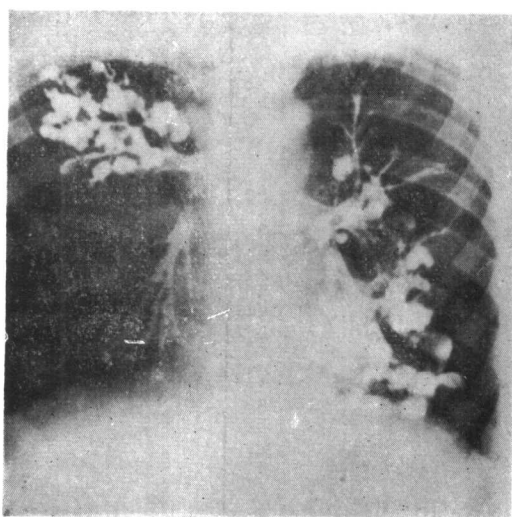

胸片 12



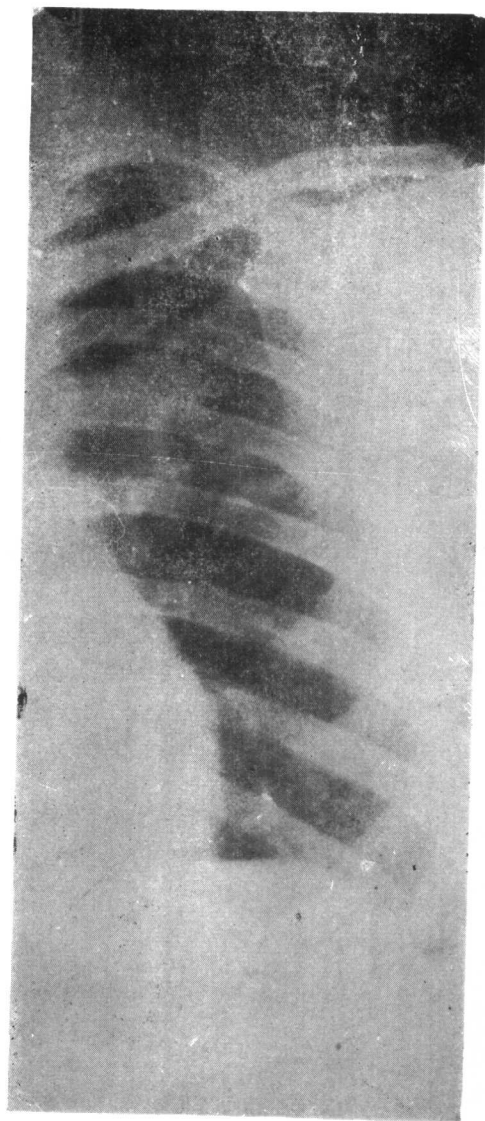

胸片 13



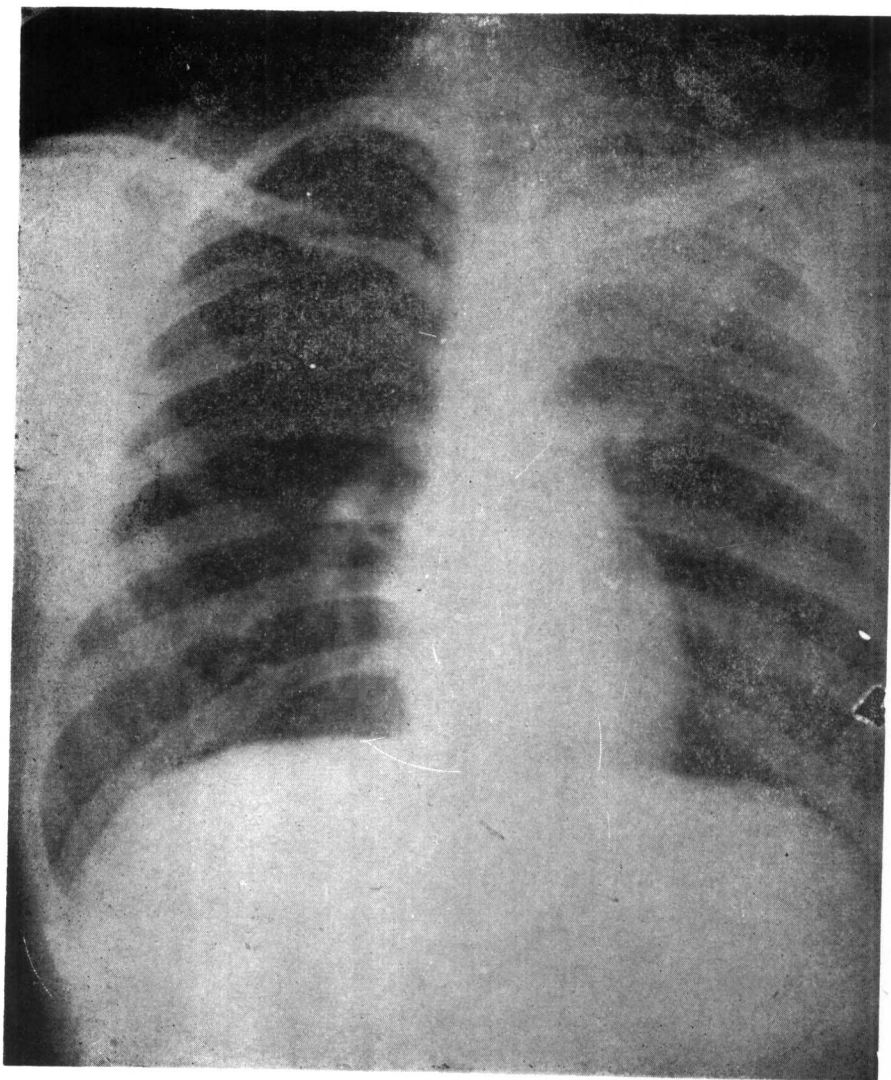

胸片 14



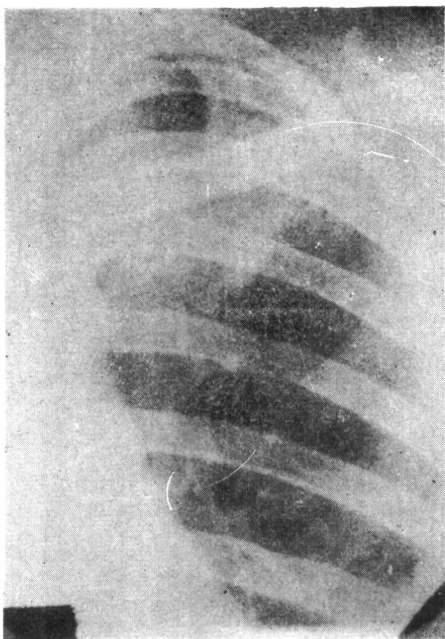

胸片 15



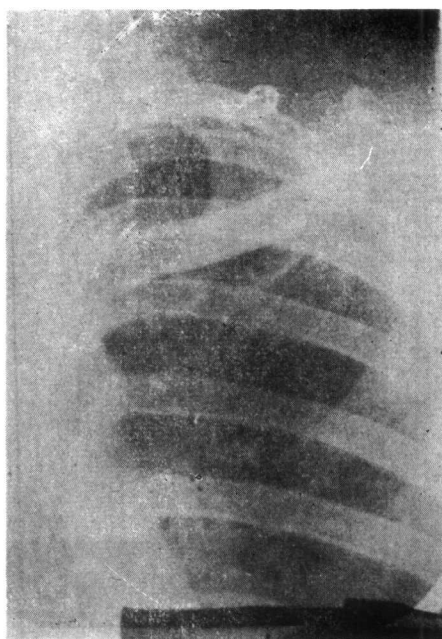

胸片 16



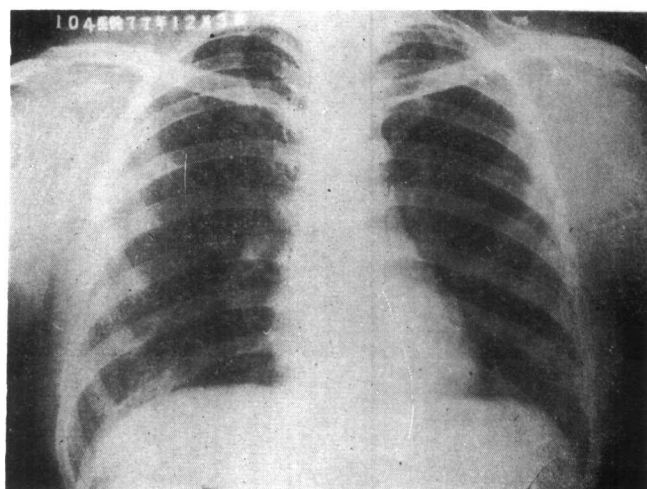

胸片 17



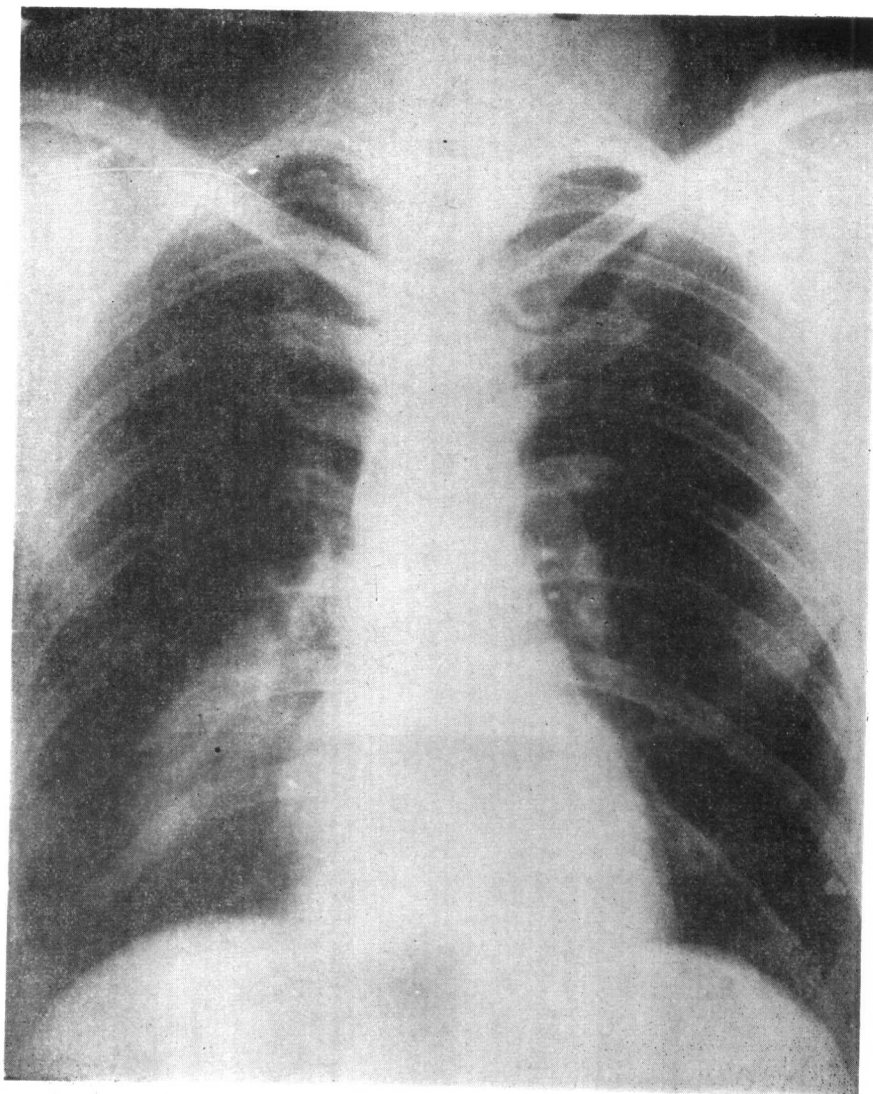

胸片 13



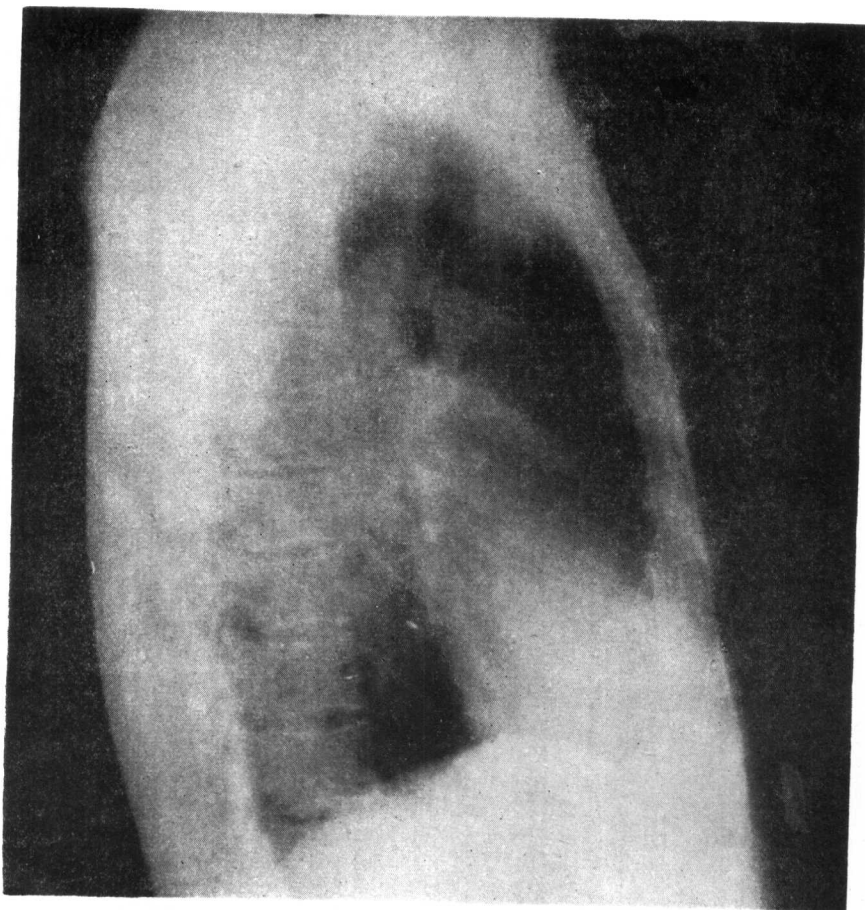

胸片 19



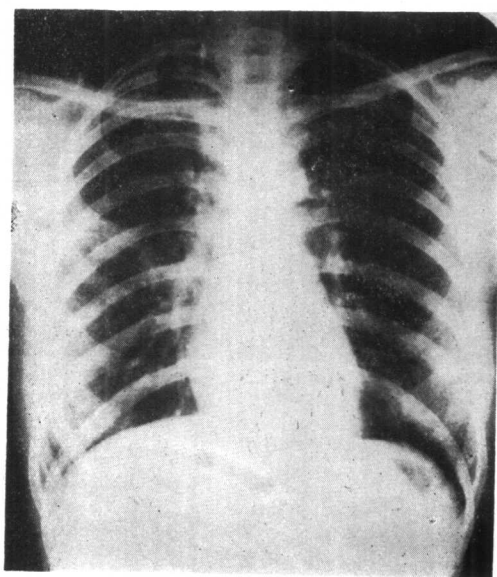

胸片 20



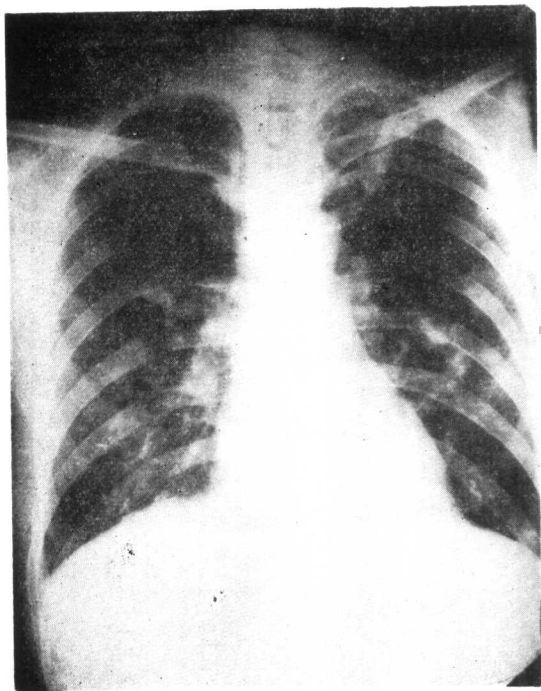

胸片 21



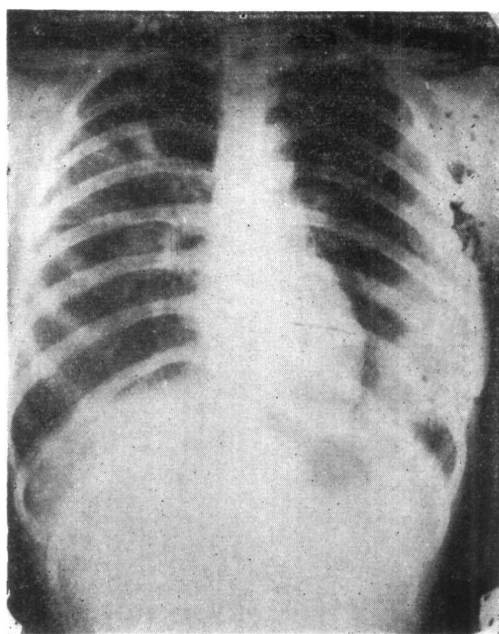

胸片 22



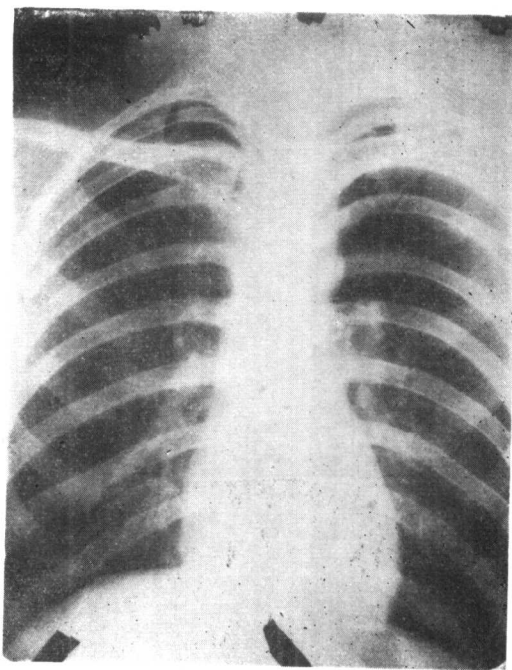

胸片 23