

Diabetes: Chronic Complications



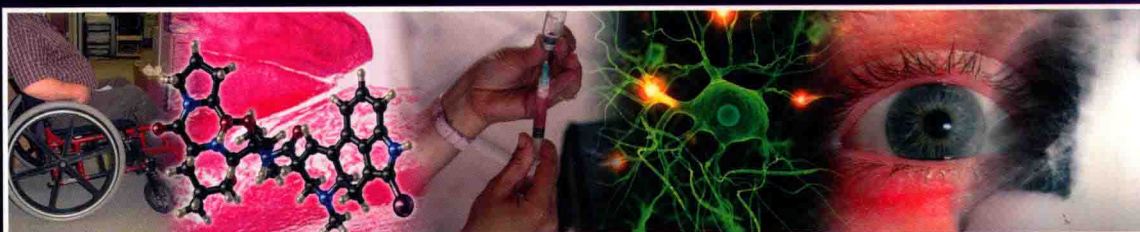

THIRD EDITION

Edited by Kenneth M. Shaw and Michael H. Cummings

 WILEY-BLACKWELL

Diabetes

Chronic Complications

EDITED BY

Kenneth M. Shaw MD, FRCP

Honorary Consultant Physician, Queen Alexandra Hospital, Portsmouth Hospitals NHS Trust;
Emeritus Professor of Medicine, University of Portsmouth, Portsmouth, UK

Michael H. Cummings MD, FRCP

Professor of Diabetes and Endocrinology, Academic Department of Diabetes and Endocrinology,
Portsmouth NHS Trust, Queen Alexandra Hospital, Portsmouth, UK

THIRD EDITION



WILEY-BLACKWELL

A John Wiley & Sons, Ltd., Publication

This edition first published 2012 ©1996, 2005, 2012 by John Wiley & Sons, Ltd.

Wiley-Blackwell is an imprint of John Wiley & Sons, formed by the merger of Wiley's global Scientific, Technical and Medical business with Blackwell Publishing.

Registered office: John Wiley & Sons, Ltd, The Atrium, Southern Gate, Chichester, West Sussex, PO19 8SQ, UK

Editorial offices: 9600 Garsington Road, Oxford, OX4 2DQ, UK
The Atrium, Southern Gate, Chichester, West Sussex, PO19 8SQ, UK
111 River Street, Hoboken, NJ 07030-5774, USA

For details of our global editorial offices, for customer services and for information about how to apply for permission to reuse the copyright material in this book please see our website at www.wiley.com/wiley-blackwell

The right of the author to be identified as the author of this work has been asserted in accordance with the UK Copyright, Designs and Patents Act 1988.

All rights reserved. No part of this publication may be reproduced, stored in a retrieval system, or transmitted, in any form or by any means, electronic, mechanical, photocopying, recording or otherwise, except as permitted by the UK Copyright, Designs and Patents Act 1988, without the prior permission of the publisher.

Designations used by companies to distinguish their products are often claimed as trademarks. All brand names and product names used in this book are trade names, service marks, trademarks or registered trademarks of their respective owners. The publisher is not associated with any product or vendor mentioned in this book. This publication is designed to provide accurate and authoritative information in regard to the subject matter covered. It is sold on the understanding that the publisher is not engaged in rendering professional services. If professional advice or other expert assistance is required, the services of a competent professional should be sought.

The contents of this work are intended to further general scientific research, understanding, and discussion only and are not intended and should not be relied upon as recommending or promoting a specific method, diagnosis, or treatment by physicians for any particular patient. The publisher and the author make no representations or warranties with respect to the accuracy or completeness of the contents of this work and specifically disclaim all warranties, including without limitation any implied warranties of fitness for a particular purpose. In view of ongoing research, equipment modifications, changes in governmental regulations, and the constant flow of information relating to the use of medicines, equipment, and devices, the reader is urged to review and evaluate the information provided in the package insert or instructions for each medicine, equipment, or device for, among other things, any changes in the instructions or indication of usage and for added warnings and precautions. Readers should consult with a specialist where appropriate. The fact that an organization or Website is referred to in this work as a citation and/or a potential source of further information does not mean that the author or the publisher endorses the information the organization or Website may provide or recommendations it may make. Further, readers should be aware that Internet Websites listed in this work may have changed or disappeared between when this work was written and when it is read. No warranty may be created or extended by any promotional statements for this work. Neither the publisher nor the author shall be liable for any damages arising herefrom.

Library of Congress Cataloging-in-Publication Data

Diabetes : chronic complications / edited by Kenneth M. Shaw, Michael H. Cummings. – 3rd ed.
p. ; cm.

Includes bibliographical references and index.

ISBN 978-0-470-65618-1 (hard cover : alk. paper)

I. Shaw, K. (Kenneth) II. Cummings, Michael H.

[DNLN: 1. Diabetes Complications. WK 835]
616.4'62–dc23

2011035461

A catalogue record for this book is available from the British Library.

Wiley also publishes its books in a variety of electronic formats. Some content that appears in print may not be available in electronic books.

Set in 9.5/13 pt Meridien by Toppan Best-set Premedia Limited

Printed in Singapore by Ho Printing Singapore Pte Ltd

1 2012

Diabetes

Chronic Complications

10/10/2023

10/10/2023

10/10/2023

Contributors

Amita Bansal MBBS, MD

Clinical Fellow, Department of Dermatology, St Mary's Hospital, Portsmouth, UK

Stratos Christianakis MD

Assistant Professor of Clinical Medicine, Division of Rheumatology, Department of Medicine, Keck School of Medicine, University of Southern California, Los Angeles, CA, USA

Hywel L Cooper BM BMedSci MRCP Int Dip Acu

Consultant Dermatologist, Department of Dermatology, St Mary's Hospital, Portsmouth, UK

Steven S Coughlin PhD

Senior Epidemiologist, Epidemiology Program, Office of Public Health, Department of Veterans Affairs, Washington, DC; Adjunct Professor, Department of Epidemiology, Rollins School of Public Health Emory University, Atlanta, GA, USA

Iain Cranston FRCP

Consultant Physician (Diabetes and Endocrinology), Academic Department of Diabetes and Endocrinology, Portsmouth NHS Trust, Queen Alexandra Hospital, Portsmouth, UK

Michael H Cummings MD, FRCP

Professor of Diabetes and Endocrinology, Academic Department of Diabetes and Endocrinology, Portsmouth NHS Trust, Queen Alexandra Hospital, Portsmouth, UK

Nigel Davies MA, PhD, FRCOphth

Consultant Ophthalmologist, Chelsea and Westminster Hospital, London, UK

Anna Mae Diehl MD

Chief, Division of Gastroenterology, Duke University Hospital, Durham, NC, USA

Miles Fisher MD, FRCP

Consultant Physician, Glasgow Royal Infirmary; Honorary Professor, University of Glasgow, Glasgow, UK

Edward L Giovannucci MD, PhD

Professor of Epidemiology, Department of Epidemiology, Harvard School of Public Health, Boston, MA, USA

Adam E Haworth MB BChir, MRCPI, FRCP

Consultant Dermatologist, Department of Dermatology, St Mary's Hospital, Portsmouth, UK

Richard IG Holt MA, MB BChir, PhD, FRCP, FHEA

Professor in Diabetes and Endocrinology, Human Development and Health Academic Unit, Faculty of Medicine, University of Southampton, Southampton, UK

George Jerums MD, FRACP

Endocrinologist and Professorial Fellow, Endocrine Centre, Austin Health and University of Melbourne, Melbourne, Victoria, Australia

Lisa Jones MD, MPH

Gastroenterology Fellow, Duke University Hospital, Durham, NC, USA

Richard J MacIsaac BSc(Hons), PhD, MBBS, FRACP

Director and Professorial Fellow, Department of Endocrinology and Diabetes, St Vincent's Hospital and University of Melbourne, Melbourne, Victoria, Australia

Andrew F Macleod MA, MD, FRCP

Consultant Endocrinologist, Royal Shrewsbury Hospital, Shrewsbury, UK

Kate Marsden RGN, BSc

Diabetes Specialist Nurse, Academic Department of Diabetes and Endocrinology, Queen Alexandra Hospital, Portsmouth, UK

Darryl Meeking MB, ChB, MRCP

Senior Lecturer, University of Portsmouth; Senior Lecturer, University of Southampton; Academic Department of Diabetes and Endocrinology, Portsmouth Hospitals NHS Trust, Portsmouth, UK

Minh Chau Nguyen MD

Post-doctoral Fellow, Division of Rheumatology, Department of Medicine, Keck School of Medicine, University of Southern California, Los Angeles, CA, USA

David P Osborn BA, MA, MSc, PhD, MRCPsych, FHEA

Reader and Consultant Psychiatrist, UCL Mental Health Sciences Unit, UCL, London, UK

Richard S Panush MD, MACP, MACR

Professor of Medicine, Division of Rheumatology, Department of Medicine, Keck School of Medicine, University of Southern California, Los Angeles, CA, USA

Henry P Parkman MD

Professor of Medicine, Gastrointestinal Section, Temple University School of Medicine, Philadelphia, PA, USA

Philip M Preshaw BDS, PhD, FDS RCS(Edin), FDS(Rest Dent) RCS(Edin)

Professor of Periodontology and Consultant in Restorative Dentistry, School of Dental Sciences and Institute of Cellular Medicine, Newcastle University, Newcastle upon Tyne, UK

Zeeshan Ramzan MD

Gastroenterology Fellow, Gastrointestinal Section, Temple University School of Medicine, Philadelphia, PA, USA

Kenneth M Shaw MD, FRCP

Honorary Consultant Physician, Queen Alexandra Hospital, Portsmouth Hospitals NHS Trust; Emeritus Professor of Medicine, University of Portsmouth, Portsmouth, UK

Kevin Shotliff MD, FRCP, DCH

Consultant Physician and Honorary Senior Lecturer (Imperial College), Chelsea and Westminster Hospital, London, UK

Sharon Tuck BSc(Hons), PG Cert

Podiatry Pathway Lead – At Risk Foot, Podiatry Service, Solent NHS, St James Hospital, Portsmouth, UK

Gerald F Watts DSc, DM, PhD, FRACP, FRCP

Winthrop Professor of Medicine, Head of Metabolic Research Centre and Lipid and Hypertension Services, Royal Perth Hospital, School of Medicine and Pharmacology, University of Western Australia, Perth, Western Australia, Australia

Preface to Third Edition

For the individual person diagnosed with diabetes today, we believe that the prospects of future good health are substantially better than they were a generation ago. Greater scientific understanding of underlying molecular and metabolic mechanisms, innovative technologies and new therapies, along with expanding evidence-based clinical management, have all contributed to a major risk reduction to the individual in terms of developing long-term complications of diabetes. However, for the population as a whole with escalating numbers of people developing diabetes within the current global pandemic of 'diabesity', the overall prevalence of diabetic complications has not diminished. Indeed, the consequences of diabetes now so predominate present-day health-care services and costs that changing concepts in the way prevention and clinical care of such need to be addressed. It is also evident that complication risk differs from one individual to another for a variety of reasons. How much differences are due to genetic susceptibility or to metabolic variation is unclear, but recognizing that some people with diabetes are more at risk than others does lead to the principle of risk stratification and personalized individual clinical management.

A large number of substantive clinical trials in recent years have consolidated a firm evidence base for the treatment of diabetes aimed at reducing long-term complications, not forgetting the parallel need to ensure the present day-to-day quality of life as well. Treatment guidelines derived from expert bodies and consensus opinion have defined important surrogate markers of risk, particularly hypertension, dyslipidaemia and hyperglycaemia (in that order), and the defining of 'quality' target-based standards has been associated with significant progress in risk factor management. Research studies indicate that good blood pressure control, optimal lipid status and improved glycaemia will all contribute to a substantial reduction in long-term microangiopathic diabetic complications, and the positive expectation is that this will be replicated in the real world of the diabetes population as a whole. With the current pattern of diabetes complications changing towards a greater emphasis on macroangiopathy, particularly coronary heart disease, the importance of early metabolic control and its potential, beneficial, long-term 'legacy' effect

have highlighted the significance of early detection of diabetes through screening and ensuring optimal control in the early years after diagnosis.

Providing clinical support for people with diabetes has become almost as complex as the nature of diabetes itself. Most diabetes care these days is well provided within a primary care community setting, but, for those identified with higher risk or when developing complications are detected, involvement of a multidisciplinary team and liaison with specialist services will be needed. Integrated models of diabetes care are evolving to meet overall clinical needs according to local circumstances, with the configuration of clinical care pathways enabling those at highest risk to be individually managed. The epidemiology of long-term diabetes complications is changing, with greater understanding of underlying causative mechanisms and improved metabolic control arising from better therapeutic regimens and more structured models of care. The development of diabetic complications should not be seen as inevitable, but sadly the consequences of diabetes are still prevalent and it is evident that some are more at risk than others. Significant strides have been made towards mitigating the more classic complications of retinopathy and nephropathy, whereas other diabetes-related issues, such as mental health and certain cancers, are becoming increasingly clinically significant. In our preface to the previous edition of this book, we conceded that there was still much more to be done to reduce the considerable burden of diabetes both to the individual and to society, but we also recognized that many advances had been made. Much progress has indeed been made in the understanding of how complications arise and how they can be prevented, while ensuring that in today's world such knowledge is shared between professionals and people with diabetes alike.

With this new edition of *Diabetes: Chronic Complications*, we have extensively revised earlier chapters on traditional complications, providing the latest science and current therapeutic guidance. In addition, as other long-term problems related to diabetes continue to emerge, we have introduced a number of new chapters, including mental health, disorders of the mouth, cancer and problems of the liver. Illustrative case histories and a selection of multiple choice questions have also been included. We are most grateful to all of the authors who have contributed their expertise and experience. Although, for the purpose of this book, these complications of diabetes are considered separately, the reality is that development of one complication will signal increased susceptibility to other problems. Most of the complications discussed have issues specific to the particular organ or tissue concerned, but equally all have shared generic components and common management considerations.

Even today the discussion of diabetic complications can still be emotive and subject to misunderstanding, but with the substantial knowledge and evidence base that are now available to everyone involved in diabetes care, much wisdom is in place to secure a life with diabetes but very positive moves towards a life without complications. In this book we have endeavoured to provide a practical analysis and reflection on current issues related to the prevention and management of long-term diabetic complications, knowledge that we trust will be found useful by all involved in the clinical practice of diabetes care, and importantly knowledge that can be shared to advantage with the many individuals now living with diabetes who wish to enjoy long-term good health free of complications.

Kenneth M. Shaw
Michael H. Cummings

Contents

Contributors, vii

Preface to Third Edition, ix

- 1 Diabetes and the Eye, 1
Kevin Shotliff and Nigel Davies
- 2 Diabetic Chronic Kidney Disease, 34
Richard J MacIsaac, George Jerums and Gerald F Watts
- 3 Diabetes and the Liver, 67
Lisa Jones and Anna Mae Diehl
- 4 Diabetes and the Gastrointestinal Tract, 83
Zeeshan Ramzan and Henry P Parkman
- 5 Diabetes and Foot Disease, 101
Kate Marsden, Sharon Tuck and Darryl Meeking
- 6 Diabetes and Autonomic Neuropathy, 119
Andrew F Macleod
- 7 Diabetes and Sexual Health, 141
Michael H Cummings
- 8 Diabetes and the Heart, 165
Miles Fisher and Kenneth M Shaw
- 9 Diabetes and the Brain, 190
Iain Cranston
- 10 Diabetes and Mental Health, 214
David P Osborn and Richard IG Holt
- 11 Musculoskeletal Complications of Diabetes Mellitus, 239
Stratos Christianakis, Minh Chau Nguyen and Richard S Panush
- 12 Diabetes and Oral Health, 252
Philip M Preshaw

13 Diabetes and the Skin, 273

Hywel L Cooper, Amita Bansal and Adam E Haworth

14 Diabetes and Cancer, 294

Steven S Coughlin and Edward L Giovannucci

Multiple Choice Questions, 306

Answers, 318

Index, 327

Colour plate section is found facing page 244

CHAPTER 1

Diabetes and the Eye

Kevin Shotliff and Nigel Davies

Chelsea and Westminster Hospital, London, UK



Key points

- Of people with diabetes in the UK 2 per cent are thought to be registered blind.
- Of patients with type 1 diabetes 87–98 per cent have retinopathy seen after 30 years of the disease.
- Eighty-five per cent of those with type 2 diabetes on insulin and 60 per cent on diet or oral agents have retinopathy after 15 years of the disease.
- Optical coherence tomography (OCT) is a technique allowing visualization of retinal layers and assessment of maculopathy.
- New treatments such as intravitreal therapy and vitrectomy are emerging as treatments that maintain or improve vision but laser remains the primary treatment of choice.



Therapeutic key points

- Poor glycaemic control is associated with worsening of diabetic retinopathy and improving glycaemic control improves outcome.
- Systolic hypertension is associated with retinopathy in type 1 and type 2 diabetes; reducing this improves retinopathy.
- Reducing lipid levels with fibrates and statins has been shown to improve retinopathy.
- Intraretinal injections of vascular endothelial growth factor (VEGF) receptor blockers may improve maculopathy.
- Laser therapy remains the primary treatment of choice for sight-threatening diabetic retinopathy, both proliferative disease and maculopathy.

Diabetes: Chronic Complications, Third Edition. Edited by Kenneth M. Shaw, Michael H. Cummings.

© 2012 John Wiley & Sons, Ltd. Published 2012 by John Wiley & Sons, Ltd.

1.1 Introduction

Since the invention of the direct ophthalmoscope by Helmholtz in 1851 and von Jaeger's first description of changes in the fundus of a person with diabetes 4 years later, there has been increasing interest in the retina because it contains the only part of the vasculature affected by diabetes that is easily visible. Interestingly, these first retinal changes described in 1855 were actually hypertensive, not diabetic.

Despite the target outlined in the St Vincent Declaration in 1989 to reduce blindness caused by diabetes by one-third within 5 years, and the advances made in laser therapy and vitreoretinal surgical techniques, diabetic retinopathy remains the most common cause of blindness in the working-age population of the western world. Furthermore, with predictions of a dramatic increase in the number of people diagnosed with diabetes, the detection and treatment of diabetic retinopathy continues to be a focal point for healthcare professionals. Indeed the recent National Service Framework (NSF) for Diabetes has prioritized diabetic retinopathy by setting specific targets associated with retinal screening and implementing the development of a National Screening Programme.

Visual loss from diabetic retinopathy has two main causes: maculopathy, described as disruption of the macular region of the retina, leading to impairment of central vision; and retinal ischaemia, resulting in proliferative diabetic retinopathy.

As well as the retina, other parts of the eye can also be affected in people with diabetes. Cataracts are more prevalent and are actually the most common eye abnormality seen in people with diabetes, occurring in up to 60 per cent of 30–54 year olds. The link between diabetes and primary open-angle glaucoma, however, continues to be disputed. Vitreous changes do occur in people with diabetes, such as asteroid hyalosis, seen in about 2 per cent of patients. These small spheres or star-shaped opacities in the vitreous appear to sparkle when illuminated and do not normally affect vision. Branch retinal vein occlusions and central retinal vein occlusions are associated with hypertension, hyperlipidaemia and obesity, and are often found in people with diabetes. Hypertensive retinopathy features several lesions in common with diabetic retinopathy, and care must be taken not to confuse the two conditions.

1.2 Epidemiology of diabetic retinopathy

Currently 2 per cent of the UK diabetic population is thought to be registered blind,¹ which means that a person with diabetes has a 10- to 20-fold

increased risk of blindness. The prevalence of diabetic retinopathy depends on multiple factors and, as for many microvascular complications, is more common in the ethnic minorities compared with white people.

A prevalence of 25–30 per cent for a general diabetic population is often quoted. Every year about 1 in 90 North Americans with diabetes develops proliferative retinopathy and 1 in 80 develops macular oedema.

In patients with type 1 diabetes:^{2,3}

- <2 per cent have any lesions of diabetic retinopathy at diagnosis
- 8 per cent have it by 5 years (2 per cent proliferative)
- 87–98 per cent have abnormalities 30 years later (30 per cent of these having had proliferative retinopathy).

In patients with type 2 diabetes:^{4,5}

- 20–37 per cent can be expected to have retinopathy at diagnosis
- 15 years later, 85 per cent of those on insulin and 60 per cent of those on diet or oral agents will have abnormalities.

The 4-year incidence of proliferative retinopathy in a large North American epidemiological study was 10.5 per cent in patients with type 1 diabetes, 7.4 per cent in patients with older-onset/type 2 diabetes taking insulin and 2.3 per cent in patients with type 2 diabetes not on insulin.^{2,3,5}

Currently in the UK, maculopathy is a more common and therefore more significant sight-threatening complication of diabetes. This is due to the much greater number of people with type 2 diabetes compared with type 1, and the fact that maculopathy tends to occur in older people. About 75 per cent of those with maculopathy have type 2 diabetes and there is a 4-year incidence of 10.4 per cent in this group.⁵ Although patients with type 2 diabetes are 10 times more likely to have maculopathy than those with type 1, 14 per cent of patients with type 1 diabetes who become blind do so because of maculopathy.¹

The risk factors for development/worsening of diabetic retinopathy are:

- duration of diabetes
- type of diabetes (proliferative disease in type 1 and maculopathy in type 2)
- poor diabetic/glycaemic control
- hypertension
- diabetic nephropathy
- recent cataract surgery
- pregnancy
- alcohol (variable results which may be related to the type of alcohol involved, e.g. effects are worse in Scotland than in Italy)
- smoking (variable results, but appears worse in young people with exudates and older women with proliferative disease)
- ethnic origin.

1.3 Retinal anatomy

To understand how diabetic retinopathy is classified and treated, a basic grasp of retinal anatomy is essential. The retina is the innermost of three successive layers of the globe of the eye, the others being:

- the sclera – the rigid outer covering of the eye, which includes the cornea
- the choroid – the highly vascularized middle layer of the eye, which has the largest blood flow in the entire body.

The retina comprises two parts: the neurosensory retina, the photoreceptive part composed of nine layers and the retinal pigment epithelium (Figure 1.1).

The normal retina is completely transparent to visible wavelengths of light, its bright red/orange reflex the result of the underlying vasculature of the choroid. The retina has a number of distinct features. The optic nerve (often described as the optic disc) is a circular structure varying in

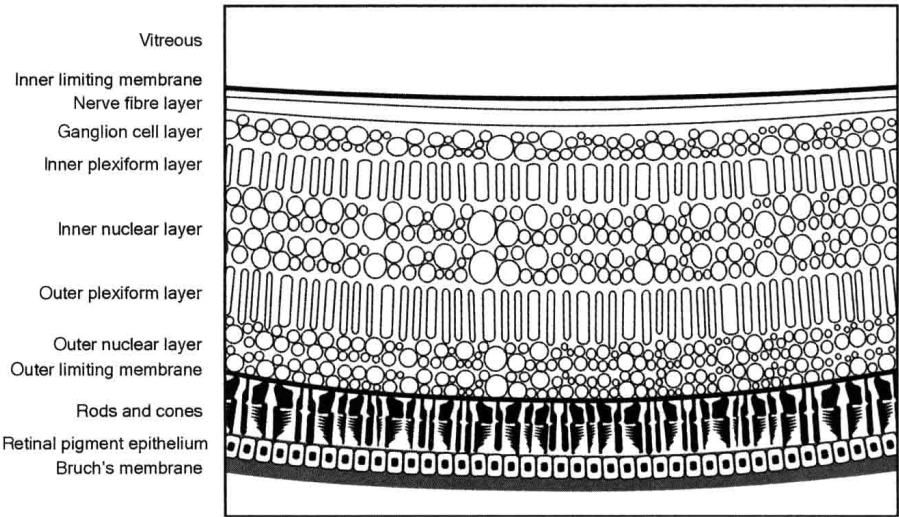

Figure 1.1 Cross-section of the retina illustrating the 10 layers of the retina: inner limiting membrane (glial cell fibres forming the barrier between the retina and the vitreous body), optic nerve fibres (axons of the third neuron), ganglion cells (cell nuclei of multipolar ganglion cells of the third neuron), inner plexiform layer (synapses between axons of the second neuron and dendrites of the third neuron), inner nuclear layer (cell nuclei of the amacrine cells, bipolar cells and horizontal cells), outer plexiform layer (synapses between axons of the first neuron and dendrites of the second neuron), outer nuclear layer (cell nuclei of rods and cones, the first neuron), outer limiting membrane (porous plate of processes of glial cells, which rods and cones project through), rods and cones (true photoreceptors), retinal pigment epithelium (single layer of pigmented epithelial cells) and Bruch's membrane.

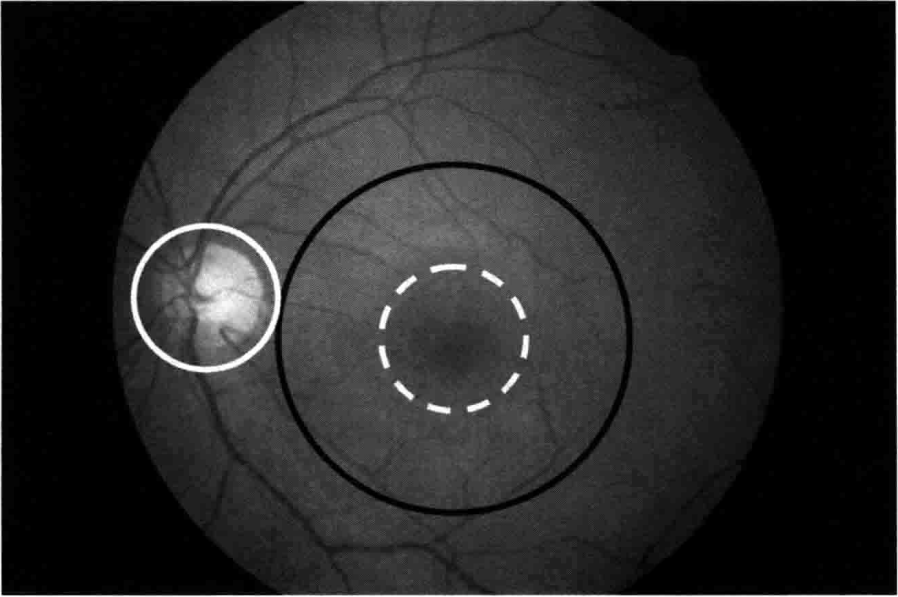

Figure 1.2 Fundus photograph illustrating the normal retina with optic nerve head (optic disc) circled in white, macula circled in black and fovea circled with a broken white line.

colour from pale pink in the young to yellow/orange in older people. It is located approximately 15° nasally from the visual axis and slightly superior (Figure 1.2). The optic nerve is essentially a 'cable' connecting the eye to the brain, which carries information from the retina to the visual cortex via the optic chiasma. The optic nerve may exhibit a central depression known as the optic or physiological cup. Both the central retinal vein and artery leave and enter the eye through the optic nerve. The 'blind spot' on visual field testing occurs because the optic disc contains no photoreceptor rod and cone cells.

The macula is the round area at the posterior pole within the temporal vessel arcades 3–4 mm temporal to and slightly lower than the optic disc (Figure 1.2). It is approximately 5 mm in diameter. At the centre of the macula and roughly the same size as the optic disc is the fovea, a depression in the retinal surface. The fovea is the point at which vision is sharpest; the foveola, the thinnest part of the retina and forming the base of the fovea, contains only cone cells, giving this area anatomical specialization for high-resolution vision in relatively bright levels of light. The fovea is 0.3 mm in diameter. At the very centre of the foveola lies the umbo, a tiny depression corresponding to the foveolar reflex.

The fovea features an avascular zone of variable diameter extending beyond the foveola, which is usually about 0.5 mm in diameter (Figure 1.3).

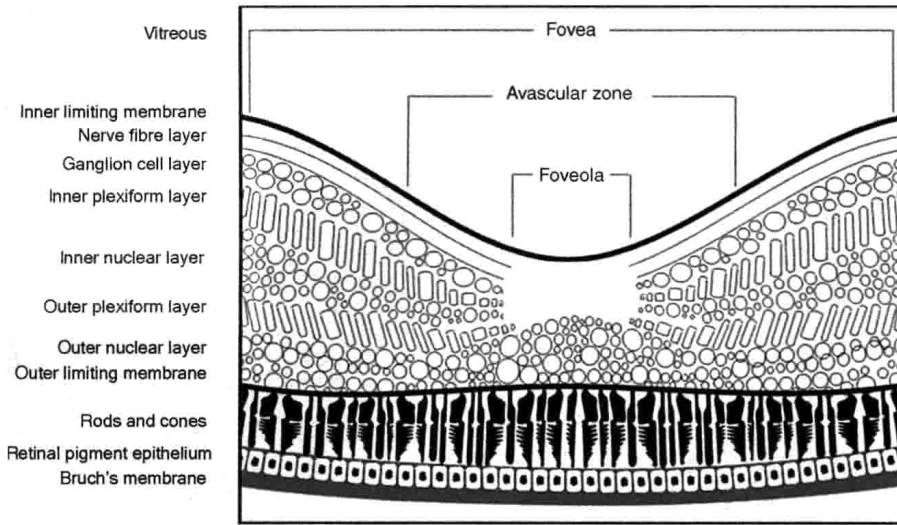

Figure 1.3 Cross-section of the retina at the fovea illustrating the fovea, foveola and foveal avascular zone.

The five innermost layers of the retina, from the inner limiting membrane to the inner nuclear layer, receive their blood supply from the central artery of the retina.

This enters the retina at the optic disc and forms four branches. There are three retinal capillary plexus which supply the inner and middle retina: the radial peripapillary plexus around the optic disc, which is at the level of the nerve fibre layer, a superficial capillary plexus at the junction of the ganglion cells and inner plexiform layers, and a deep capillary plexus, at the junction of the inner nuclear layer with the outer plexiform layer. The five outer layers of the retina, from the outer plexiform layer to the pigment epithelium, receive their blood supply from the capillaries of the choroid by means of diffusion.

The retinal veins exit the retina at the optic disc and with the arteries form the four vessel arcades of the retina – superior and inferior temporal arcades and superior and inferior nasal arcades (Figure 1.4). Retinal arteries appear bright red, with a sharp reflex strip that becomes lighter with age, and retinal veins are a darker red with little or no reflex strip.

The retinal pigment epithelium (RPE) is the base layer of the retina. The level of adhesion between the RPE and the sensory retina is weaker than that between the RPE and Bruch's membrane, resulting in a potential space. A retinal detachment is the separation of the sensory retina from the RPE as a result of subretinal fluid infiltrating this potential space.