

VOLUME ONE

PATHOLOGY

Edited by

W. A. D. ANDERSON

JOHN M. KISSANE

SEVENTH EDITION

01807
~~719~~ ~~W.A.D.A.~~
R36
A552 No.7

VOLUME ONE

v.1

PATHOLOGY

Edited by

W. A. D. ANDERSON

M.A., M.D., F.A.C.P., F.C.A.P., F.R.C.P.A. (Hon.)

Emeritus Professor of Pathology and formerly Chairman
of the Department of Pathology, University
of Miami School of Medicine,
Miami, Florida

JOHN M. KISSANE, M.D.

Professor of Pathology and of Pathology in Pediatrics,
Washington University School of Medicine;
Associate Pathologist, Barnes and Affiliated Hospitals,
St. Louis Children's Hospital,
St. Louis, Missouri

SEVENTH EDITION

with 1728 figures and 6 color plates



THE C. V. MOSBY COMPANY

Saint Louis 1977

SEVENTH EDITION (two volumes)

Copyright © 1977 by The C. V. Mosby Company

All rights reserved. No part of this book may be reproduced in any manner without written permission of the publisher.

Previous editions copyrighted 1948, 1953, 1957, 1961, 1966, 1971

Printed in the United States of America

Distributed in Great Britain by Henry Kimpton, London

The C. V. Mosby Company
11830 Westline Industrial Drive, St. Louis, Missouri 63141

Library of Congress Cataloging in Publication Data

Anderson, William Arnold Douglas, 1910- ed.
Pathology.

Includes bibliographies and index.

1. Pathology. I. Kissane, John M. II. Title.

[DNLM: 1. Pathology. QZ4 P2985]

RB111.A49 1977 616.07 77-1052

ISBN 0-8016-0186-X

CE/CB/B 9 8 7 6 5 4 3 2 1

CONTRIBUTORS

LESTER ADELSON, M.D.

Professor of Forensic Pathology, Department of Pathology, Case Western Reserve University School of Medicine, Cleveland; Chief Pathologist and Chief Deputy Coroner, Cuyahoga County Coroner's Office, Cleveland, Ohio

ARTHUR C. ALLEN, M.D.

Director of Laboratories, The Jewish Hospital and Medical Center of Brooklyn; Clinical Professor of Pathology, State University of New York Downstate Medical Center, Brooklyn, New York; Consultant, Hunterdon Medical Center, Flemington, New Jersey; Consultant, Fort Hamilton Veterans Administration Hospital, Brooklyn, New York

ROBERT E. ANDERSON, M.D.

Professor and Chairman, Department of Pathology, The University of New Mexico, Albuquerque; Consultant, Albuquerque Veterans Administration Hospital, Albuquerque; Consultant, Meson Physics Facility Policy Board, Los Alamos Scientific Laboratories, University of California, Los Alamos, New Mexico; Visiting Research Scientist, Radiation Effects Research Foundation, Hiroshima, Japan

W. A. D. ANDERSON, M.A., M.D., F.A.C.P., F.C.A.P., F.R.C.P.A.(Hon.)

Emeritus Professor of Pathology and formerly Chairman of the Department of Pathology, University of Miami School of Medicine, Miami, Florida

ROGER DENIO BAKER, M.D.

Professorial Lecturer, George Washington University School of Medicine and Health Sciences, Washington, D.C.

SAROJA BHARATI

Associate Director, Congenital Heart Disease Research and Training Center, Hektoen Institute for Medical Research; Research Associate Professor of Medicine, Abraham Lincoln School of Medicine, University of Illinois; Associate Professor of Pathology, Rush Medical School, Chicago, Illinois

CHAPMAN H. BINFORD, A.D., M.D.

Chief, Special Mycobacterial Diseases Branch, Geographic Pathology Division, Armed Forces Institute of Pathology, Washington, D.C.

JACOB I. CHASON, M.D.

Professor of Pathology (Neuropathology) and Chairman of the Department of Pathology, Wayne State University School of Medicine, Detroit, Michigan

MASAHITO CHIGA, M.D.

Professor of Pathology, Department of Pathology and Oncology, University of Kansas Medical Center, Kansas City, Kansas

A. R. W. CLIMIE, M.D.

Associate Professor of Pathology, Wayne State University School of Medicine; Chief of Pathology, Harper-Grace Hospitals, Detroit, Michigan

SIR THEO CRAWFORD, B.Sc., M.D., F.R.C.P., F.R.C.Path.

Professor of Pathology, St. George's Hospital Medical School, University of London, London, England

GEORGE Th. DIAMANDOPOULOS, M.D.

Associate Professor of Pathology, Harvard Medical School, Boston, Massachusetts

HUGH A. EDMONDSON, M.D.

Professor of Pathology, University of Southern California School of Medicine, Los Angeles, California

GERALD FINE, M.D.

Staff Pathologist and Chief, Division of Anatomic Pathology, Department of Pathology, Henry Ford Hospital, Detroit, Michigan

L. M. FRANKS, M.D., F.C.A.P., F.R.C.Path.

Imperial Cancer Research Fund Laboratories, London, England

ROBERT J. GORLIN, D.D.S., M.S.

Professor and Chairman of the Division of Oral Pathology, University of Minnesota School of Dentistry, Minneapolis, Minnesota

JOE W. GRISHAM, M.D.

Professor and Chairman, Department of Pathology, University of North Carolina School of Medicine, Chapel Hill, North Carolina

PAUL GROSS, M.D.

Distinguished Research Professor, Department of Pathology, Medical University of South Carolina, Charleston, South Carolina

EMMERICH VON HAAM, M.D.

Professor Emeritus of Pathology, The Ohio State University College of Medicine, Columbus, Ohio

BÉLA HALPERT, M.D.

Emeritus Professor of Pathology, Baylor College of Medicine, Houston, Texas

GORDON R. HENNIGAR, M.D.

Professor of Pathology and Chairman of the Department of Pathology, Medical University of South Carolina, Charleston, South Carolina

CHARLES S. HIRSCH, M.D.

Associate Professor of Forensic Pathology, Department of Pathology, Case Western Reserve University School of Medicine, Cleveland; Associate Pathologist and Deputy Coroner, Cuyahoga County Coroner's Office, Cleveland, Ohio

HOWARD C. HOPPS, M.D., Ph.D.

Curators' Professor, Department of Pathology, University of Missouri Medical Center, Columbia, Missouri

†ROBERT C. HORN, Jr., M.D.

Late Chairman, Department of Pathology, Henry Ford Hospital, Detroit, Michigan

DAVID B. JONES, M.D.

Professor of Pathology, State University of New York Upstate Medical Center, Syracuse, New York

JOHN M. KISSANE, M.D.

Professor of Pathology and of Pathology in Pediatrics, Washington University School of Medicine; Pathologist, Barnes and Affiliated Hospitals, St. Louis Children's Hospital, St. Louis, Missouri

†Deceased.

FREDERICK T. KRAUS, M.D.

Director of Laboratory Medicine, St. John's Mercy Medical Center; Associate Professor of Pathology, Washington University School of Medicine, St. Louis, Missouri

JOSEPH F. KUZMA, B.S., M.D., M.S.

Clinical Professor of Pathology, Medical College of Wisconsin, Milwaukee, Wisconsin

PAUL E. LACY, M.D.

Mallinckrodt Professor and Chairman of the Department of Pathology, Washington University School of Medicine, St. Louis, Missouri

MAURICE LEV, M.D.

Director, Congenital Heart Disease Research and Training Center, Hektoen Institute for Medical Research; Professor of Pathology, Northwestern University Medical School; Professor of Pathology, Rush Medical School; Professorial Lecturer, Pritzker School of Medicine of the University of Chicago; Lecturer in the Department of Pathology, Abraham Lincoln School of Medicine, University of Illinois; Lecturer in the Department of Pathology, the Chicago Medical School, University of Health Sciences; Lecturer in the Department of Pathology, Loyola University, Stritch School of Medicine; Distinguished Professor in the Department of Pediatrics, Rush Medical College; and Career Investigator and Educator, Chicago Heart Association, Chicago, Illinois

VINCENT T. MARCHESI, M.D., Ph.D.

Anthony N. Brady Professor of Pathology and Chairman, Department of Pathology, Yale University School of Medicine, New Haven, Connecticut

RAÚL A. MARCIAL-ROJAS, M.D.

Professor of Pathology and Legal Medicine, University of Puerto Rico School of Medicine; Director, Institute of Legal Medicine, San Juan, Puerto Rico

WILLIAM A. MEISSNER, M.D.

Professor of Pathology at the New England Deaconess Hospital, Harvard Medical School, Boston, Massachusetts

JOHN B. MIALE, M.D.

Professor of Pathology, University of Miami School of Medicine, Miami, Florida

MAX MILLARD, M.A., M.B. (Dublin), F.R.C.P. (Ireland), F.R.C.Path. (England), D.C.P. (London)

Director of Pathology Laboratories, South Miami Hospital, Miami, Florida

FATHOLLAH K. MOSTOFI, A.B., B.Sc., M.D.

Associate Chairman, Center for Advanced Pathology; Chairman, Department of Genitourinary Pathology; Registrar, Urologic Registries; Head, World Health Organization International Reference Center on Tumors of Male Genitourinary Tract; Veterans Administration Special Reference Laboratory for Pathology at the Armed Forces Institute of Pathology; Clinical Professor of Pathology, Georgetown University Medical Center, Washington, D.C.; Professor of Pathology, University of Maryland School of Medicine; Associate Professor of Pathology, Johns Hopkins University Medical School, Baltimore, Maryland

WAYKIN NOPANITAYA, Ph.D.

Assistant Professor, Department of Pathology, University of North Carolina School of Medicine, Chapel Hill, North Carolina

JAMES E. OERTEL, M.D.

Chief of Endocrine Pathology, Armed Forces Institute of Pathology, Washington, D.C.

ROBERT L. PETERS, M.D.

Professor of Pathology, University of Southern California School of Medicine, Los Angeles; Director of Pathology and Laboratories, University of Southern California Liver Unit at Rancho Los Amigos Hospital, Downey, California

HENRY PINKERTON, B.S., M.D.

Emeritus Professor of Pathology, St. Louis University School of Medicine, St. Louis, Missouri

R. C. B. PUGH, M.D., F.R.C.Path.

Department of Pathology, St. Paul's Hospital, London, England

JUAN ROSAI, M.D.

Professor of Pathology and Director of Anatomic Pathology, University of Minnesota Medical School and University Hospitals, Minneapolis, Minnesota

ARKADI M. RYWLIN, M.D.

Professor of Pathology, University of Miami School of Medicine; Director, Department of Pathology and Laboratory Medicine, Mount Sinai Medical Center, Miami Beach, Florida

DANTE G. SCARPELLI, M.D., Ph.D.

Professor and Chairman, Department of Pathology, Northwestern University Medical School, Chicago, Illinois

THOMAS M. SCOTTI, A.B., M.D.

Formerly Professor of Pathology, University of Miami School of Medicine, Miami, Florida

STEWART SELL, M.D.

Professor of Pathology, School of Medicine, University of California at San Diego, La Jolla, California

***RICHARD SHUMAN, B.S., M.D.**

Late Professor of Pathology, Medical College of Pennsylvania; Consultant in Pathology, Veterans Administration Hospital, Philadelphia, Pennsylvania; formerly Chief of Soft Tissue Section, Pathology Division, Armed Forces Institute of Pathology; formerly Head of International Center for Soft Tissue Tumors, World Health Organization, Washington, D.C.

RUTH SILBERBERG, M.D.

Professor of Pathology, Departments of Anatomy and Orthopedic Surgery, Hadassah Hebrew University, School of Medicine, Kiryat Hadassah, Jerusalem, Israel

STANLEY B. SMITH, M.D.

Pathologist, Variety Children's Hospital, Miami, Florida

SHELDON C. SOMMERS, M.D.

Director of Laboratories, Lenox Hill Hospital; Clinical Professor of Pathology, Columbia University College of Physicians and Surgeons, New York, New York; Clinical Professor of Pathology, University of Southern California School of Medicine, Los Angeles, California

STEVEN L. TEITELBAUM, M.D.

Associate Professor of Pathology, Washington University School of Medicine; Associate Professor of Oral Biology, Washington University School of Dental Medicine; Associate Pathologist, The Jewish Hospital of St. Louis; Pathologist, Shriners Hospital for Crippled Children, St. Louis, Missouri

ROBERT A. VICKERS, D.D.S., M.S.D.

Professor of Oral Pathology, University of Minnesota School of Dentistry, Minneapolis, Minnesota

NANCY E. WARNER, M.D.

Chairman, Department of Pathology, University of Southern California School of Medicine, Los Angeles, California

D. I. WILHELM, M.D., Ph.D.

Professor and Head of School of Pathology, University of New South Wales; Director of Pathology, The Prince Henry Hospital and The Prince of Wales Hospital, Sydney, Australia

LORENZ E. ZIMMERMAN, M.D.

Chief, Ophthalmic Pathology Branch, Armed Forces Institute of Pathology, and Clinical Professor of Ophthalmic Pathology, The George Washington University School of Medicine, Washington, D.C.

†Deceased.

PREFACE to seventh edition

The preface to the sixth edition of *Pathology* mentioned a merging between pathology and other so-called basic sciences that compelled a certain arbitrariness relating to inclusion or exclusion of many subjects, in which recent advances had been made. In the preparation of this seventh edition, we have taken cognizance of some of those points of merging to which highly specific, not merely arbitrary, consideration must be given, that is, consideration regarding inclusion in the undergraduate medical curriculum. In planning for and executing this seventh edition, we recognized the fact that many schools now introduce pathology in the first year of the undergraduate medical curriculum. This fact compels teachers of pathology to place their contributions even more specifically in contextual relationship with the so-called "basic sciences" while maintaining relevant contemporariness in their applications to clinical medicine.

To these ends, several chapters have been rewritten by new contributors. We welcome them to this, our joint effort, at the same time that we thank those colleagues whom they have succeeded.

We hope that this revision will continue to entitle this work to the acceptance that preceding editions have enjoyed as a source for consideration by students during their pre-clinical years, no less than during their clinical years. A conscious effort has been made to continue the emphasis upon clinicopathologic correlations to the end that the work would continue to merit the confidence enjoyed by previous editions as a reliable, up-to-date source of information related to pathologic anatomy, important in the practice of the many defined areas of clinical medicine, including that of pathology itself.

W. A. D. Anderson

John M. Kissane

PREFACE to first edition

Pathology should form the basis of every physician's thinking about his patients. The study of the nature of disease, which constitutes pathology in the broad sense, has many facets. Any science or technique which contributes to our knowledge of the nature and constitution of disease belongs in the broad realm of pathology. Different aspects of a disease may be stressed by the geneticist, the cytologist, the biochemist, the clinical diagnostician, etc., and it is the difficult function of the pathologist to attempt to bring about a synthesis, and to present disease in as whole or as true an aspect as can be done with present knowledge. Pathologists often have been accused, and sometimes justly, of stressing the morphologic changes in disease to the neglect of functional effects. Nevertheless, pathologic anatomy and histology remain as an essential foundation of knowledge about disease, without which basis the concepts of many diseases are easily distorted.

In this volume is brought together the specialized knowledge of a number of pathologists in particular aspects or fields of pathology. A time-tested order of presentation is maintained, both because it has been found logical and effective in teaching medical students and because it facilitates study and reference by graduates. Although presented in an order and form to serve as a textbook, it is intended also to have sufficient comprehensiveness and completeness to be useful to the practicing or graduate physician. It is hoped that this book will be both a foundation and a useful tool for those who deal with the problems of disease.

For obvious reasons, the nature and effects of radiation have been given unusual relative prominence. The changing order of things,

with increase of rapid, world-wide travel and communication, necessitates increased attention to certain viral, protozoal, parasitic, and other conditions often dismissed as "tropical," to bring them nearer their true relative importance. Also, given more than usual attention are diseases of the skin, of the organs of special senses, of the nervous system, and of the skeletal system. These are fields which often have not been given sufficient consideration in accordance with their true relative importance among diseases.

The Editor is highly appreciative of the spirit of the various contributors to this book. They are busy people, who, at the sacrifice of other duties and of leisure, freely cooperated in its production, uncomplainingly tolerated delays and difficulties, and were understanding in their willingness to work together for the good of the book as a whole. Particular thanks are due the directors of the Army Institute of Pathology and the American Registry of Pathology, for making available many illustrations. Dr. G. L. Duff, Strathcona Professor of Pathology, McGill University, Dr. H. A. Edmondson, Department of Pathology of the University of Southern California School of Medicine, Dr. J. S. Hirschboeck, Dean, and Dr. Harry Beckman, Professor of Pharmacology, Marquette University School of Medicine, all generously gave advice and assistance with certain parts.

To the members of the Department of Pathology and Bacteriology at Marquette University, the Editor wishes to express gratitude, both for tolerance and for assistance. Especially valuable has been the help of Dr. R. S. Haukohl, Dr. J. F. Kuzma, Dr. S. B. Pessin, and Dr. H. Everett. A large burden was assumed by the Editor's secretaries, Miss Char-

lotte Skacel and Miss Ann Cassady. Miss Patricia Blakeslee also assisted at various stages and with the index. To all of these the Editor's thanks, and also to the many others who at some time assisted by helpful and kindly acts, or by words of encouragement or interest.

W. A. D. Anderson

COLOR PLATES

- 1 Syphilis, 438
- 2 Congenital aganglionic megacolon; multifocal epidermoid carcinoma of esophagus; familial multiple polyposis of colon; multiple chronic gastric (peptic) ulcers; carcinomatous ulcer of stomach; carcinoma of stomach, linitis plastica type; multiple carcinoid tumors of ileum, 1278
- 3 Needle biopsy in epidemic hepatitis; centrilobular bile stasis in patient taking oral contraceptive; acute pericholangitis and cholestasis in needle biopsy; hyaline necrosis in alcoholic, 1340
- 4 Submassive hepatic necrosis from viral hepatitis; large, deep yellow fatty liver, etiology unknown; granular to nodular liver of advanced Laennec's cirrhosis; small liver with bulging nodules in patient with postnecrotic cirrhosis; suppurative cholangitis with multiple abscesses secondary to carcinomatous obstruction of common duct, 1340
- 5 Hepatic cirrhosis; arteriovenous fistulas in diabetic cirrhosis; Kayser-Fleischer ring in Wilson's disease; jaundice and biliary cirrhosis after ligation of common bile duct, 1376
- 6 Ochronosis of knee joint and of intervertebral discs; purulent arthritis developing in course of staphylococcal osteomyelitis, with purulent exudate in both joint capsule and bone marrow; osteoarthritis of femoral head, with ulceration of articular cartilage and marginal lipping, 2018

CONTENTS

VOLUME ONE

- 1 Cellular basis of disease, 1

 JOE W. GRISHAM
 WAYKIN NOPANITAYA
- 2 Inflammation and healing, 25
 D. L. WILHELM
- 3 Cell injury and errors of metabolism, 90

 DANTE G. SCARPELLI
 MASAHIRO CHIGA
- 4 Disturbances of body water and circulation of blood, 148

 VINCENT T. MARCHESI
- 5 Normal and abnormal hemostasis, 193

 JOHN B. MIALE
- 6 Physical agents in causation of injury and disease, 199
 LESTER ADELSON
 CHARLES S. HIRSCH
- 7 Drug and chemical injury—environmental pathology, 237
 GORDON R. HENNIGAR
 PAUL GROSS
- 8 Radiation injury, 326
 ROBERT E. ANDERSON
- 9 Bacterial diseases, 369
 JOHN M. KISSANE
- 10 Leprosy, 415
 CHAPMAN H. BINFORD
- 11 Venereal diseases and spirochetal infections, 428
 EMMERICH VON HAAM
- 12 Rickettsial, chlamydial, and viral diseases, 452
 HENRY PINKERTON
- 13 Fungal, actinomycetic, and algal infections, 497
 ROGER DENIO BAKER
- 14 Protozoal and helminthic diseases, 522
 RAÚL A. MARCIAL-ROJAS
- 15 Immunopathology (hypersensitivity diseases), 566
 STEWART SELL
- 16 Vitamins and deficiency diseases, 623
 HENRY PINKERTON
- 17 Neoplasia, 640
 WILLIAM A. MEISSNER
 GEORGE Th. DIAMANDOPOULOS
- 18 Geographic pathology, 692

 HOWARD C. HOPPS
- 19 Heart, 737
 THOMAS M. SCOTT
- 20 Congenital heart disease, 856
 MAURICE LEV
 SAROJA BHARATI

- 21** Blood and lymphatic vessels, 879
SIR THEO CRAWFORD

- 22** Kidneys, 928
DAVID B. JONES

- 23** Lower urinary tract, 977
R. C. B. PUGH

- 24** The prostate, 999
L. M. FRANKS

VOLUME TWO

- 25** Testes, scrotum, and penis, 1013
FATHOLLAH K. MOSTOFI

- 26** Lung, pleura, and mediastinum, 1038
MAX MILLARD

- 27** Ophthalmic pathology, 1160
LORENZ E. ZIMMERMAN

- 28** Upper respiratory tract and ear, 1211
JOHN M. KISSANE

- 29** Face, lips, teeth, mouth, jaws, salivary glands, and neck, 1231
ROBERT A. VICKERS
ROBERT J. GORLIN

- 30** Alimentary tract, 1277
ROBERT C. HORN, Jr.
GERALD FINE

- 31** Liver, 1321
HUGH A. EDMONDSON
ROBERT L. PETERS

- 32** Gallbladder and biliary ducts, 1439
BÉLA HALPERT

- 33** Pancreas and diabetes mellitus, 1457
PAUL E. LACY
JOHN M. KISSANE

- 34** Hemopoietic system: reticuloendothelium, spleen, lymph nodes, bone marrow, and blood, 1483
JOHN B. MIALE
ARKADI M. RYWLIN

- 35** Thymus, 1575
STANLEY B. SMITH

- 36** Pituitary gland, 1601
NANCY E. WARNER

- 37** Thyroid gland, 1629
SHELDON C. SOMMERS

- 38** Parathyroid glands, 1648
JAMES E. OERTEL

- 39** Adrenal glands, 1658
SHELDON C. SOMMERS

- 40** Female genitalia, 1680
FREDERICK T. KRAUS

- 41** Breast, 1776
JOSEPH F. KUZMA

- 42** Skin, 1802
ARTHUR C. ALLEN

- 43** Mesenchymal tumors of soft tissues, 1874 *also in vol. 1*
RICHARD SHUMAN
W. A. D. ANDERSON

- 44** Metabolic and other nontumorous disorders of the bone, 1905
STEVEN L. TEITELBAUM

- 45** Tumors and tumorlike conditions of bone, 1978
JUAN ROSAI

- 46** Diseases of joints, 2015
RUTH SILBERBERG

- 47** Diseases of skeletal muscle, 2055
A. R. W. CLIMIE
JACOB L. CHASON

- 48** Nervous system, 2074
JACOB L. CHASON

1/Cellular basis of disease

JOE W. GRISHAM
WAYKIN NOPANITAYA

During the past several centuries prevailing medical opinion variously emphasized different levels of organization of the human body as the primary site at which disease was produced.²⁷ Generally this emphasis reflected the store of anatomic and physiologic knowledge then current and the methods available to study the diseased organism. Early physicians saw disease only at the level of the body as a whole. Morgagni and other incipient pathologists attempted to locate the origin or seat of disease in the different organs of the body. Subsequently, Bichat and his followers emphasized the importance of the fabrics, or tissues, in development and expression of disease. Virchow called attention to the importance of individual cells as the primary locus at which abnormal function and structure arise. In our own time, Peters has established the role of disturbances in specific biochemical processes,³² and many contemporary investigators have found that the various subcellular organelles, and the biochemical reactions that go on within and around them, are primary loci for initiating disease.

The various functional and structural properties of cells and tissues provide the critical points for induction of disease. Disease is not caused by the acquisition of a new and different set of properties by the affected cell, but rather by quantitative alterations in existing functions and structures. The goal of this chapter, necessarily brief and incomplete, is to direct the reader's thoughts to the multiple overlapping levels of cell structure and function that are the ultimate loci of the many pathologic lesions discussed in the subsequent chapters. Although this presentation emphasizes the cell and its parts, disease as it afflicts a person is much more than simply an abnormality of organelle structure and function within some particular cell. The mechanism by which a fundamental subcellular lesion causes a cascade

of abnormal reactions in different cells and tissues, ultimately expressed at the organismic level as disease, is the essence of modern pathology. Only at the organismic level is a disease explicit with all of its cellular and subcellular components completely integrated.

GENERAL ASPECTS OF CELL STRUCTURE

Although cells are described as having fixed, unchanging structure, this is a static distortion of the living state, wherein cellular structures are dynamic and constantly changing. The fixed, sectioned cell represents a mere shadow of reality—a thin slice of an embalmed cell, killed in action. Because cells are killed at moments when they are occupied with different functions, static structural views vary. Only by the sampling and fixing of cells according to a precise schedule and by the correlation of structure and function in the same sample, can an appreciation of the true dynamics of cell structure and function be gained.

The cell may be viewed simplistically as a membrane-enclosed compartment, subdivided into several smaller compartments and surfaces by further internal ramifications of membrane; these compartments provide distinctive domains that allow a wide variety of mutually incompatible biochemical processes to occur simultaneously. The major subcellular compartments are nucleus, mitochondria, endoplasmic reticulum, Golgi apparatus, lysosomes, and cytosol (Fig. 1-1).

Cell membranes

All cellular membranes are complex mixtures of lipids, proteins, and carbohydrates and have a generally similar morphologic appearance in fixed, sectioned specimens.³⁹ The morphologic pattern usually seen, termed the *unit membrane*, consists of two electron-dense lines, each 2 to 3 nanometers (nm) thick, separated

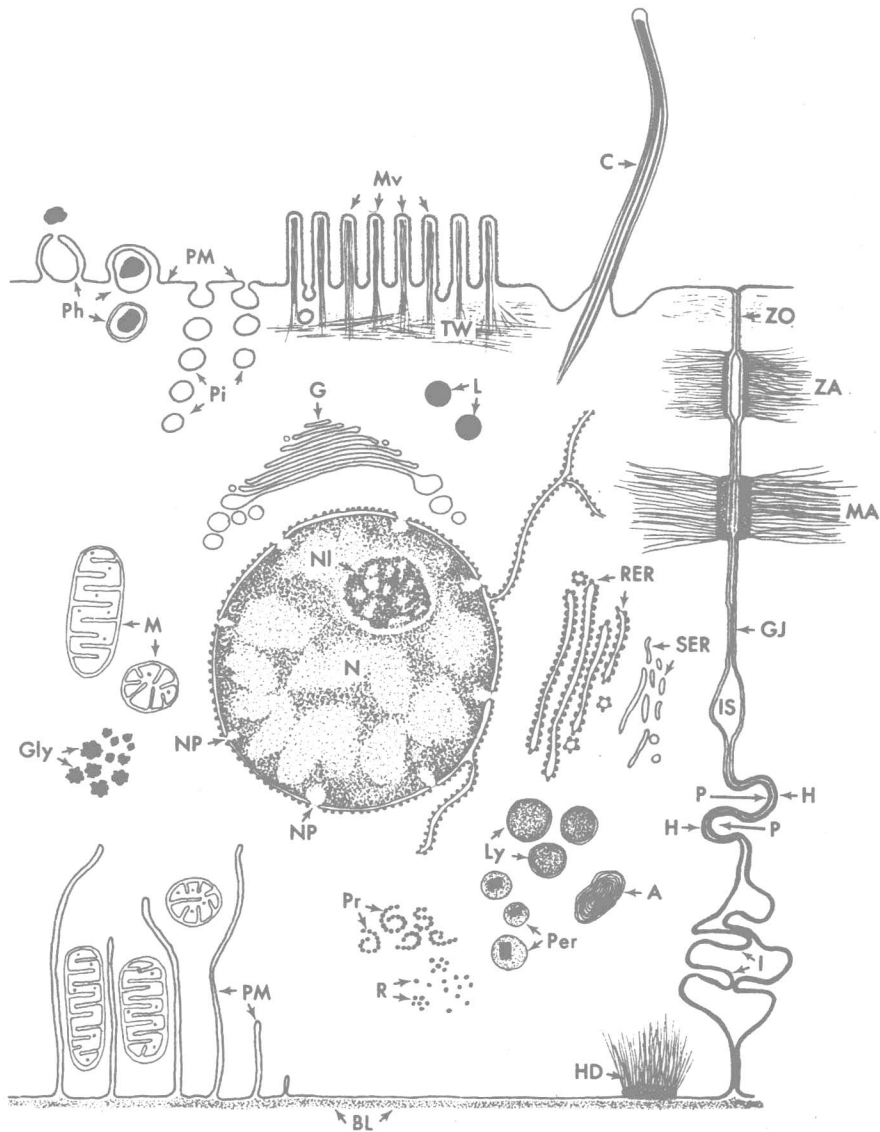

Fig. 1-1. Schematic representation of substructures of generalized mammalian cell. *Plasma membrane, PM, and its modifications:* BL, Basal lamina; C, cilia; GJ, gap junction; H, hole; HD, hemidesmosome; I, interdigitation; IS, intercellular space; MA, macula adherens (desmosome); Mv, microvilli and their "glycocalyx" coats; P, protrusion or peg; Ph, phagocytotic vesicles; Pi, pinocytotic vesicles; ZA, zonula adherens (intermediate junctions); ZO, zonula occludens (tight junction). *Cell organelles:* A, Autophagosome; G, Golgi apparatus; Gly, glycogen particles; L, lipid droplets; Ly, lysosome; M, mitochondria; N, nucleus; NI, nucleolus; Per, peroxisome; Pr, polyribosomes; R, ribosome; RER, rough endoplasmic reticulum; SER, smooth endoplasmic reticulum; TW, terminal web and its microfilaments.

Fig. 1-2. Trilaminar appearance of unit membrane. (720,000 $\times$.)

Fig. 1-3. **A**, Microvilli on cell surface. Outer membrane of all microvilli is covered with fine filamentous material (glycocalyx). Core of individual microvilli consists of microfilaments that interweave with those of the terminal web at their base. **B**, Cross section of microvilli showing glycocalyx on outer surface of their surface membranes and central filamentous cores. (**A**, 88,000 $\times$; **B**, 145,000 $\times$.)

by an electron-lucent line 3 to 4 nm thick (Fig. 1-2). The total thickness of this trilayer structure is 7.5 to 10 nm. Despite the general morphologic similarity of all fixed and sectioned membranes, there is a considerable diversity in both the chemical composition and the width of the layers of trilaminar membranes taken from various cells and from different membranes of the same cell. In fact, some studies of

fixed, sectioned membranes suggest that true layers do not exist, but rather that certain membranes may be composed of globular units. Ultramicroscopic examination of surface replicas prepared from membranes split through their core (presumably through the electron-lucent layer) also shows tiny globular units whose distribution varies in different cells. Indeed, these globular structures can be moved

by certain manipulations of the cell before it is fixed. Globular structures in the core of the plasma membrane appear to be continuous with a variety of receptors on the outer surface of the membrane and, perhaps, with a protein "tail" that projects from the cytoplasmic side. The outer surface of the cell membrane contains a partial coating of mucopolysaccharides, such as sialic acid.²⁰ Properly fixed, this surface coat appears on some types of cells as a fuzzy layer, termed the *glycocalyx* (Fig. 1-3).

The molecular structure of cellular membranes is still unknown, and theorists have been challenged to provide a hypothesis for the biophysical configuration of membranes that explains morphologic observations, biochemical composition, and functional characteristics, such as permeability, antigenicity, electrical conductivity, etc. A variety of theories now exists, but the oldest still retains considerable credibility in its recently modified form. This lipid-bilayer theory postulates that lipid molecules are oriented in two layers in cell membranes, with their hydrophilic ends turned outward and their hydrophobic ends turned inward. An early version of this theory postulated that lipid-lined pores penetrated the bilayer (to explain permeability) and that the hydrophilic surfaces were covered by protein

molecules in the extended form. More recent variations postulate the presence within the membrane of globular proteins that are exposed on one or both surfaces and that mediate transport and other membrane functions. Other theories hold that the cell membrane is composed of lipid in either the liquid-crystalline state or in the form of lipid micelles in which globular proteins are partly or completely embedded.

On many cells the surface area of the plasma membrane is increased by folds or projections. *Microvilli* are 1 μm long by 0.1 μm wide cylindrical protrusions of membrane surrounding a cytoplasmic core containing a bundle of microfilaments (Fig. 1-3.). The microfilaments in the cores of microvilli merge with the submembrane microfilamentous web (terminal web). Microvilli are especially numerous on absorptive and secretory surfaces of cells, where they vastly increase the cell's surface area. Membranes of cells involved in water transport may exhibit complex foldings distinct from microvilli; these also augment the cell's surface.

Cytosol

Cytosol is the cytoplasmic ground substance, the watery, gel-like mixture in which the cell's

Fig. 1-4. Mitochondria sectioned both longitudinally and across. (25,000 $\times$.)

organelles and inclusions are suspended. The cytosol provides the matrix in which all the subcellular organelles are embedded. Many enzymatic reactions occur outside formed organelles, mediated by enzymes suspended or dissolved in the cytosol. Some processes occurring in the cytosol may be linked to enzymatic steps taking place in organelles. The cytosol doubtless has a highly detailed structure, which we are unable to observe with presently available techniques. Despite our lack of detailed insight into the composition and function of the cytosol, its role in cell functions should not be underestimated.

Mitochondria

Although the general morphologic features of mitochondria are similar in all mammalian cells, their precise structural details (especially the arrangement of their internal cristae) vary considerably.³⁶ Typical mitochondria (Fig. 1-4) are 0.5 to 1.0 μm in diameter and 3 to 5 μm in length. They are enveloped by a smooth outer membrane and contain a variably folded

inner membrane.²⁶ The inner membrane may be composed of shelflike ridges, tubules, or concentric layers. The elaborate foldings of the inner membrane are termed *cristae*. Outer and inner membranes delimit several actual or potential spaces: the matrix space within the inner membrane, the intercrystal space between the two unit membranes of cristae, and the peripheral space between outer and inner membranes. If cristae are merely folds of a continuous inner membrane, peripheral and intercrystal spaces may be continuous; the situation is not established with certainty. In the so-called orthodox or typical configuration, outer and inner mitochondrial membranes are closely apposed and peripheral and intercrystal spaces are minimal.

Mitochondria are composed mainly of lipid and protein. Nearly half of the protein appears to be enzymes that are components of integrated pathways, such as the Krebs tri-carboxylic acid cycle. All of the lipid is in the membrane. The outer membrane closely resembles other cytomembranes, both chemically

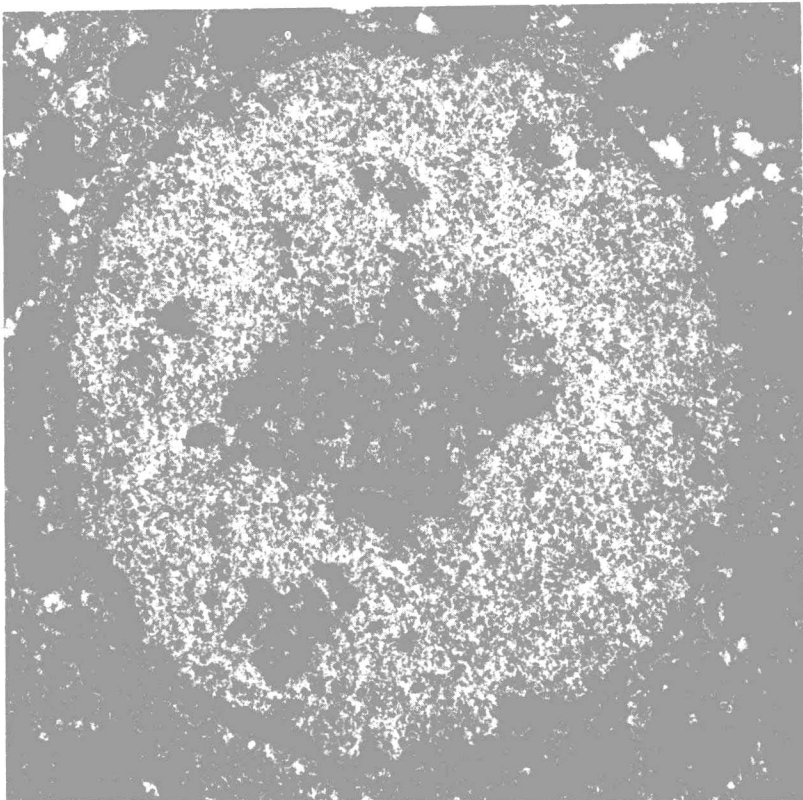

Fig. 1-5. Nucleus. Nuclear chromatin contains a few aggregates of heterochromatin around the inner nuclear membrane; most of the nucleolus is composed of euchromatin. Nucleolus is visible in center of nucleus. (11,000 $\times$)