主审 ■ 徐恩多 凌光烈
主编 ■ 徐国成 韩秋生 舒 强 邹卫东

第
二
版

局部解剖学 彩色图谱

ATLAS
COLOUR ATLAS OF REGIONAL ANATOMY



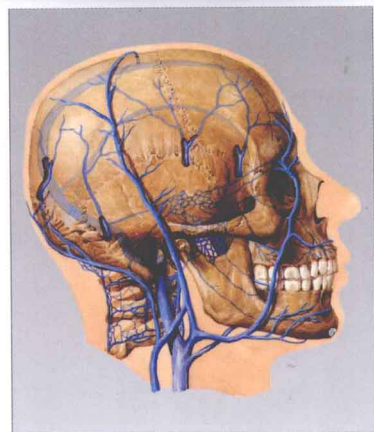

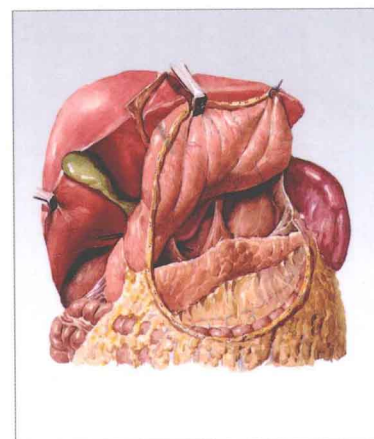

辽宁科学技术出版社

THE NEW YORK PUBLIC LIBRARY
ASTOR LENOX TILDEN FOUNDATION
500 5TH AVENUE NEW YORK, N.Y. 10017

THE NEW YORK PUBLIC LIBRARY
ASTOR LENOX TILDEN FOUNDATION
500 5TH AVENUE NEW YORK, N.Y. 10017

THE NEW YORK PUBLIC LIBRARY
ASTOR LENOX TILDEN FOUNDATION
500 5TH AVENUE NEW YORK, N.Y. 10017

THE NEW YORK PUBLIC LIBRARY ASTOR LENOX TILDEN FOUNDATION 500 5TH AVENUE NEW YORK, N.Y. 10017

THE NEW YORK PUBLIC LIBRARY
ASTOR LENOX TILDEN FOUNDATION
500 5TH AVENUE NEW YORK, N.Y. 10017





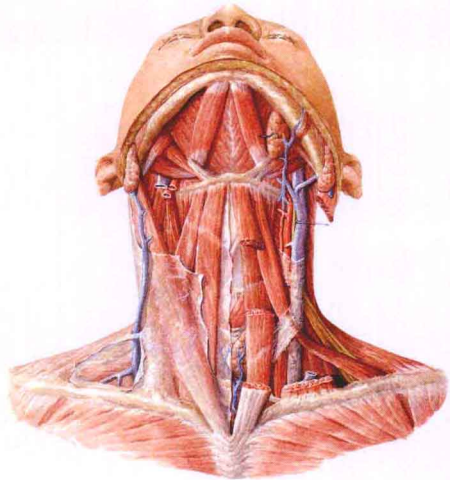

主审 ■ 徐恩多 凌光烈

主编 ■ 徐国成 韩秋生 舒 强 邹卫东

局部解剖学

彩色图谱

REGIONAL ANATOMY

第二版



辽宁科学技术出版社

中国·沈阳

《局部解剖学彩色图谱》编委会名单

主 审 徐恩多 凌光烈
主 编 徐国成 韩秋生 舒 强 邹卫东
副 主 编 雍刘军 陆培荣 张本斯 阎文柱 余 彦 颜 玲 牛松青 胡振武
秦 毅 付升旗

编绘人员 (按姓氏笔画为序)

门广智 马 勇 牛建国 王 勇 王巧玲 王焕来 王登科 邓凤春
包翠芬 卢 硕 任占川 刘 兵 刘文庆 孙文才 孙石柱 成家茂
朱云峰 江会勇 米永杰 许本科 齐金萍 何宇红 余修贵 余资江
张 杰 张彧婷 李 雷 李立新 李光忠 李军平 李成武 沙 峰
陈 禹 孟 健 武建军 姜 东 姜 扬 胡章颜 赵克勇 郭林娜
常洪贤 董 梁 蒋 鸪

标本制作 刘铁生 刘瑞昌 姜振林

图书在版编目 (CIP) 数据

局部解剖学彩色图谱 / 徐国成等主编. —2版. —沈阳: 辽宁科学技术出版社, 2012.2
ISBN 978-7-5381-7328-4

I. 局... II. ①徐... III. 局部解剖学—图谱 IV. R323-64

中国版本图书馆 CIP 数据核字 (2012) 第 008886 号

局 部 解 剖 学 彩 色 图 谱

出 版 者: 辽宁科学技术出版社
地址: 沈阳市和平区十一纬路 29 号
邮编: 110003
联系电话: 024-23284374
邮购咨询电话: 024-23284502
E-mail: lkzsb@mail.lnpgc.com.cn
http://www.lnkj.com.cn

印 刷 者: 沈阳天择彩色广告印刷有限公司
发 行 者: 各地新华书店
开 本: 190mm × 260mm
字 数: 300 千字

印 张: 13.5
插 页: 4
印 数: 10001~13000
出版时间: 2003 年 6 月第 1 版
2012 年 2 月第 2 版
印刷时间: 2012 年 2 月第 3 次印刷
责任编辑: 宋纯智 邓文军
封面设计: 刘 枫
版式设计: 于 浪
责任校对: 东 戈
定 价: 70.00 元

局部解剖学彩色图谱

吴阶平题



序

PREFACE

局部解剖学是每个临床医生必须掌握的基本知识，而对手术科室的医生来说，更为重要。不论进行何种手术，从切口部位的选择，逐层分离组织，分辨主要血管、神经的行走，到切除脏器，修复血管，重建管道等等，无不需熟悉手术部位的局部解剖。但要掌握这些基本知识，就必须有一本简明扼要的局部解剖学图谱，让手术者一目了然，一阅全解。在我 55 年的外科临床工作中，经常翻阅局部解剖学图谱，手术前我习惯地重新温习图谱，手术时有时还将图谱摆在手术台旁作指引。我深深感到一本优秀的局部解剖学图谱是临床外科医生永远要请教的老师。

本图谱的编绘者，通过多年的教材建设、教学、科研和外科医疗实践，深深体会到我国应当有一本自己编绘的《局部解剖学彩色图谱》。几年来他们以极大的毅力、充沛的精力，克服了种种困难，终于编绘出了这本《局部解剖学彩色图谱》，填补了国内的这个久久存在的空白。全书

365 幅彩色图，共分八个部分，即：头、颈、胸、腹、盆部和会阴、脊柱、上肢、下肢。这些图的绘制主要根据解剖标本的写生，力求反映中国人自己的人体结构特点，仅部分图谱参阅了国内外图谱资料，予以改绘或综合绘制而成。由于进行了绘画技巧的艺术加工，图谱显得格外清晰。图内注解采用了中英文名词对照，便于阅读。这样一本彩色的、用国人资料绘成的《局部解剖学图谱》，在国内实属首创。

让我以万分喜悦的心情，祝贺这本《局部解剖学彩色图谱》的问世。它是一本很有实用价值的图谱，我热忱地推荐给临床各科室的医生，特别是各手术科室的医生，当然，也推荐给医学院校的师生。

同济医科大学

束法祖

中国科学院院士
全国高等医药院校临床医学专业
教材评审委员会名誉主任委员

前言

INTRODUCTION

局部解剖学是在系统解剖学的基础上对人体结构的进一步的认识,是对人体某一特定局部的结构进行综合研究的一门学科。它是临床各科医生,特别是手术科室的医生从事医疗实践的重要基础,也是医学生临床实习前期的一门重要必修课。

随着现代医学新技术的不断进步以及在临床上的应用,如介入诊断和治疗技术,内镜技术,胸、腹腔镜技术,核磁共振成像技术,CT,放射性同位素诊断和治疗技术,生物工程学成果等在人体上的应用,人们更加需要学习局部解剖学,从不同角度深入认识人体。

局部解剖学是一门形态科学,尽管许多人可以通过阅读局部解剖学的教材和参考书来了解人体的局部解剖知识,但由于缺乏足够的插图,实际上很难真正理解有关解剖问题。

很多年来,作者在教学、临床医疗实践及承担编写国家教材任务中,深深感到需要有一本按中国人体标本编绘的局部解剖学彩色图谱。为了填补这个空白,我们组成编绘班子,经过数年的努力,编绘成这本《局部解剖学彩色图谱》。《局部解剖学彩色图谱》从第一次出版诞生至今已近10年,尽管已印刷5次,但仍不能满足读者的需求。本次改版除了对原有图进行修订外,还增加了一些临床经常涉及到的解剖结构变异的内容,使读者对局部解剖学有一个更深入的认识。

本图谱共分8个部分,即:头、颈、胸、腹、

盆部和会阴、脊柱区及上、下肢,共有彩图约365幅,力求反映我国人体结构的特点。在编绘过程中,参阅了大量国内、外图谱和文献资料,遵循国内高、中等医学院校教学大纲的要求。全书名词以全国自然科学名词审定委员会公布的“人体解剖学名词”(1991)为准。

本图谱大部分彩图都以标本写生为主,并尽力还原器官结构的本来色彩,使彩图更具真实性和艺术性。由于是用彩色绘制以及在艺术上的加工和创新,使本图谱较线条图或水墨图更为清晰、精美,使读者一目了然,学习方便。因此,它是一本采用水彩绘画语言表现人体结构的医学图谱。图内解剖名词采用中英文对照,有利于学习。

本图谱的编绘,曾蒙著名外科学家吴阶平院士、裘法祖院士及著名解剖学家何光觐教授等的大力支持与帮助,在此一并表示衷心感谢,同时感谢中国医科大学的各级领导对本图谱的关心和支持。

本书自第一版出版以来,已近九年时间,受到了广大读者的欢迎,此次修订,改正了书中的差错和疏漏。由于编者水平所限,虽经第二版修订,缺点和错误在所难免,敬请同行不吝赐教,以便进一步完善。

编者

于中国医科大学

目录

CONTENTS

头 部 THE HEAD

1

1. 颅 (前面观) The skull (anterior view) -----	2
2. 颅 (侧面观) The skull (lateral view) -----	3
3. 颅底 (下面观) Base of the skull (inferior view) -----	4
4. 颅 (上面观) The skull (superior view) -----	5
5. 颅 (后面观) The skull (posterior view) -----	5
6. 颅底 (内面观) Base of the skull (internal view) -----	6
7. 颅底、硬脑膜和脑神经 The base of the skull, cerebral dura mater and cranial nerves -----	7
8. 硬脑膜、硬脑膜窦和脑神经 Cerebral dura mater, sinuses of dura mater and cranial nerves -----	8
9. 矢状窦、横窦和乙状窦的体表投影 Surface projections of sagittal sinus, transverse sinus and sigmoid sinus -----	9
10. 乳突、乙状窦和面神经的关系 Relations of the mastoid process and sigmoid sinus to the facial nerves -----	9
11. 脑干和颈髓 (后面观) Brain stem and cervical spinal cord (posterior view) -----	10
12. 海绵窦 (矢状断面) Cavernous sinus (sagittal section) -----	11
13. 海绵窦 (冠状断面) Cavernous sinus (coronal section) -----	11
14. 海绵窦及其周围结构 Cavernous sinus and its surrounding structures -----	11
15. 颅顶的层次 Layers of the top of the skull -----	12
16. 板障静脉 Diploic veins -----	12
17. 头顶的血管和神经 Blood vessels and nerves of the top of the head -----	13
18. 颞区的层次 Layers of the temporal region -----	13
19. 脑膜中动脉的体表投影 Surface projection of the middle meningeal artery -----	14
20. 脑膜中动脉的分布区域 Distributional area of the middle meningeal artery -----	14
21. 眉毛、眉弓和额叶的关系 Relations among supercilia, superciliary arch and frontal lobe -----	15
22. 面动脉、腮腺、腮腺管和颞浅动脉的体表投影 Surface projections of the facial artery, parotid gland, parotid duct and superficial temporal artery -----	15
23. 头面部血管和神经 (侧面观) (1) Blood vessels and nerves of the head and face (lateral view) (1) -----	16
24. 腮腺 The parotid gland -----	17
25. 腮腺床 The parotid bed -----	17
26. 头面部血管和神经 (侧面观) (2) Blood vessels and nerves of the head and face (lateral view) (2) -----	18
27. 面深层的血管和神经 (侧面观) (1) Blood vessels and nerves of the deep layer of the face (lateral view) (1) -----	19
28. 面深层的血管和神经 (侧面观) (2) Blood vessels and nerves of the deep layer of the face (lateral view) (2) -----	20
29. 面深层的血管和神经 (侧面观) (3) Blood vessels and nerves of the deep layer of the face (lateral view) (3) -----	21
30. 腮腺、舌下腺和下颌下腺 Parotid gland, sublingual gland and submandibular gland -----	22
31. 下颌三角及其内容 Submandibular triangle and its contents -----	22
32. 面侧区的间隙 (水平断面) Spaces of the lateral region of the face (horizontal section) -----	23
33. 面侧区的间隙 (冠状断面) Spaces of the lateral region of the face (coronal section) -----	23
34. 颅内、外静脉的交通 Communications of the intra and extracranial veins -----	24
35. 新生儿颅骨 (前面观) Skull of the newborn infant (anterior view) -----	25
36. 新生儿颅骨 (侧面观) Skull of the newborn infant (lateral view) -----	25
37. 新生儿颅骨 (上面观) Skull of the newborn infant (superior view) -----	26

38. 新生儿颅底 (外面观) The base of the skull of the newborn infant (lateral view)-----	26
---	----

颈 部 THE NECK

27

39. 颈部肌肉 (前面观) Muscles of the neck (anterior view) -----	28
40. 颈部肌肉 (侧面观) Muscles of the neck (lateral view) -----	29
41. 颈部浅层的结构 Structures of the superficial layer of the neck -----	30
42. 颈动脉三角及其内容 (1) Carotid triangle and its contents (1) -----	30
43. 颈动脉三角及其内容 (2) Carotid triangle and its contents (2) -----	31
44. 枕三角及其内容 (1) Occipital triangle and its contents (1) -----	32
45. 枕三角及其内容 (2) Occipital triangle and its contents (2) -----	32
46. 颈部深层的结构 Structures of the deep layer of the neck -----	33
47. 甲状腺及其毗邻 (前面观) Thyroid gland and its relations (anterior view) -----	34
48. 甲状腺及其毗邻 (后面观) Thyroid gland and its relations (posterior view) -----	34
49. 甲状腺及其毗邻 (侧面观) Thyroid gland and its relations (lateral view) -----	35
50. 前斜角肌及其毗邻 Scalenus anterior muscle and its relations -----	35
51. 颈根部 (前面观) Root of the neck (anterior view) -----	36
52. 颈根部 (上面观) Root of the neck (superior view) -----	36
53. 颈根部 (侧面观) Root of the neck (lateral view) -----	36
54. 颈丛 Cervical plexus -----	37
55. 颈部深层肌肉 Muscles of the deep layer of the neck -----	37
56. 颈部筋膜 (水平断面) Fascia of the neck (horizontal section) -----	38
57. 颈部筋膜 (正中矢状断面) Fascia of the neck (median sagittal section) -----	38
58. 颈部浅层淋巴 Lymph of the superficial layer of the neck -----	39
59. 颈部深层淋巴 Lymph of the deep layer of the neck -----	40

胸 部 THE THORAX

41

60. 胸前壁 (内面观) The anterior thoracic wall (internal view) -----	42
61. 肋间神经及其分布 Intercostal nerves and their distribution -----	42
62. 乳房 Mamma -----	43
63. 乳房纵切面 Longitudinal section of the mamma -----	43
64. 乳腺的淋巴 Lymph of the mammary gland -----	44
65. 胸前壁 Anterior thoracic wall -----	44
66. 肺和胸膜的体表投影 (前面观) Surface projections of the lungs and pleura (anterior view) -----	45
67. 肺和胸膜的体表投影 (后面观) Surface projections of the lungs and pleura (posterior view) -----	45
68. 左肺和胸膜的体表投影 (左外侧面观) Surface projections of the left lung and pleura (left lateral view) -----	46
69. 右肺和胸膜的体表投影 (右外侧面观) Surface projections of the right lung and pleura (right lateral view) -----	46
70. 气管和肺段支气管 Trachea and segmental bronchi -----	47
71. 支气管肺段 (前面观) Bronchopulmonary segments (anterior view) -----	48
72. 支气管肺段 (后面观) Bronchopulmonary segments (posterior view) -----	48
73. 支气管肺段 (左外面观) Bronchopulmonary segments (left lateral view) -----	49
74. 支气管肺段 (右外面观) Bronchopulmonary segments (right lateral view) -----	49
75. 支气管肺段 (左内面观) Bronchopulmonary segments (left medial view) -----	49
76. 支气管肺段 (右内面观) Bronchopulmonary segments (right medial view) -----	49
77. 肺的淋巴管和淋巴结 Pulmonary lymphatic ducts and lymph nodes -----	50
78. 胸腺、心包、胸膜和肺 (前面观) Thymus, pericardium, pleura and lungs (anterior view) -----	50
79. 上纵隔器官和心包 Organs of the superior mediastinum and pericardium -----	51
80. 上纵隔的结构和心 Structures of the superior mediastinum and heart -----	52
81. 心包腔 (1) Pericardial cavity (1) -----	53
82. 心包腔 (2) Pericardial cavity (2) -----	53
83. 心的血管 (前面观) Blood vessels of the heart (anterior view) -----	54

84. 心的血管 (后面观) Blood vessels of the heart (posterior view)	54
85. 右心房 (内面观) Right atrium (internal view)	55
86. 右心室 (内面观) Right ventricle (internal view)	55
87. 左心房和左心室 (内面观) Left atrium and ventricle (internal view)	56
88. 左心室 (内面观) Left ventricle (internal view)	56
89. 心脏的瓣膜 (上面观) Valves of the heart (superior view)	57
90. 房间隔和室间隔 Interatrial septum and interventricular septum	57
91. 心传导系统 (右内面观) Conduction system of the heart (right internal view)	58
92. 心传导系统 (左内面观) Conduction system of the heart (left internal view)	58
93. 纵隔 (左内面观) Mediastinum (left internal view)	59
94. 纵隔 (右内面观) Mediastinum (right internal view)	60
95. 肺根 (前面观) Pulmonary roots (anterior view)	61
96. 肺根 (后面观) Pulmonary roots (posterior view)	61
97. 后纵隔 (1) Posterior mediastinum (1)	62
98. 支气管动脉 Bronchial arteries	62
99. 后纵隔 (2) Posterior mediastinum (2)	63
100. 后纵隔 (3) Posterior mediastinum (3)	64
101. 食管血管 Blood vessels of the esophagus	65
102. 膈 (上面观) Diaphragm (superior view)	66
103. 膈 (下面观) Diaphragm (inferior view)	66

腹部 THE ABDOMEN

67

104. 腹部分区和器官投影 Subregions of the abdomen and surface projections of the organs	68
105. 腹前外侧壁 (1) Anterolateral abdominal wall (1)	69
106. 腹前外侧壁 (2) Anterolateral abdominal wall (2)	70
107. 腹前外侧壁 (3) Anterolateral abdominal wall (3)	71
108. 腹壁的层次 Layers of the abdominal wall	72
109. 腹前壁 (内面观) Anterior abdominal wall (internal view)	73
110. 腹股沟区 (内面观) Inguinal region (internal view)	73
111. 腹股沟区 (1) Inguinal region (1)	74
112. 腹股沟区 (2) Inguinal region (2)	74
113. 腹股沟区 (3) Inguinal region (3)	75
114. 腹股沟区 (4) Inguinal region (4)	75
115. 结肠下区的腹膜腔 (1) Peritoneal cavity of subcolic region (1)	76
116. 结肠下区的腹膜腔 (2) Peritoneal cavity of subcolic region (2)	76
117. 女性腹腔 (正中矢状切面) Female abdominal cavity (median sagittal section)	77
118. 胃 (前面观) Stomach (anterior view)	78
119. 网膜囊 (1) Omental bursa (1)	78
120. 网膜囊 (2) Omental bursa (2)	79
121. 胃床 Bed of the stomach	79
122. 胃的肌肉 Muscles of the stomach	80
123. 胃腔 (内面观) Cavity of the stomach (internal view)	80
124. 胃的血管 (前面观) Blood vessels of the stomach (anterior view)	81
125. 胃的血管 (后面观) Blood vessels of the stomach (posterior view)	81
126. 胃的迷走神经 (前面观) Vagus nerve of the stomach (anterior view)	82
127. 胃的迷走神经 (后面观) Vagus nerve of the stomach (posterior view)	82
128. 胃的淋巴 (前面观) Lymph of the stomach (anterior view)	83
129. 胃的淋巴 (后面观) Lymph of the stomach (posterior view)	83
130. 肝及其韧带 (前面观) Liver and its ligaments (anterior view)	84
131. 肝及其韧带 (后面观) Liver and its ligaments (posterior view)	84
132. 肝及其韧带 (上面观) Liver and its ligaments (superior view)	84

133. 第二肝门 Second porta hepatis	84
134. 肝 (下面观) Liver (inferior view)	85
135. 第一肝门及其结构 First porta hepatis and its structures	85
136. Couinaud 肝段 Couinaud's liver segments	85
137. 格利森系统、肝叶和肝段 (前面观) Glisson's system, hepatic lobes and segments (anterior view)	86
138. 格利森系统、肝叶和肝段 (下面观) Glisson's system, hepatic lobes and segments (inferior view)	86
139. 腹腔干的变异 Variations in celiac trunk	87
140. 肝动脉的变异 Variations of hepatic arteries	88
141. 肝外胆道 Extrahepatic duct	89
142. 胆囊管变异 Variations of the cystic ducts	89
143. 胆囊三角 Cystic triangle	89
144. 胆囊动脉变异 Variations of the cystic arteries	89
145. 肝门静脉和门腔静脉吻合 Hepatic portal vein and portocaval venous anastomosis	90
146. 胃、胰、脾及十二指肠的静脉 Veins of stomach, pancreas, spleen and duodenum	90
147. 胰和十二指肠 (前面观) Pancreas and duodenum (anterior view)	91
148. 胰头和十二指肠后面的毗邻 Relations of the posterior aspect of the pancreatic head and duodenum	91
149. 胰和十二指肠的动脉 (前面观) Pancreatic and duodenal arteries (anterior view)	92
150. 胰和十二指肠的动脉 (后面观) Pancreatic and duodenal arteries (posterior view)	92
151. 肝外胆道和胰管 Extrahepatic bile duct and pancreatic duct	93
152. 胰管的变异 Variations of the pancreatic duct	93
153. 胆道和胰管结合处的变异 Variations in the union of the bile and pancreatic ducts	93
154. 空肠 Jejunum	94
155. 回肠 Ileum	94
156. 结肠的血管和淋巴 Blood vessels and lymph of the colon	94
157. 结肠动脉的变异 Variations in colic arteries	95
158. 阑尾的位置 Positions of the vermiform appendix	96
159. 阑尾位置的变异 Variations of the vermiform appendicular position	96
160. 回肠末端、阑尾和盲肠的血管 Blood vessels of the distal end of the ileum, vermiform appendix and cecum	96
161. 回盲部 (外面观) Ileocecal part (external view)	97
162. 回盲部 (内面观) Ileocecal part (internal view)	97
163. 盲肠及阑尾动脉的变异 Variations of cecal and appendicular arteries	98
164. 腹膜后隙及其器官和结构 Retroperitoneal space and its organs and structures	99
165. 腹膜后隙及其大血管 Retroperitoneal space and its large blood vessels	100
166. 肾、肾上腺和输尿管的血管 Blood vessels of the kidneys, suprarenal glands and ureters	101
167. 腹膜后隙的自主神经 Autonomic nerves of the retroperitoneal space	102
168. 腹膜后隙的淋巴 Lymph of the retroperitoneal space	103
169. 肾和输尿管的体表投影 Surface projections of the kidneys and ureters	104
170. 右肾 (前面观) Right kidney (anterior view)	104
171. 右肾 (后面观) Right kidney (posterior view)	104
172. 肾窦及其结构 Renal sinus and its structures	104
173. 肾的额状断面 (后面观) Frontal section of the kidney (posterior view)	104
174. 肾段和肾段动脉 (前面观) Renal segments and renal segmental arteries (anterior view)	105
175. 肾段和肾段动脉 (后面观) Renal segments and renal segmental arteries (posterior view)	105
176. 右肾前面的毗邻 Anterior relations of the right kidney	105
177. 左肾前面的毗邻 Anterior relations of the left kidney	105
178. 肾筋膜 (通过第2腰椎横断面) Renal fasciae (transverse section through the second lumbar vertebra)	106
179. 肾筋膜 (通过右肾的矢状断面) Renal fasciae (sagittal section through the right kidney)	106

盆部和会阴 THE PELVIS AND PERINEUM

107

180. 男性骨盆 (前面观) Male pelvis (anterior view)	108
181. 女性骨盆 (前面观) Female pelvis (anterior view)	108

182. 男性骨盆 (上面观) Male pelvis (superior view) -----	109
183. 女性骨盆 (上面观) Female pelvis (superior view) -----	109
184. 女性骨盆 (下面观) Female pelvis (inferior view) -----	110
185. 女性骨盆 (后面观) Female pelvis (posterior view) -----	110
186. 骨盆正中矢状断面 (内面观) Median sagittal section of the pelvis (internal view) -----	111
187. 骨盆 (外面观) Pelvis (lateral view) -----	111
188. 会阴盆间隙 Perineopelvic space -----	112
189. 男性盆腔 (正中矢状切面) Male pelvic cavity (median sagittal section) -----	112
190. 女性盆腔 (正中矢状切面) Female pelvic cavity (median sagittal section) -----	113
191. 男性盆腔内容 (上面观) Male pelvic contents (superior view) -----	114
192. 女性盆腔内容 (上面观) Female pelvic contents (superior view) -----	114
193. 男性盆腔 (左旁正中矢状断面) The male pelvic cavity (left paramedian sagittal section) -----	115
194. 女性盆腔 (左旁正中矢状断面) The female pelvic cavity (left paramedian sagittal section) -----	115
195. 男性盆腔的血管 (左旁正中矢状断面) Blood vessels of the male pelvic cavity (left paramedian sagittal section) -----	116
196. 男性盆腔的动脉 (正中矢状切面) Arteries of the male pelvic cavity (median sagittal section) -----	117
197. 女性盆腔的血管 (左旁正中矢状断面) Blood vessels of the female pelvic cavity (left paramedian sagittal section) -----	118
198. 女性盆腔的动脉 (正中矢状切面) Arteries of the female pelvic cavity (median sagittal section) -----	119
199. 直肠和肛管的肌肉 Muscles of the rectum and anal canal -----	120
200. 肛门括约肌 (冠状断面) Anal sphincters (coronal section) -----	120
201. 直肠和肛管内面观 (冠状断面) Internal view of the rectum and anal canal (coronal section) -----	121
202. 直肠和肛管的血管 Blood vessels of the rectum and anal canal -----	122
203. 男性外生殖器的血管和神经 Blood vessels and nerves of the male external genital organs -----	123
204. 阴囊、睾丸和精索被膜 Coats of the scrotum, testis and spermatic cord -----	123
205. 阴道、子宫和卵巢的血管 (上面观) Blood vessels of the vagina, uterus and ovary (superior view) -----	124
206. 子宫、卵巢和输卵管 Uterus, ovary and uterine tube -----	124
207. 男性会阴分区 Regions of the male perineum -----	125
208. 女性会阴分区 Regions of the female perineum -----	125
209. 男性会阴的血管和神经 (1) Blood vessels and nerves of the male perineum (1) -----	126
210. 男性会阴的血管和神经 (2) Blood vessels and nerves of the male perineum (2) -----	126
211. 女性会阴的血管和神经 (1) Blood vessels and nerves of the female perineum (1) -----	127
212. 女性会阴的血管和神经 (2) Blood vessels and nerves of the female perineum (2) -----	127
213. 男性盆腔冠状断面 Coronal section of the male pelvic cavity -----	128
214. 女性盆腔冠状断面 Coronal section of the female pelvic cavity -----	128

脊柱和脊髓 THE SPINAL COLUMN AND SPINAL CORD

129

215. 寰椎 (上面观) Atlas (superior view) -----	130
216. 寰椎 (下面观) Atlas (inferior view) -----	130
217. 寰椎和枢椎 (正中矢状断面) Atlas and axis (median sagittal section) -----	130
218. 枢椎 (前面观) Axis (anterior view) -----	130
219. 枢椎 (后面观) Axis (posterior view) -----	130
220. 寰枕和寰枢关节 (后面观) Atlantooccipital and atlantoaxial joints (posterior view) -----	131
221. 翼状韧带和齿突尖韧带 (后面观) Alar ligament and apical ligament of dens (posterior view) -----	131
222. 寰枕关节 (上面观) Atlantooccipital joint (superior view) -----	131
223. 枕骨、寰椎和枢椎的连结 (前面观) Joints between occipital bone, atlas and axis (anterior view) -----	132
224. 枕骨、寰椎和枢椎的连结 (后面观) Joints between occipital bone, atlas and axis (posterior view) -----	132
225. 枕骨、寰椎和枢椎的连结 (内面观) Joints between occipital bone, atlas and axis (internal view) -----	132
226. 第4颈椎 (上面观) 4th cervical vertebra (superior view) -----	133
227. 第4颈椎 (下面观) 4th cervical vertebra (inferior view) -----	133
228. 第4颈椎 (后面观) 4th cervical vertebra (posterior view) -----	133

229. 第4颈椎 (左前面观) 4th cervical vertebra (left anterior view) -----	133
230. 第7颈椎 (上面观) 7th cervical vertebra (superior view)-----	133
231. 第7颈椎 (下面观) 7th cervical vertebra (inferior view)-----	133
232. 椎动脉、颈神经和颈椎 (上面观) Vertebral artery, cervical nerve and cervical vertebra (superior view)-----	134
233. 颈椎 (前面观) Cervical vertebra (anterior view)-----	134
234. 颈椎 (外面观) Cervical vertebra (lateral view)-----	134
235. 第8胸椎 (上面观) 8th thoracic vertebra (superior view) -----	135
236. 第8胸椎 (下面观) 8th thoracic vertebra (inferior view) -----	135
237. 第6、7、8胸椎 (外面观) 6th, 7th and 8th thoracic vertebrae (lateral view) -----	135
238. 第7、8胸椎 (前面观) 7th, 8th thoracic vertebrae (anterior view)-----	135
239. 第7、8胸椎 (后面观) 7th, 8th thoracic vertebrae (posterior view) -----	135
240. 胸椎和肋的连结 (外面观) Joints of the thoracic vertebrae and ribs (lateral view)-----	136
241. 胸椎的连结 (示黄韧带) Joints of the thoracic vertebrae (showing ligamentum flavum)-----	136
242. 胸椎和肋的连结 (后面观) Joints of the thoracic vertebrae and ribs (posterior view) -----	136
243. 胸椎的连结 (前面观) Joints of the thoracic vertebrae (anterior view) -----	137
244. 胸椎的连结 (示后纵韧带) Joints of the thoracic vertebrae (showing posterior longitudinal ligament) -----	137
245. 胸椎和肋的连结 Joints of the thoracic vertebra and ribs-----	137
246. 第4腰椎 (上面观) 4th lumbar vertebra (superior view)-----	138
247. 第4腰椎 (下面观) 4th lumbar vertebra (inferior view) -----	138
248. 第3、4腰椎 (外面观) 3th, 4th lumbar vertebrae (lateral view)-----	138
249. 第3、4腰椎 (前面观) 3th, 4th lumbar vertebrae (anterior view)-----	138
250. 第3、4腰椎 (后面观) 3th, 4th lumbar vertebrae (posterior view)-----	138
251. 腰椎的连结 Joints of the lumbar vertebrae -----	139
252. 骨纤维孔、管和脊神经后支 Osteofibrous foramen, canal and posterior branch of spinal nerve -----	139
253. 腰椎间盘、脊神经和马尾 Lumbar intervertebral disc, spinal nerve and cauda equina -----	139
254. 骶管和骶、尾神经 Sacral canal and sacral, coccygeal nerves -----	140
255. 骶骨正中矢状断面 Median sagittal section of sacrum -----	140
256. 骶骨 (上面观) Sacrum (superior view) -----	140
257. 脊神经根和椎骨的关系 Relation of spinal nerve roots to vertebrae -----	141
258. 皮节 Dermatomes -----	141
259. 脊膜 (后面观) Meninges (posterior view) -----	142
260. 脊髓和脊神经 (经第4胸椎横断面) Spinal cord and spinal nerves (transverse section of 4th thoracic vertebra) ----	142
261. 脊髓的动脉 Arteries of the spinal cord-----	143
262. 脊髓的血管 Blood vessels of the spinal cord -----	144
263. 脊髓的静脉 Veins of the spinal cord -----	144
264. 背部肌肉、血管和神经 (1) Muscles, blood vessels and nerves of the back (1)-----	145
265. 背部肌肉、血管和神经 (2) Muscles, blood vessels and nerves of the back (2)-----	146
266. 背部肌肉 Muscles of the back -----	147
267. 腰下三角 Inferior lumbar triangle-----	148
268. 腰上三角 Superior lumbar triangle -----	148

上 肢 THE UPPER LIMBS

149

269. 上肢皮神经和节段分布 (前面观) Cutaneous nerves of the upper limb and its segmental distributions (anterior view) -----	150
270. 上肢皮神经和节段分布 (后面观) Cutaneous nerves of the upper limb and its segmental distributions (posterior view)-----	151
271. 腋窝和侧胸壁的血管和神经 Blood vessels and nerves of the axillary fossa and lateral thoracic wall -----	152
272. 腋窝和侧胸壁的肌肉、血管和神经 Muscles, blood vessels and nerves of the axillary fossa and lateral thoracic wall -----	153
273. 腋窝血管和神经 (1) Blood vessels and nerves in the axillary fossa (1) -----	154
274. 腋窝血管和神经 (2) Blood vessels and nerves of the axillary fossa (2) -----	155

275. 三角肌区和肩胛区 (前面观) Deltoid and scapular region (anterior view) -----	156
276. 三角肌区和肩胛区 (后面观) Deltoid and scapular region (posterior view) -----	156
277. 腋腔 (矢状断面) Axillary cavity (sagittal section) -----	157
278. 肌腱袖 Musculo — tendinous cuff -----	157
279. 臂丛 Brachial plexus -----	157
280. 臂部浅层的静脉和神经 (前面观) Veins and nerves of the superficial layer of the arm (anterior view) -----	158
281. 臂部浅层的静脉和神经 (后面观) Veins and nerves of the superficial layer of the arm (posterior view) -----	158
282. 臂部肌肉、血管和神经 (前面观) (1) Muscles, blood vessels and nerves of the arm (anterior view) (1) -----	159
283. 臂部肌肉、血管和神经 (前面观) (2) Muscles, blood vessels and nerves of the arm (anterior view) (2) -----	159
284. 臂部的肌肉、血管和神经 (前面观) (3) Muscles, blood vessels and nerves of the arm (anterior view) (3) -----	160
285. 臂部的肌肉、血管和神经 (后面观) (1) Muscles, blood vessels and nerves of the arm (posterior view) (1) -----	160
286. 臂部的肌肉、血管和神经 (后面观) (2) Muscles, blood vessels and nerves of the arm (posterior view) (2) -----	161
287. 臂部的肌肉、血管和神经 (侧面观) (1) Muscles, blood vessels and nerves of the arm (lateral view) (1) -----	161
288. 臂部的肌肉、血管和神经 (侧面观) (2) Muscles, blood vessels and nerves of the arm (lateral view) (2) -----	162
289. 通过右臂近侧 1/3 横断面 (A) Transverse section through the proximal third of the right arm (A) -----	163
290. 通过右臂中 1/3 横断面 (B) Transverse section through the middle third of the right arm (B) -----	163
291. 通过右臂远侧 1/3 横断面 (C) Transverse section through the distal third of the right arm (C) -----	163
292. 肘窝 (1) Cubital fossa (1) -----	164
293. 肘窝 (2) Cubital fossa (2) -----	164
294. 肘窝 (3) Cubital fossa (3) -----	165
295. 肘的内侧面 Medial aspect of the elbow -----	165
296. 前臂浅层的静脉和神经 (前面观) Veins and nerves of the superficial layer of the forearm (anterior view) -----	166
297. 前臂浅层的静脉和神经 (后面观) Veins and nerves of the superficial layer of the forearm (posterior view) -----	166
298. 前臂的肌肉、血管和神经 (前面观) (1) Muscles, blood vessels and nerves of the forearm (anterior view) (1) -----	167
299. 前臂的肌肉、血管和神经 (前面观) (2) Muscles, blood vessels and nerves of the forearm (anterior view) (2) ----	167
300. 前臂的肌肉、血管和神经 (前面观) (3) Muscles, blood vessels and nerves of the forearm (anterior view) (3) ----	168
301. 前臂的肌肉、血管和神经 (前面观) (4) Muscles, blood vessels and nerves of the forearm (anterior view) (4) ----	168
302. 前臂的肌肉、血管和神经 (前面观) (5) Muscles, blood vessels and nerves of the forearm (anterior view) (5) ----	169
303. 前臂的肌肉、血管和神经 (后面观) (1) Muscles, blood vessels and nerves of the forearm (posterior view) (1) ---	169
304. 前臂的肌肉、血管和神经 (后面观) (2) Muscles, blood vessels and nerves of the forearm (posterior view) (2) -----	170
305. 前臂的肌肉、血管和神经 (后面观) (3) Muscles, blood vessels and nerves of the forearm (posterior view) (3) -----	170
306. 通过右前臂近侧 1/3 横断面 (A) Transverse section through the proximal third of the right forearm (A) -----	171
307. 通过右前臂中 1/3 横断面 (B) Transverse section through the middle third of the right forearm (B) -----	171
308. 通过右前臂远侧 1/3 横断面 (C) Transverse section through the distal third of the right forearm (C) -----	171
309. 手神经和血管的体表投影 Surface projections of the nerves and blood vessels of the hand -----	172
310. 手掌的肌肉、血管和神经 (1) Muscles, blood vessels and nerves of the palm of the hand (1) -----	173
311. 手掌的肌肉、血管和神经 (2) Muscles, blood vessels and nerves of the palm of the hand (2) -----	174
312. 手掌的肌肉、血管和神经 (3) Muscles, blood vessels and nerves of the palm of the hand (3) -----	175
313. 通过腕管的结构 Structures through the carpal canal -----	175
314. 手背的静脉和神经 Veins and nerves of the dorsum of the hand -----	176
315. 手背的肌肉、肌腱、血管和神经 Muscles, tendons, blood vessels and nerves of the dorsum of the hand -----	177
316. 手的腱鞘 (掌面观) Tendinous sheath of the hand (palmar view) -----	178
317. 手的腱鞘 (背面观) Tendinous sheath of the hand (dorsal view) -----	178
318. 示指神经和血管 (侧面观) Nerves and blood vessels of the index finger (lateral view) -----	179
319. 指甲和有关结构 (背面观) Nail and related structures (dorsal view) -----	179
320. 示指远节的横断面 Transverse section of the distal phalanx of the index finger -----	179
321. 示指纵切面 Longitudinal section of the index finger -----	179
322. 示指伸肌腱 (背面观) Tendons of the extensor of the index finger (dorsal view) -----	180

323. 示指屈肌腱 (掌面观) Tendons of the flexors of the index finger (palmar view) -----	180
324. 示指的伸屈肌腱 (侧面观) Tendons of the extensor and flexors of the index finger (lateral view)-----	180

下 肢 THE LOWER LIMBS

181

325. 下肢的皮神经和节段分布 (前面观) Cutaneous nerves and segmental distributions of the lower limb (anterior view) -----	182
326. 下肢的皮神经和节段分布 (后面观) Cutaneous nerves and segmental distributions of the lower limb (posterior view)-----	183
327. 股部浅层的静脉和神经 (前面观) Veins and nerves of the superficial layer of the thigh (anterior view)-----	184
328. 股部浅层的静脉和神经 (后面观) Veins and nerves of the superficial layer of the thigh (posterior view) -----	184
329. 髋周围动脉网和膝关节动脉网 Perihip arterial network and arterial network of the knee joint -----	185
330. 骶、尾丛 (模式图) Sacral and coccygeal plexus (schema) -----	186
331. 腰丛 Lumbar plexus -----	186
332. 大腿的肌肉、血管和神经 (前内侧面观) (1) Muscles, blood vessels and nerves of the thigh (anteromedial view) (1) -----	187
333. 大腿的肌肉、血管和神经 (前内侧面观) (2) Muscles, blood vessels and nerves of the thigh (anteromedial view) (2) -----	187
334. 大腿的肌肉 (外面观) Muscles of the thigh (lateral view)-----	188
335. 臀部及大腿的肌肉、血管和神经 (后面观) (1) Muscles, blood vessels and nerves of the gluteal region and thigh (posterior view) (1) -----	188
336. 臀部及大腿的肌肉、血管和神经 (后面观) (2) Muscles, blood vessels and nerves of the gluteal region and thigh (posterior view) (2) -----	189
337. 通过右大腿近侧 1/3 横断面 (A) Transverse section through the proximal third of the right thigh (A) -----	190
338. 通过右大腿中 1/3 横断面 (B) Transverse section through the middle third of the right thigh (B) -----	190
339. 通过右大腿远侧 1/3 横断面 (C) Transverse section through the distal third of the right thigh (C) -----	190
340. 膝 (前面观) (1) Knee (anterior view) (1) -----	191
341. 膝 (前面观) (2) Knee (anterior view) (2) -----	191
342. 膝 (外面观) Knee (lateral view) -----	192
343. 膝 (内面观) Knee (medial view)-----	192
344. 腘窝 (后面观) (1) Popliteal fossa (posterior view) (1)-----	193
345. 腘窝 (后面观) (2) Popliteal fossa (posterior view) (2)-----	193
346. 小腿浅层的静脉和神经 (后外侧面观) Veins and nerves of the superficial layer of the leg (posterolateral view) ---	194
347. 小腿浅层的静脉和神经 (内侧面观) Veins and nerves of the superficial layer of the leg (medial view) -----	194
348. 小腿的肌肉和神经 (前面观) (1) Muscles and nerves of the leg (anterior view) (1)-----	195
349. 小腿的肌肉、血管和神经 (前面观) (2) Muscles, blood vessels and nerves of the leg (anterior view) (2) -----	195
350. 小腿的肌肉、血管和神经 (后面观) (1) Muscles, blood vessels and nerves of the leg (posterior view) (1)-----	196
351. 小腿的肌肉、血管和神经 (后面观) (2) Muscles, blood vessels and nerves of the leg (posterior view) (2)-----	196
352. 小腿的肌肉、血管和神经 (后面观) (3) Muscles, blood vessels and nerves of the leg (posterior view) (3)-----	197
353. 小腿的肌肉、血管和神经 (后面观) (4) Muscles, blood vessels and nerves of the leg (posterior view) (4)-----	197
354. 通过右小腿近侧 1/3 横断面 (A) Transverse section through the proximal third of the right leg (A)-----	198
355. 通过右小腿中 1/3 横断面 (B) Transverse section through the middle third of the right leg (B)-----	198
356. 通过右小腿远侧 1/3 横断面 (C) Transverse section through the distal third of the right leg (C) -----	198
357. 足背浅层的静脉和神经 Veins and nerves of the superficial layer of the dorsum of the foot -----	199
358. 足背的肌肉、血管和神经 (1) Muscles, blood vessels and nerves of the dorsum of the foot (1)-----	200
359. 足背的肌肉、血管和神经 (2) Muscles, blood vessels and nerves of the dorsum of the foot (2)-----	200
360. 足底的肌肉、血管和神经 (1) Muscles, blood vessels and nerves of the sole of the foot (1) -----	201
361. 足底的肌肉、血管和神经 (2) Muscles, blood vessels and nerves of the sole of the foot (2) -----	201
362. 足底的肌肉、血管和神经 (3) Muscles, blood vessels and nerves of the sole of the foot (3) -----	202
363. 足底的肌肉、血管和神经 (4) Muscles, blood vessels and nerves of the sole of the foot (4) -----	202
364. 足的腱鞘 (内面观) Tendinous sheaths of the foot (medial view) -----	203
365. 足的腱鞘 (外面观) Tendinous sheaths of the foot (lateral view)-----	203

THE HEAD

头 部





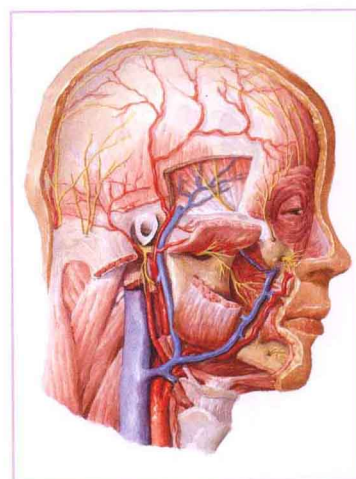

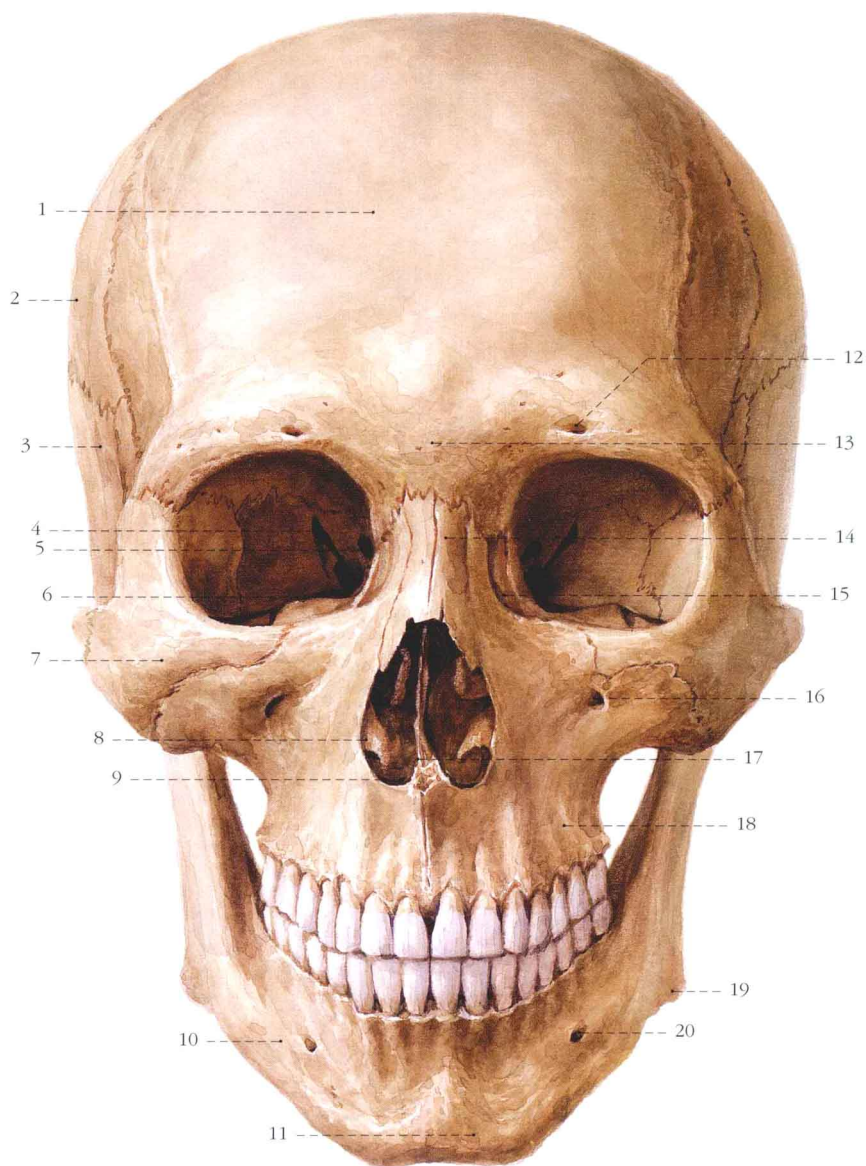

1. 颅 (前面观)
The skull (anterior view)

- | | | |
|-----------------------------|---|--------------------------------|
| 1. 额骨 Frontal bone | 8. 下鼻甲 Inf. nasal concha | 15. 泪囊窝 Fossa for lacrimal sac |
| 2. 顶骨 Parietal bone | 9. 梨状孔 Piriform aperture | 16. 眶下孔 Infraorbital foramen |
| 3. 颞骨 Temporal bone | 10. 下颌骨 Mandible | 17. 骨鼻中隔 Bony septum of nose |
| 4. 眶上裂 Sup. orbital fissure | 11. 颏隆凸 Mental protuberance | 18. 上颌骨 Maxilla |
| 5. 视神经管 Optic canal | 12. 眶上孔 (切迹) Supraorbital foramen (notch) | 19. 下颌角 Angle of mandible |
| 6. 眶下裂 Inf. orbital fissure | 13. 眉间 Glabella | 20. 颏孔 Mental foramen |
| 7. 颧骨 Zygomatic bone | 14. 鼻骨 Nasal bone | |