

ATLAS ANATOMIAE III.

人体解剖图谱 第三卷

INDEX

SYSTEMA NERVORUM CENTRALE	5
SYSTEMA NERVORUM PERIPHERICUM,	
ARTERIAE ET VENAE	79
SYSTEMA LYMPHATICUM	183
ORGANA SENSUUM	201
REGISTER	245

ATLAS ANATOMIAE III.

人体解剖图谱 第三卷

ATLAS ANATOMIAE CORPORIS HUMANI

COMPOSUERUNT

Dr. med. FRANCISCUS KISS
professor publicus ordinarius universitatis
Budapest

Dr. med. IOHANNES SZENTÁGOTHAÏ
professor publicus ordinarius universitatis
Pécs

ADIUVANTE

Dr. med. ST. MUNKÁCSI

TOMUS III.

SYSTEMA NERVORUM · SYSTEMA VASORUM
SYSTEMA LYMPHATICUM · ORGANA SENSUUM

EDITIO SEXTA

AEDES ACADEMIAE SCIENTIARUM HUNGARICAE—AEDES MEDICINAE POPULARIS
BUDAPESTINI — PEKIN 1959

人 体 解 剖 圖 譜

(第 五 版)

原 著 者

吉 司 教 授

(布达佩斯大学解剖学研究所主任)

森塔戈泰 教 授

(裴峙大学解剖学研究所主任)

第 三 卷

神 經 系, 脈 管, 淋 巴 管, 感 官

匈牙利科学院出版社 布达佩斯

人民衛生出版社 北 京

Typos delineaverunt:

BEZZEGH ZOLTÁN

HAJNAL LÁSZLÓ

† KÖVÉR DEZSŐ

Dr. MÁRTONNÉ ZÁGONY IRÉN

© Dr. Kiss Ferenc, Dr. Szentágothai János, 1959

SYSTEMA NERVORUM CENTRALE



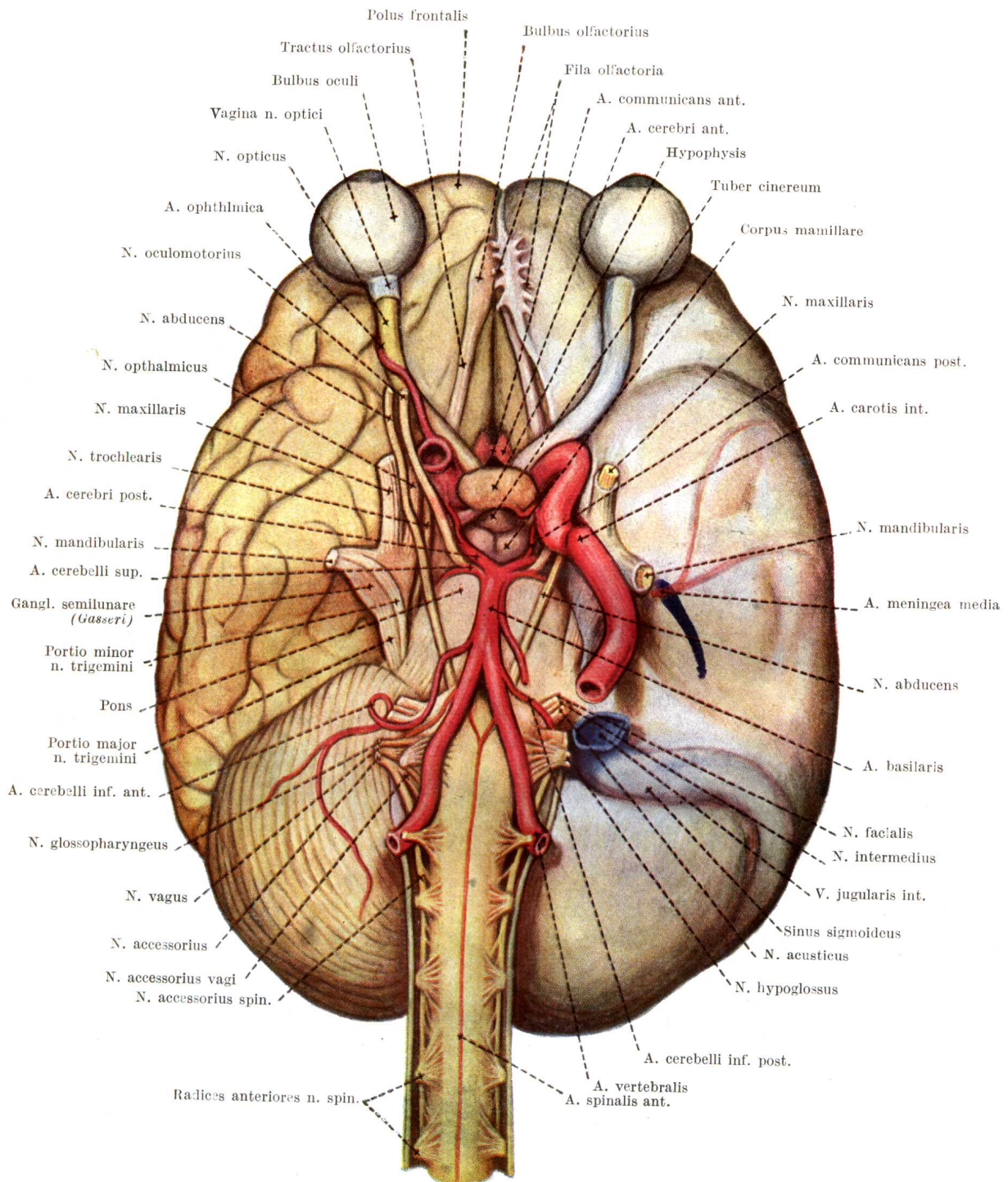

Fig. 1. FACIES BASILARIS CEREBRI

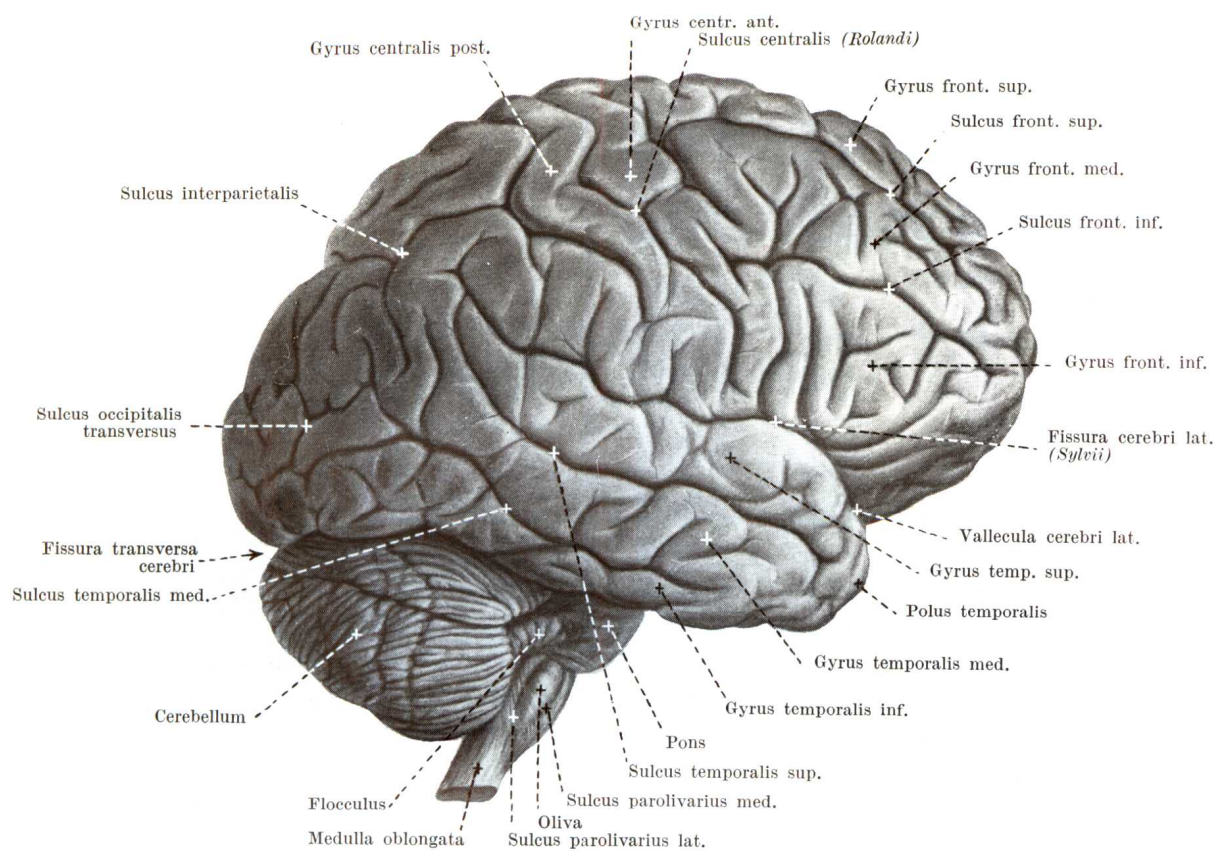

Fig. 2. ENCEPHALON

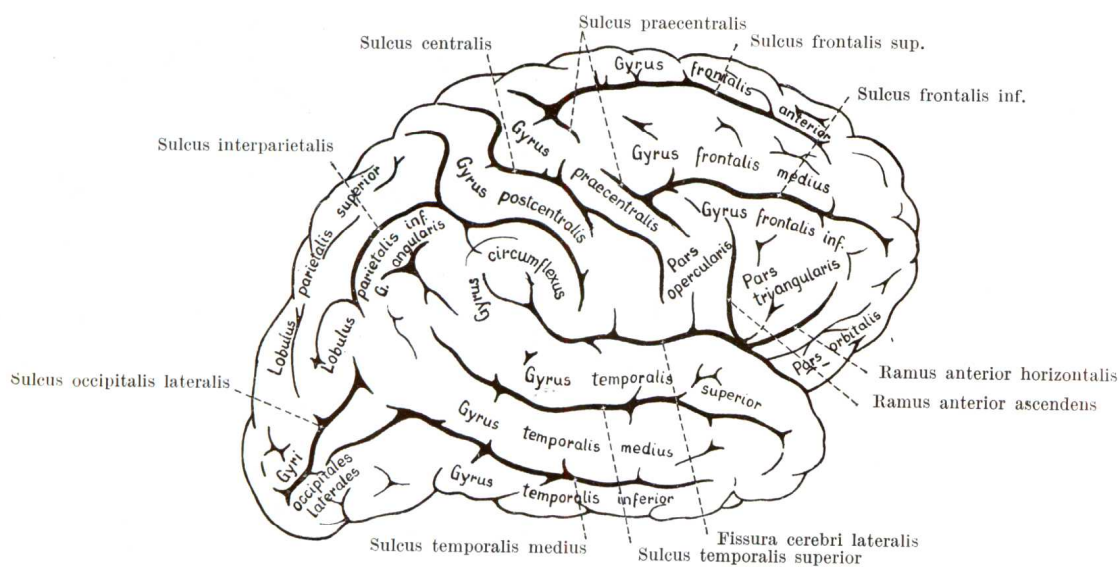

Fig. 3. SULCI ET GYRI CEREBRI

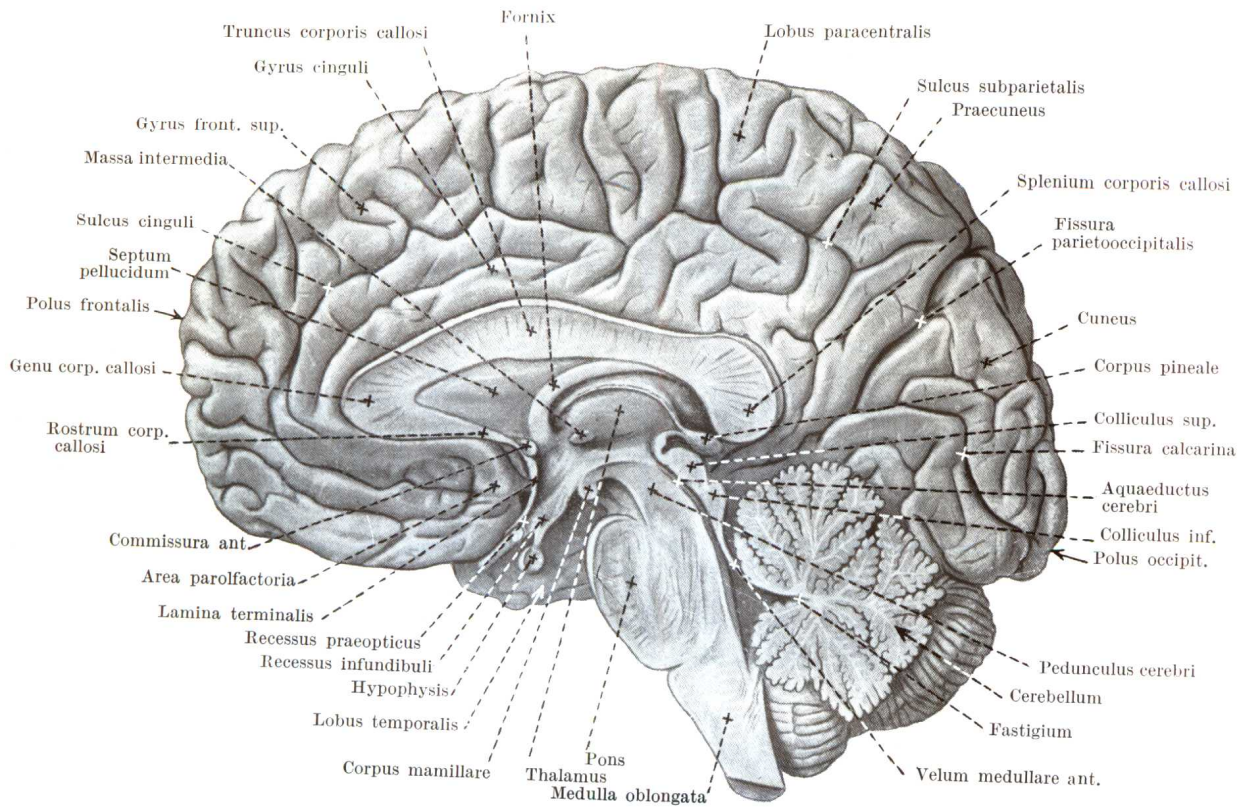

Fig. 4. SECTIO SAGITTALIS ENCEPHALI

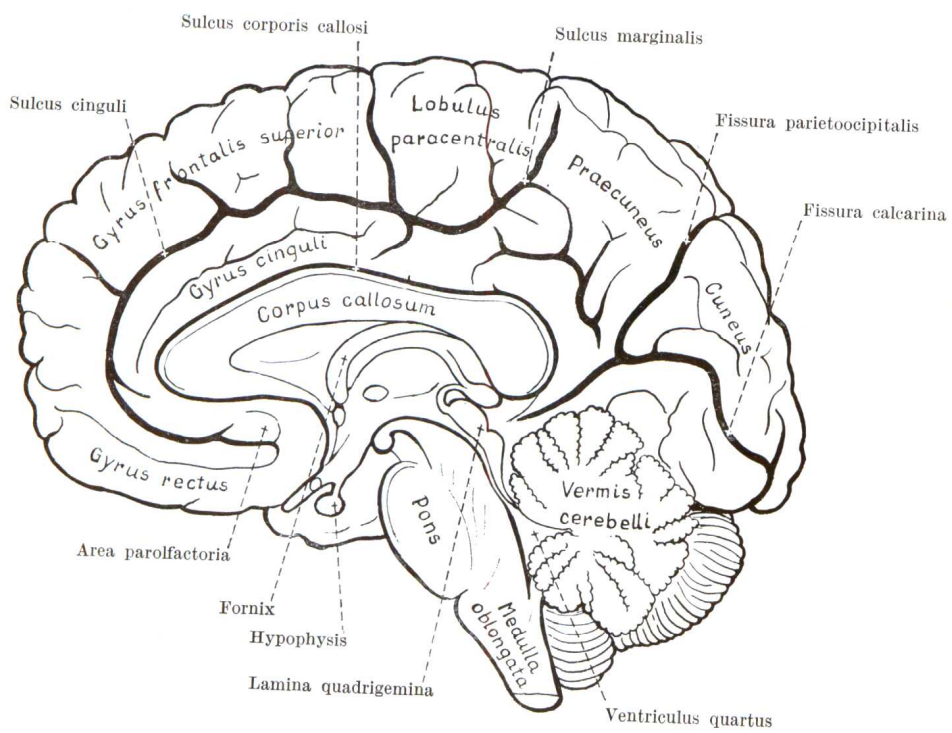

Fig. 5. SULCI ET GYRI CEREBRI

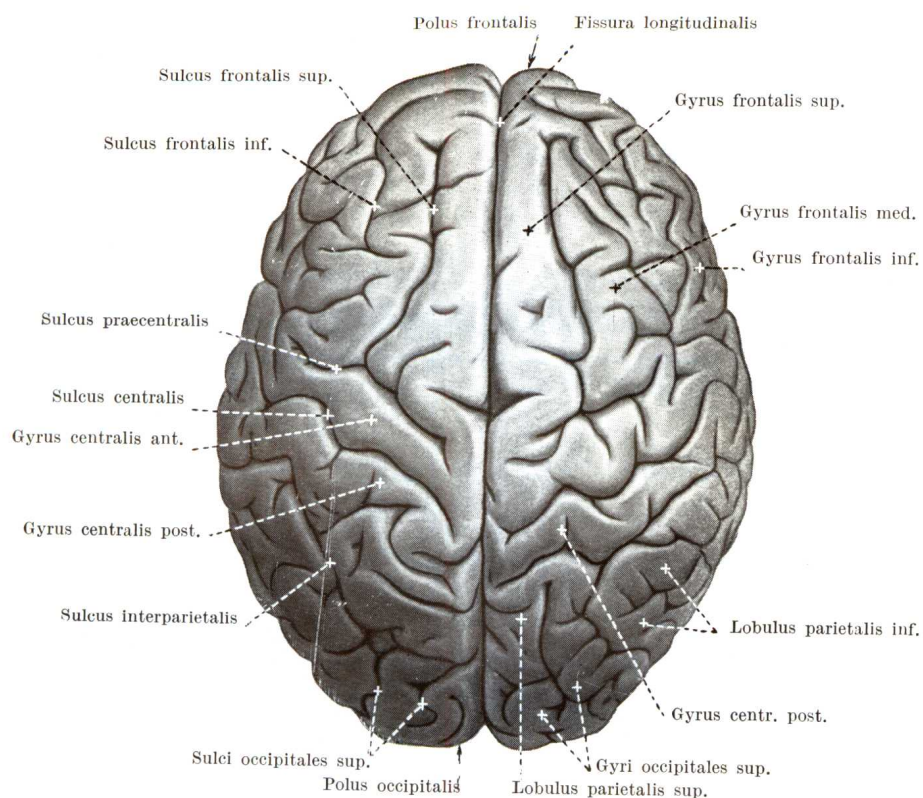

Fig. 6. FACIES CONVEXA CEREBRI

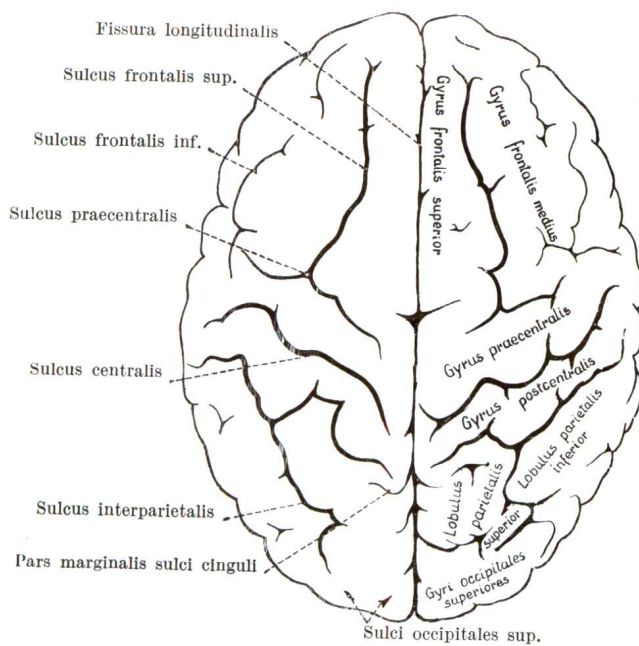

Fig. 7. SULCI ET GYRI CEREBRI

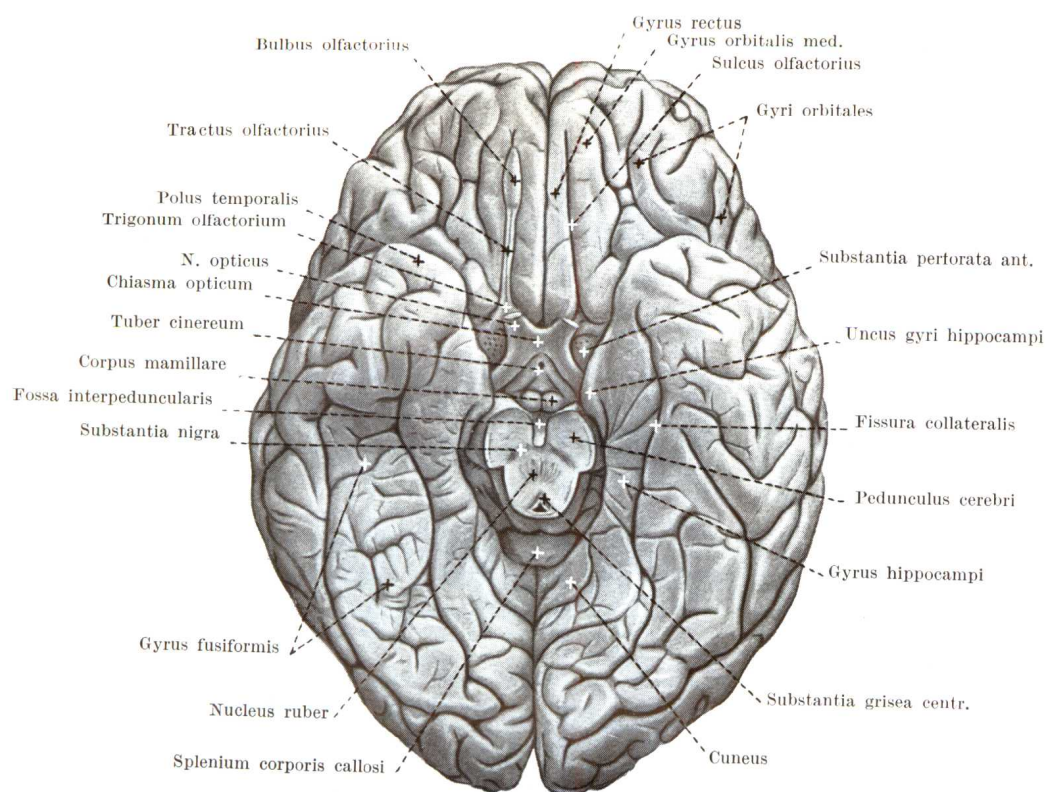

Fig. 8. FACIES BASILARIS CEREBRI

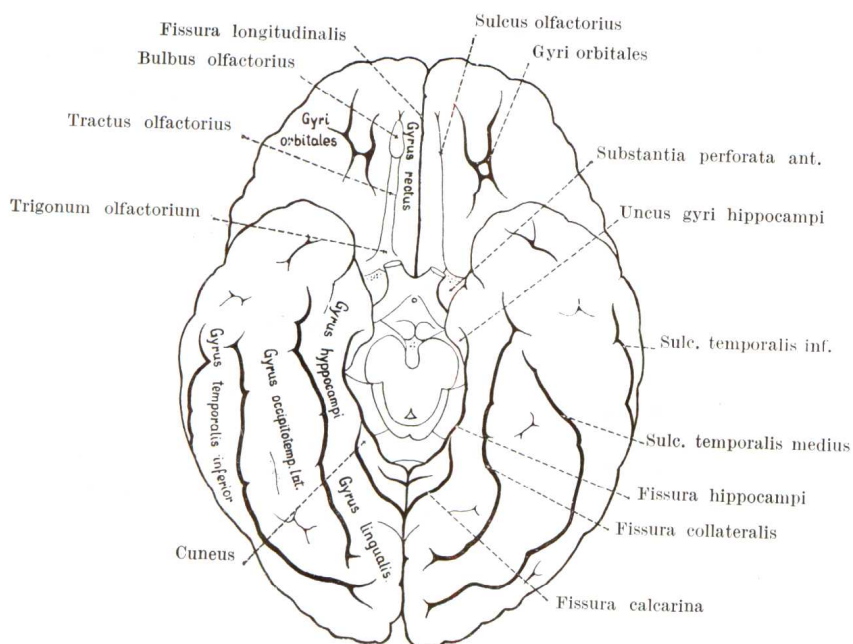

Fig. 9. SULCI ET GYRI CEREBRI

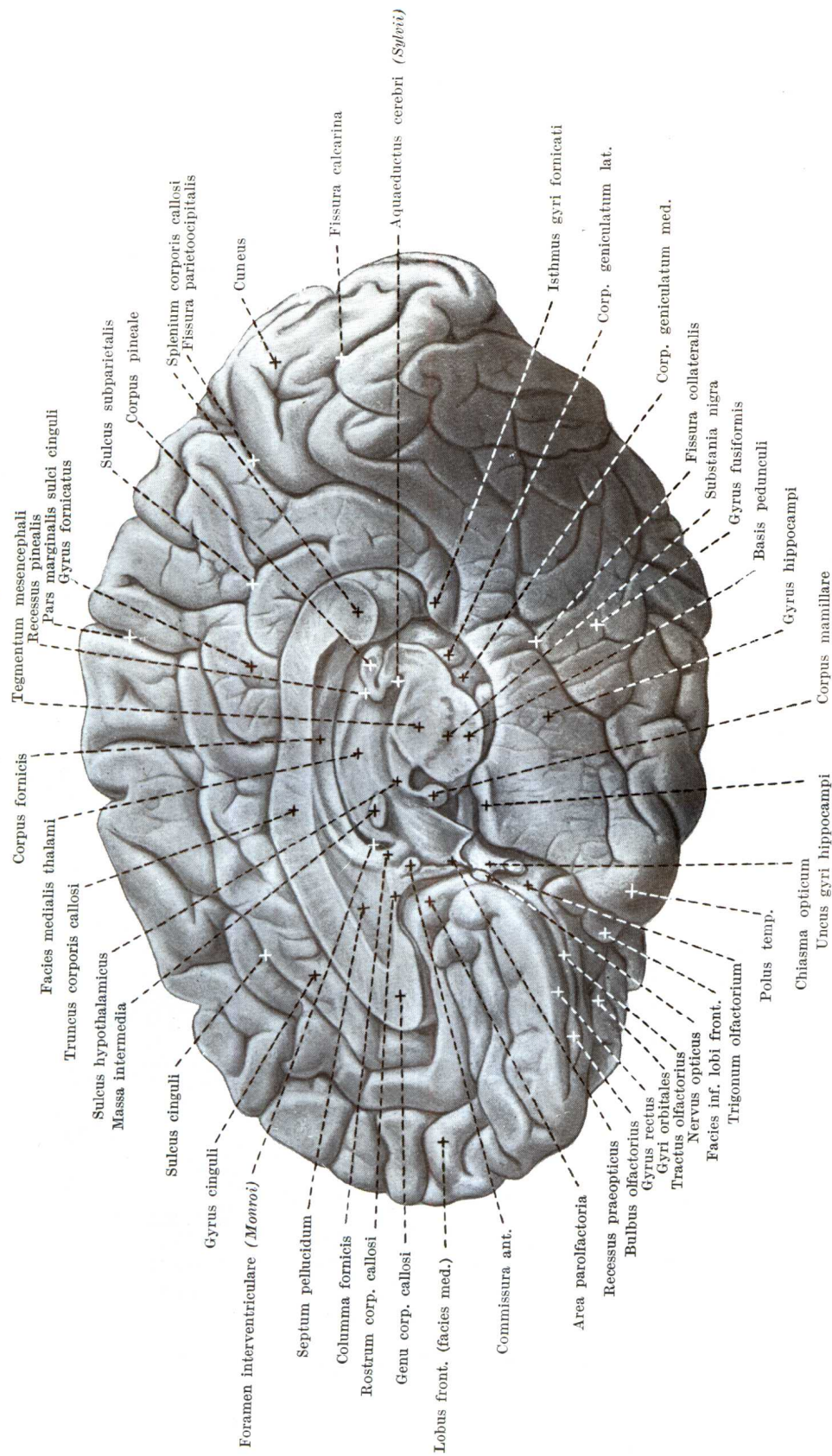

Fig. 10. FACIES MEDIALIS CEREBRI

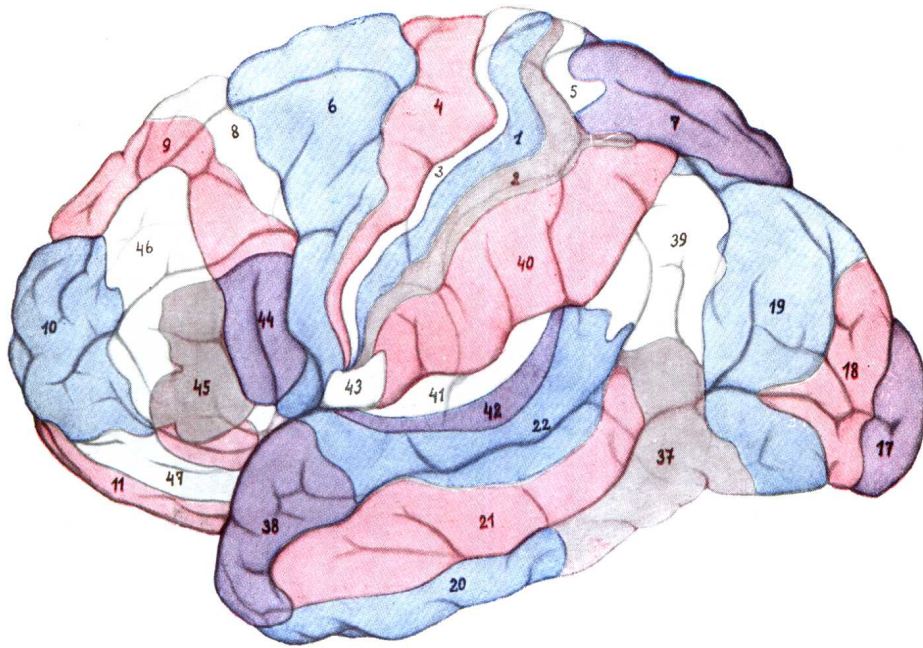

Fig. 11. CYTOARCHITECTONIA CORTICIS CEREБRI AREAE SEC. BRODMANN

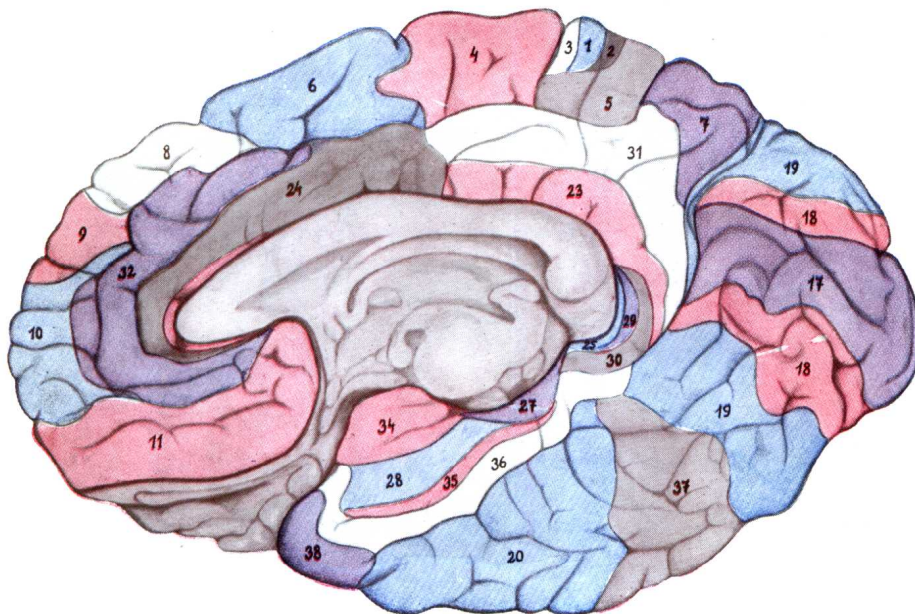

Fig. 12. CYTOARCHITECTONIA CORTICIS CEREБRI AREAE SEC. BRODMANN

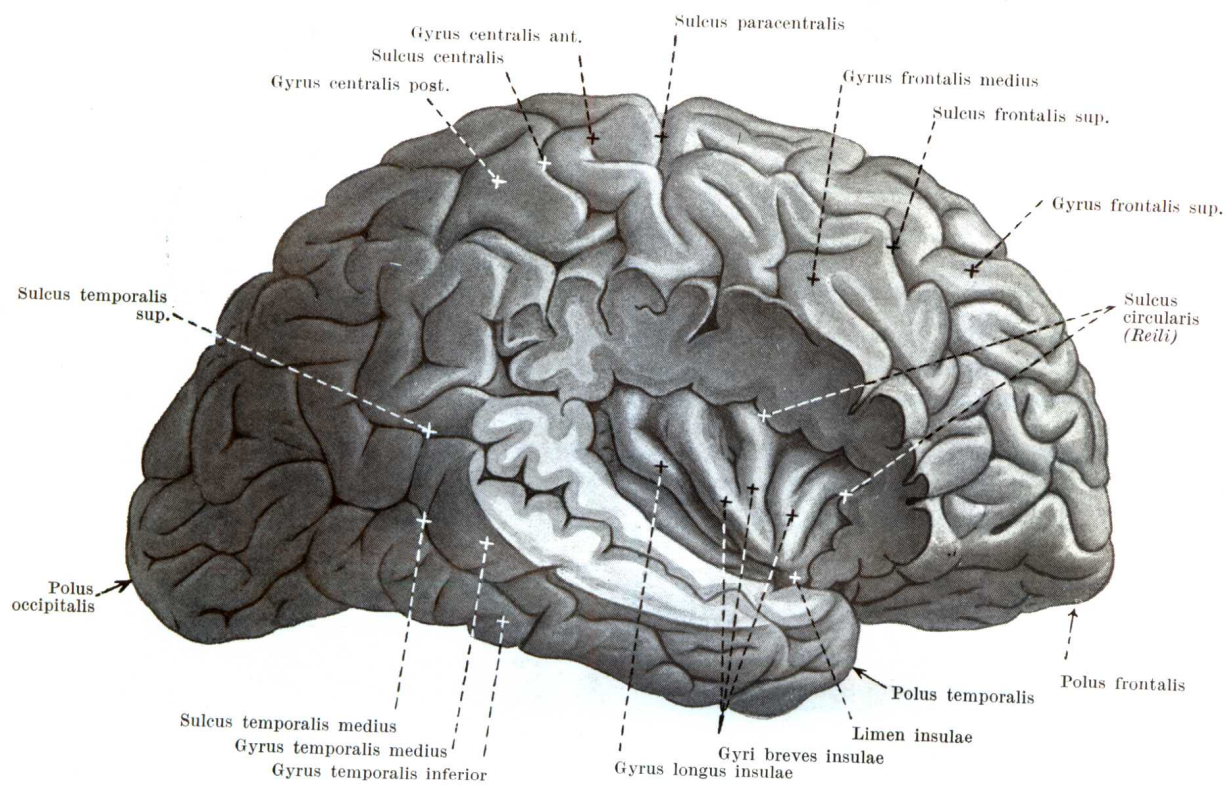

Fig. 13. INSULA REILI