吉 司 森 塔 戈 泰

# 人体解剖圖譜

第 二 卷

內 脏，心





A kiadásért felel:  
az Akadémiai Kiadó igazgatója

✱

Műszaki felelős: Csörgő István

✱

Terjedelem: 26 (A/5) papír ív, 207 ábra

✱

Akadémiai Nyomda, Budapest

Felelős vezető: Bernát György

## INDEX

|                               |     |
|-------------------------------|-----|
| SPLANCHNOLOGIA .....          | 5   |
| APPARATUS DIGESTORIUS .....   | 7   |
| APPARATUS RESPIRATORIUS ..... | 75  |
| APPARATUS UROGENITALIS .....  | 107 |
| GLANDULAE ENDOCRINALES .....  | 153 |
| COR .....                     | 163 |
| REGISTER.....                 | 193 |



ATLAS ANATOMIAE II.

人体解剖图谱 第二卷

# ATLAS ANATOMIAE CORPORIS HUMANI

COMPOSUERUNT

Dr. med. FRANCISCUS KISS  
professor publicus ordinarius universitatis  
B u d a p e s t

Dr. med. IOHANNES SZENTÁGOTHAJ  
professor publicus ordinarius universitatis  
P é c s

ADIUVANTE

Dr. med. ST. MUNKÁCSI

TOMUS II.

SPLANCHNOLOGIA . GLANDULAE ENDOCRINALES . COR

EDITIO SEXTA

AEDES ACADEMIAE SCIENTIARUM HUNGARICAE — AEDES MEDICINAE POPULARIS  
BUDAPESTINI — PEKIN 1959

# 人 体 解 剖 圖 譜

(第 五 版)

原 著 者

吉 司 教 授

(布达佩斯大学解剖学研究所主任)

森塔戈泰 教 授

(裴峙大学解剖学研究所主任)

协 助 者

蒙卡奇 博 士

第 二 卷

内 脏，心

匈牙利科学院出版社——布达佩斯

人民卫生出版社——北 京



Typos delineaverunt :

BEZZEGH ZOLTÁN

† KÖVÉR DEZSŐ

Dr. MÁRTONNÉ ZÁGONY IRÉN

© *Dr. Kiss Ferenc, Dr. Szentágothai János, 1959*



# **SPLANCHNOLOGIA**





**APPARATUS DIGESTORIUS**







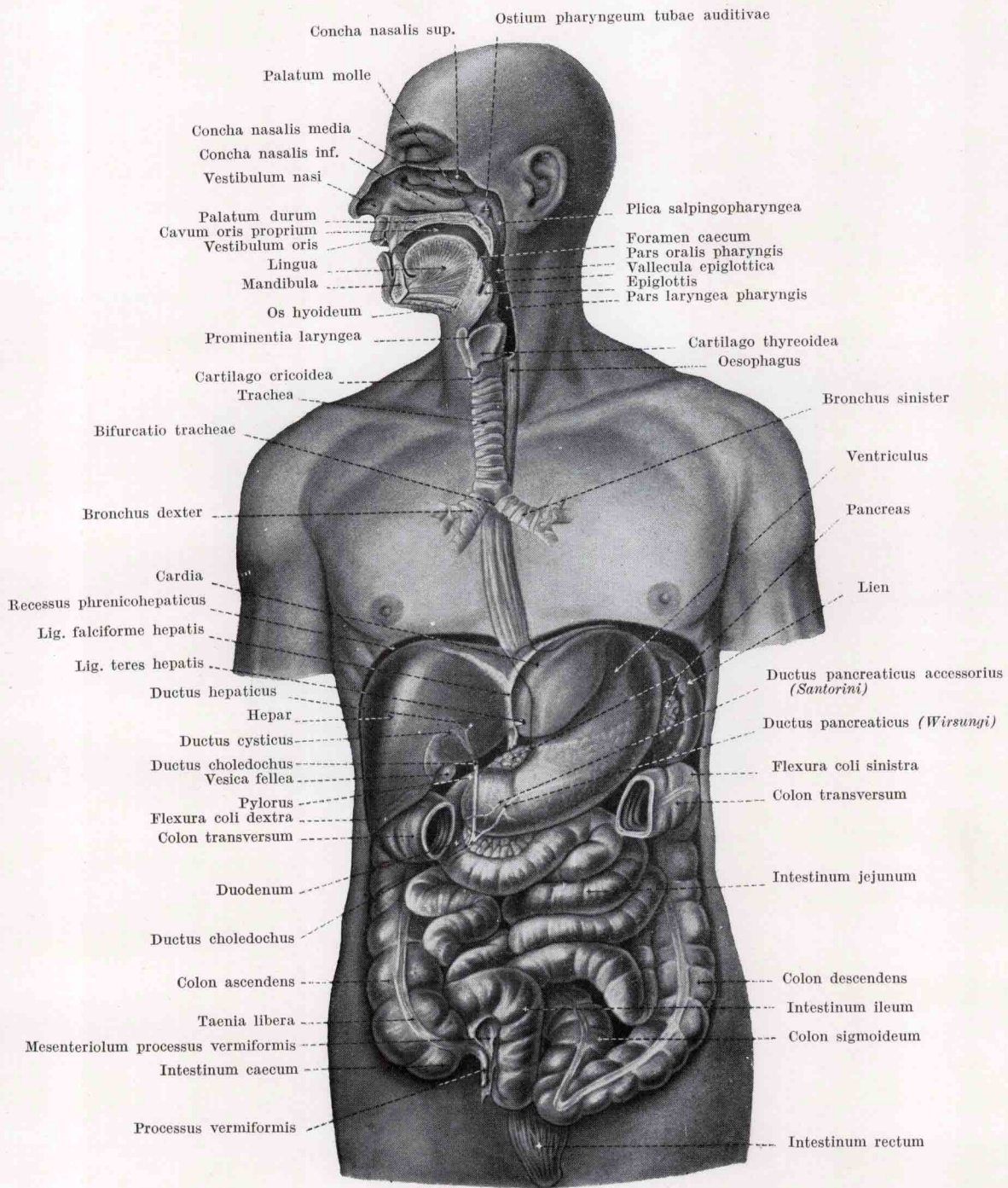

Fig. 1. APPARATUS DIGESTORIUS



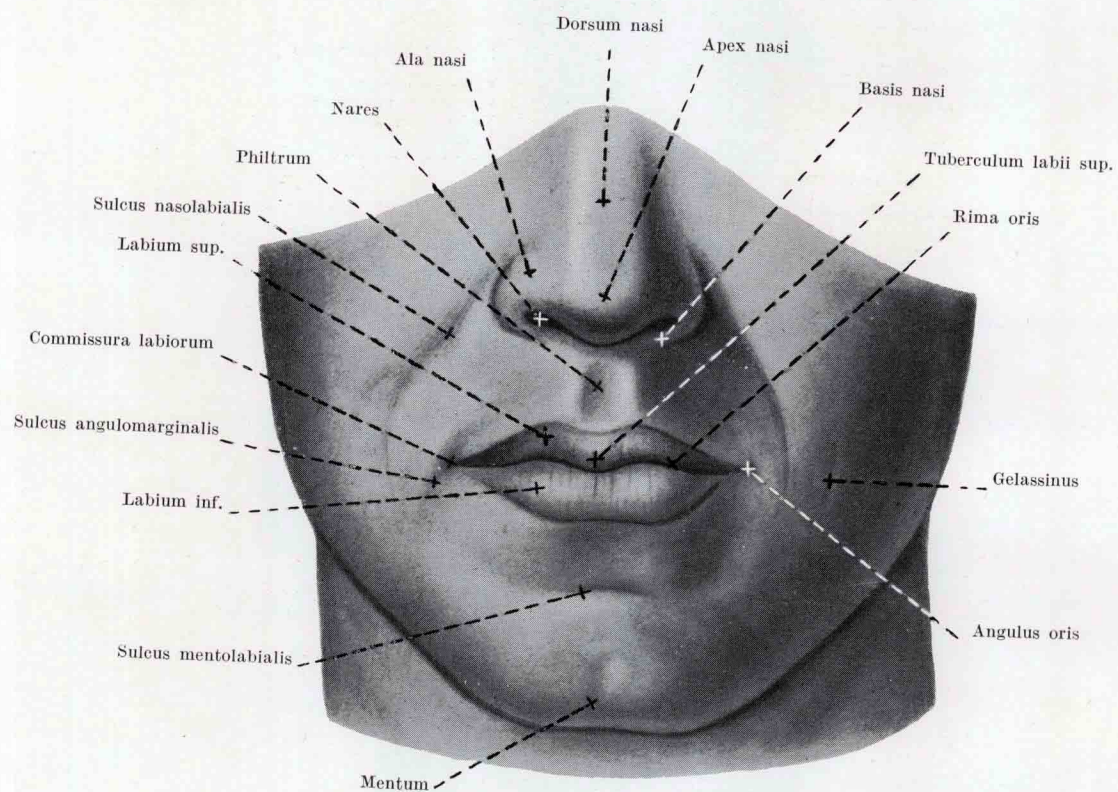

Fig. 2. REGIO ORALIS

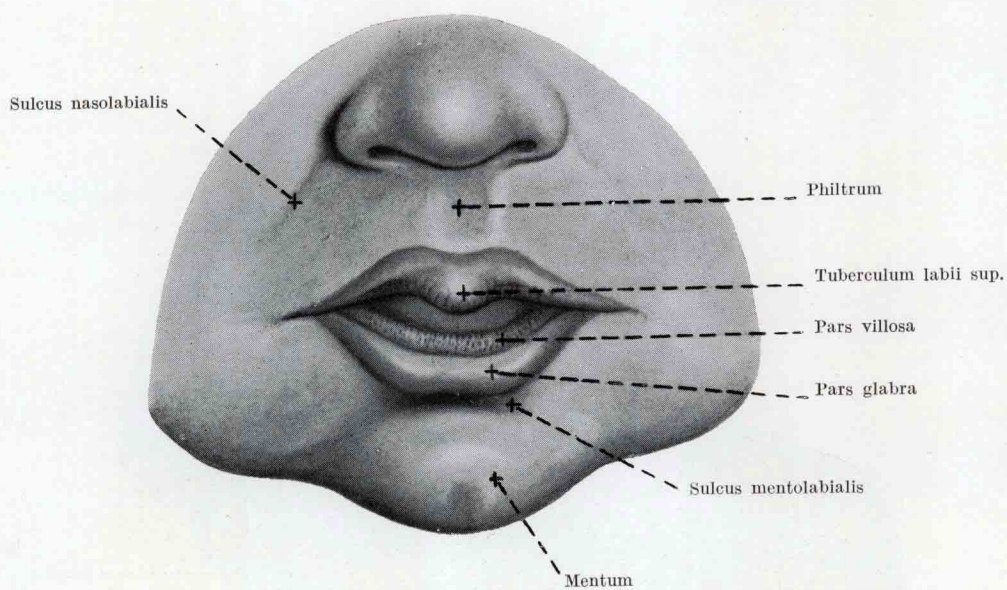

Fig. 3. LABIA NEONATI

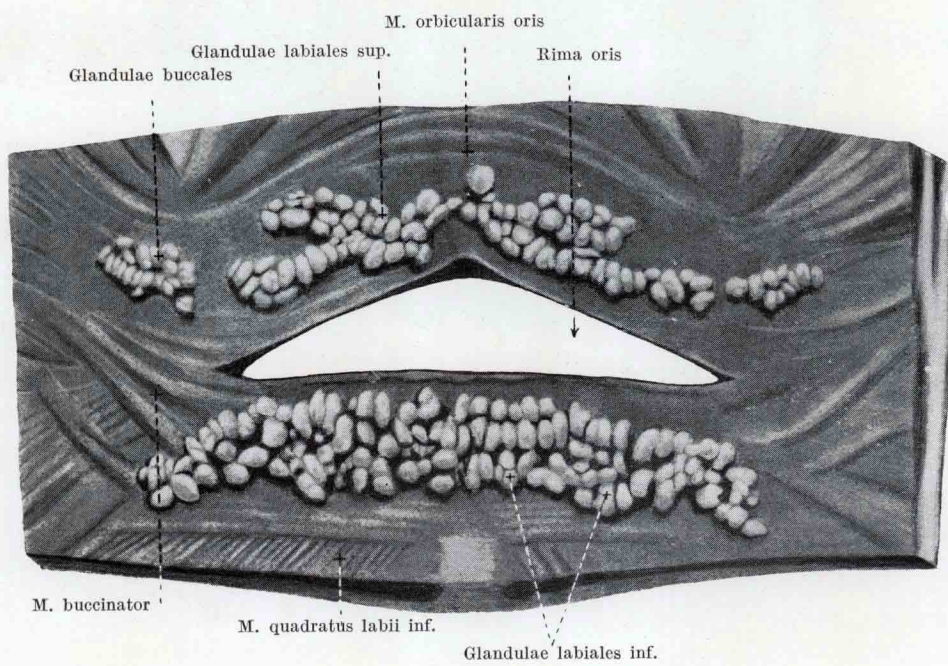

Fig. 4. GLANDULAE LABIALES



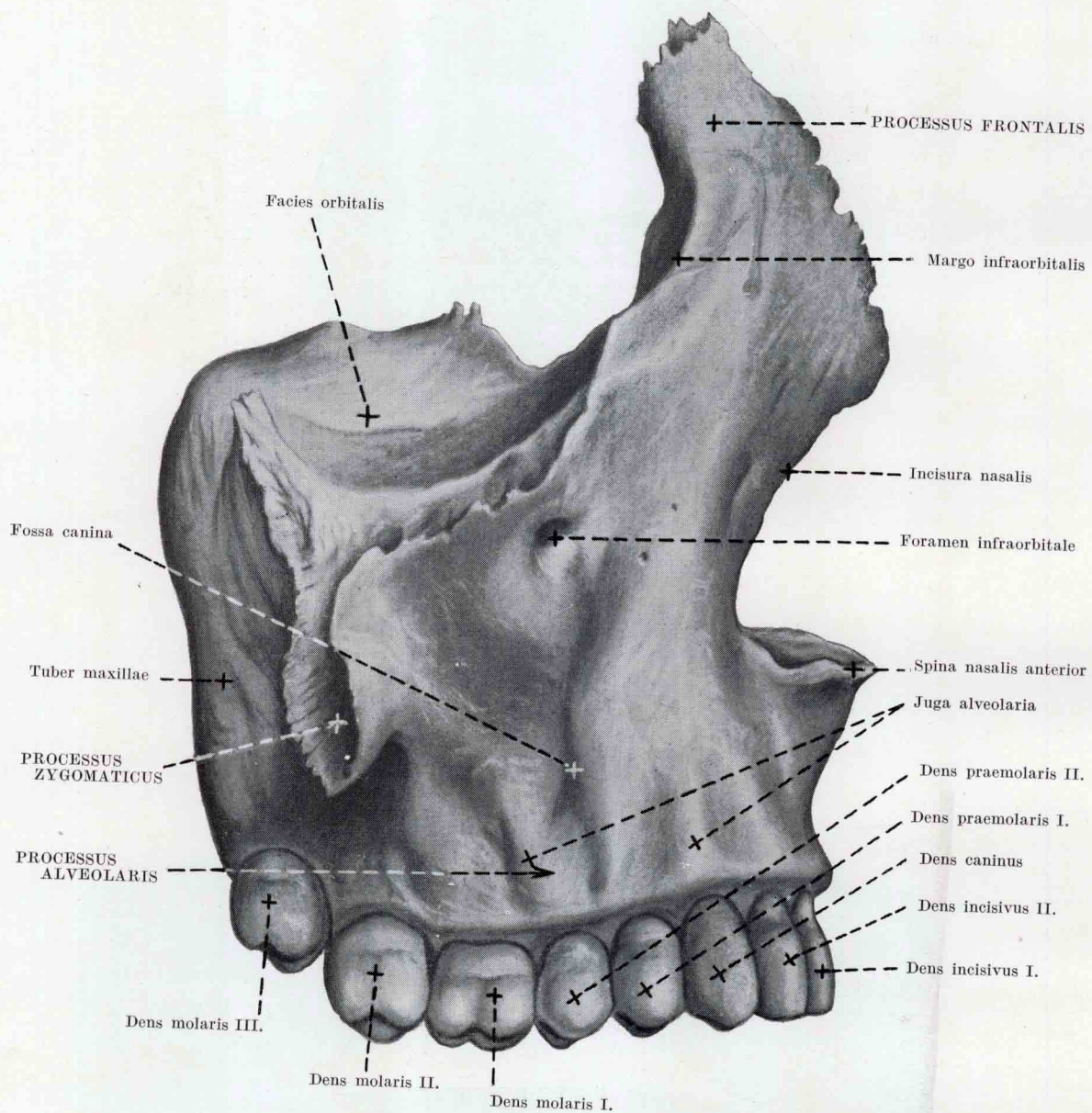

Fig. 5. ARCUS DENTALIS SUPERIOR (LAT. DEXT.)

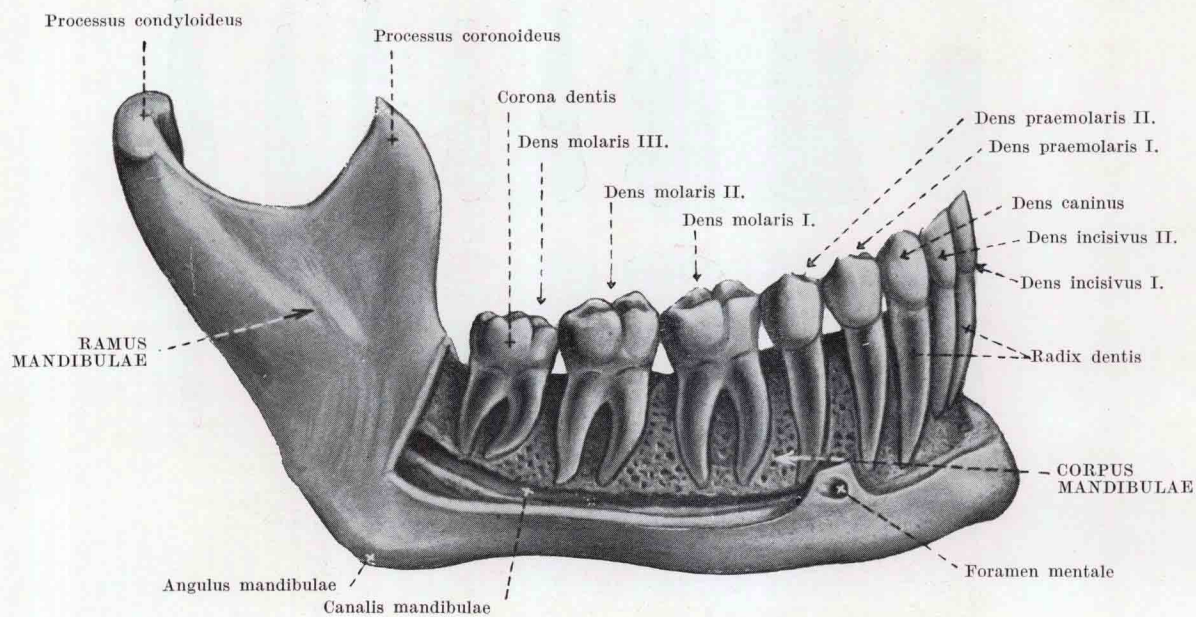

Fig. 6. RADICES DENTIS, ARCUS DENTALIS INFERIOR

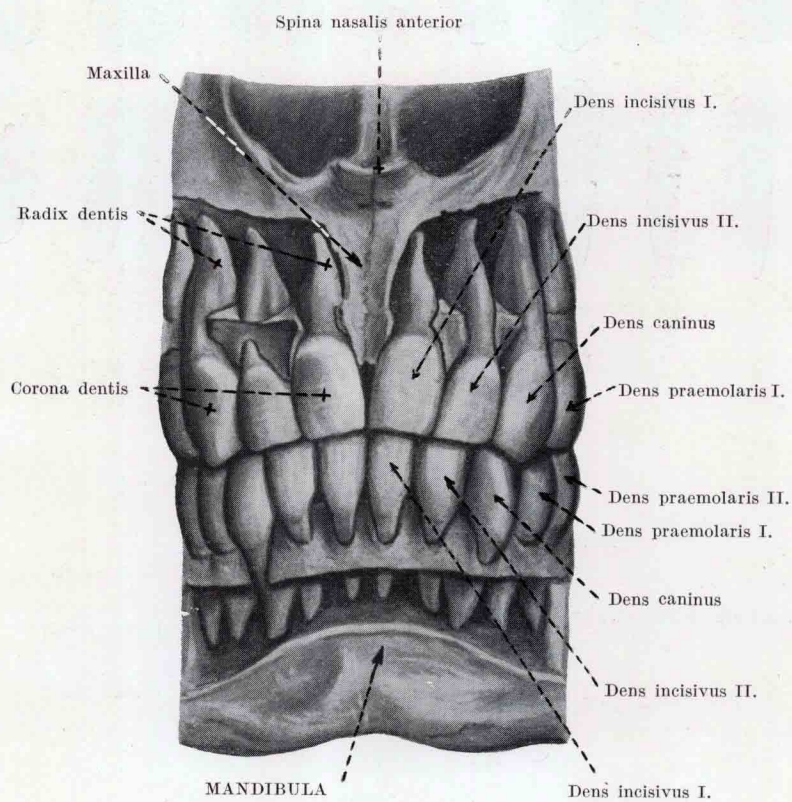

Fig. 7. DENTES



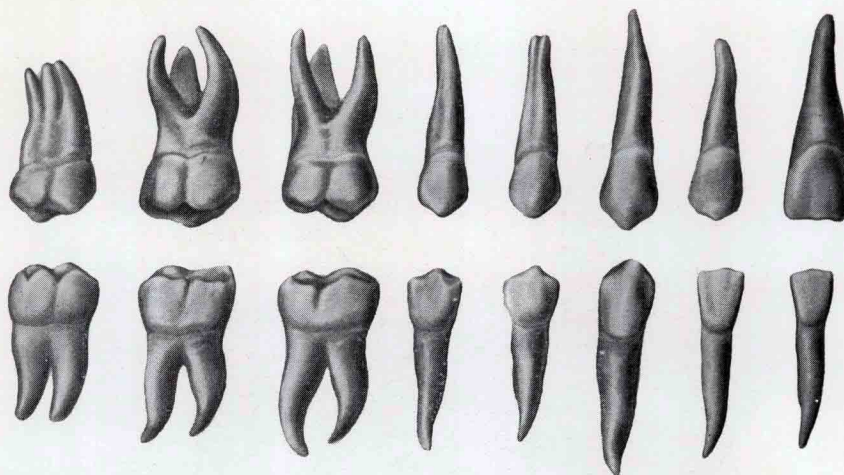

Fig. 8. DENTES, FACIES LABIALIS ET BUCCALIS

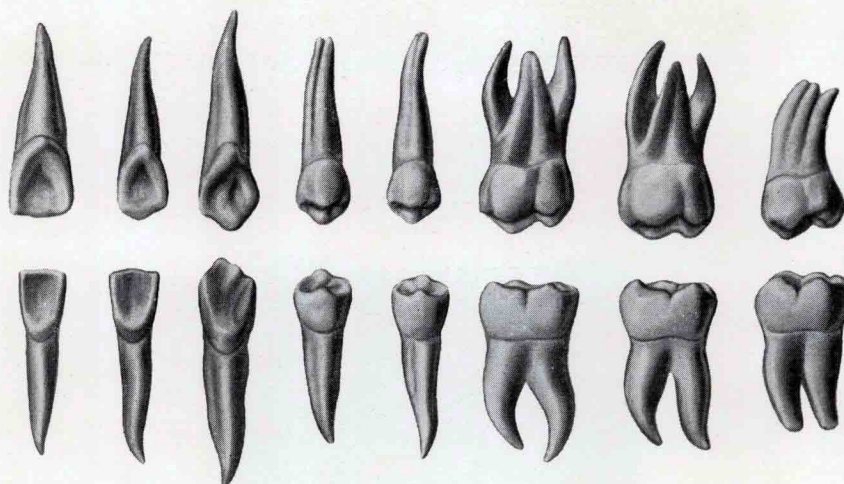

Fig. 9. DENTES, FACIES LINGUALIS

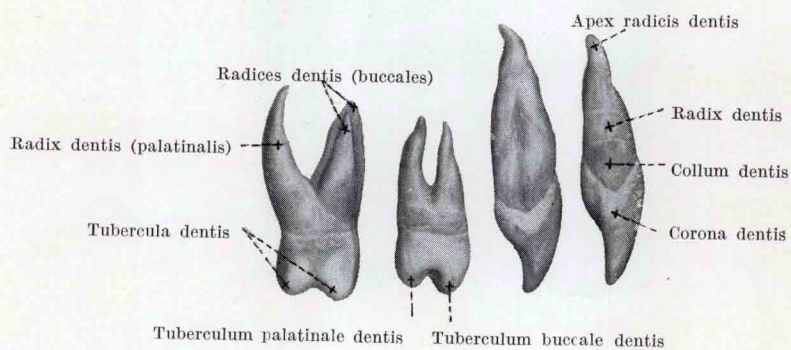

Fig. 10. FACIES CONTACTUS DENTIS INCISIVI, CANINI, PRAEMOLARIS PRIMI ET MOLARIS SUPERIORIS