

临床专科护理.

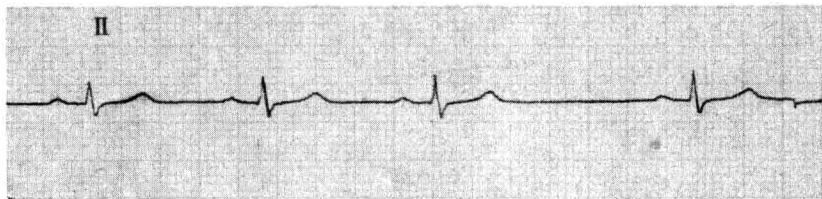

图10 - 1 窦性心律不齐

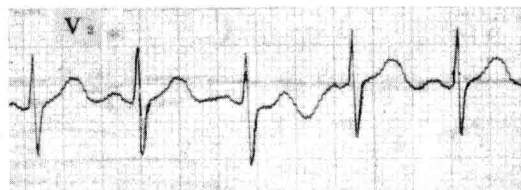

图10 - 2 窦性心动过速

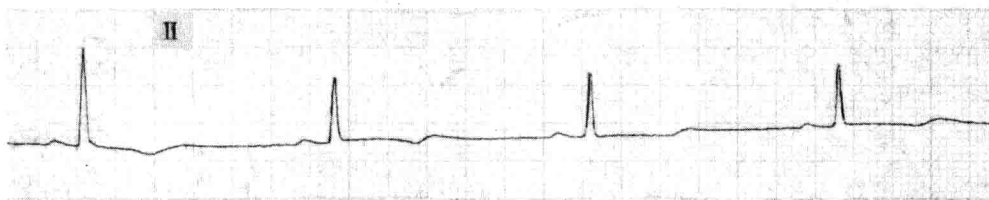

图10 - 3 窦性心动过缓

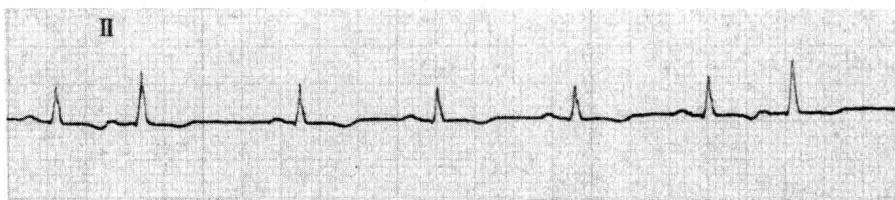

图10 - 4 房性早搏

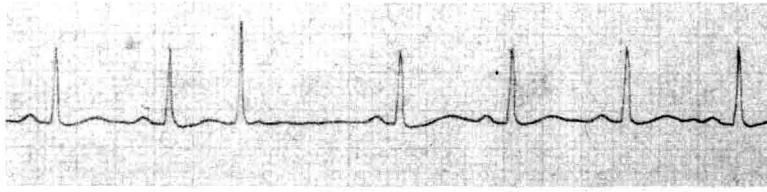

图10 - 5 交界性早搏

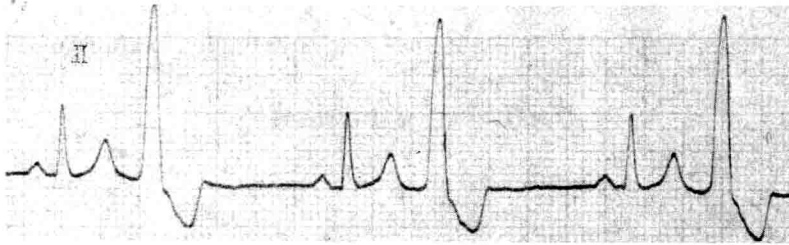

图10 - 6(a)室性早搏呈二联律

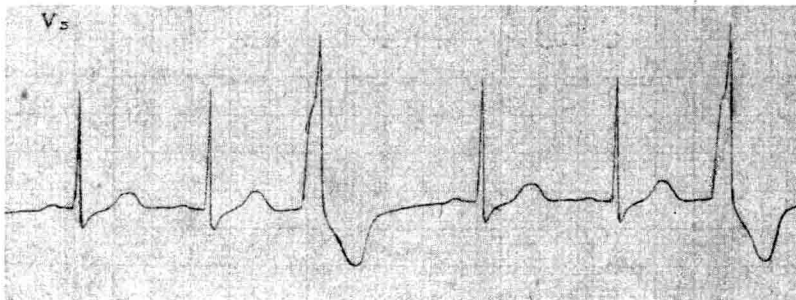

图10 - 6(b)室性早搏呈三联律

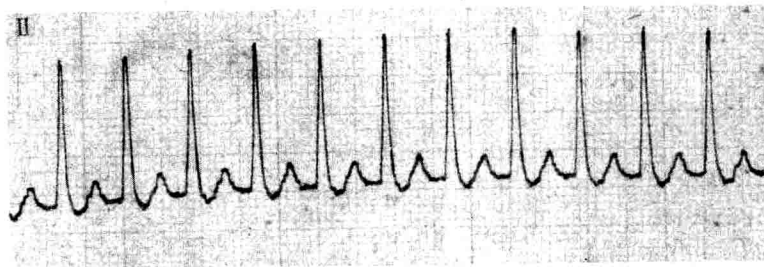

图10 - 7 阵发性室上性心动过速

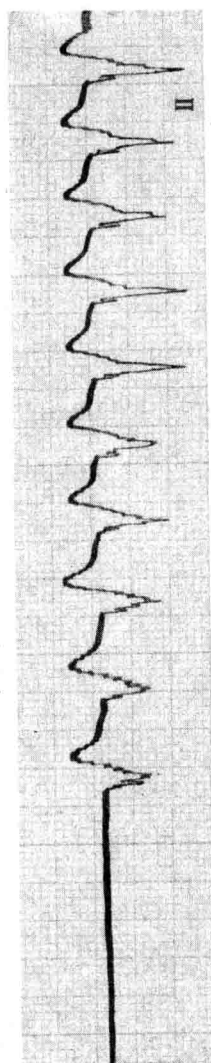

图10 - 8 阵发性室性心动过速

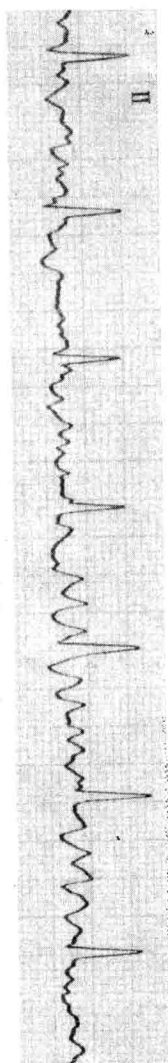

图10 - 9 心房颤动

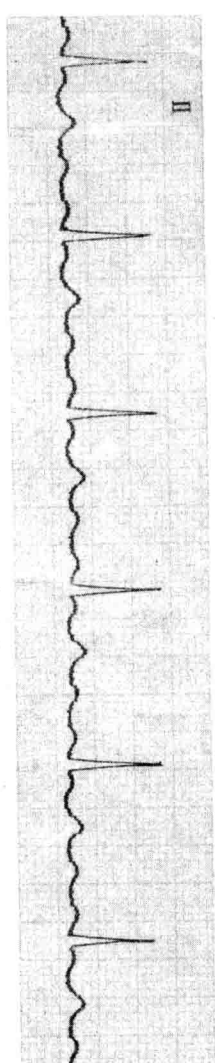

图10 - 10 心房扑动

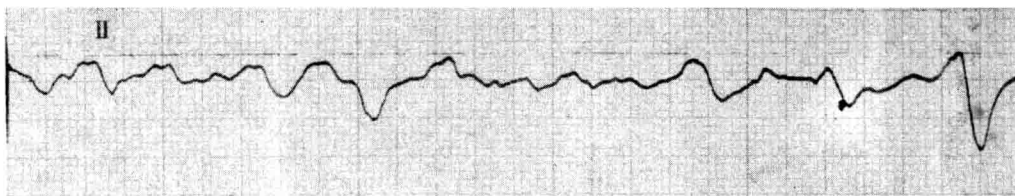

图10 - 11(a)心室颤动

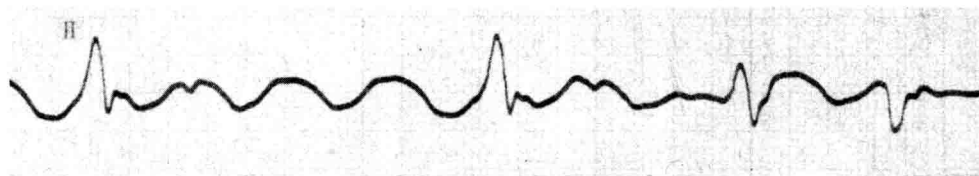

图10 - 11(b)紊乱性室性心律

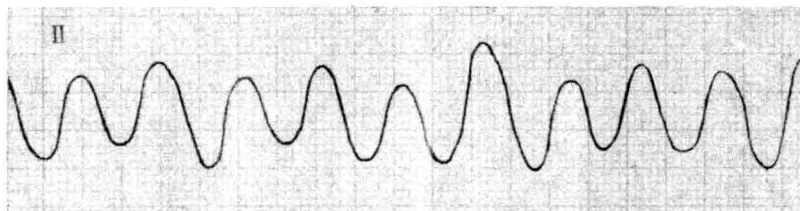

图10 - 11(c)心室扑动

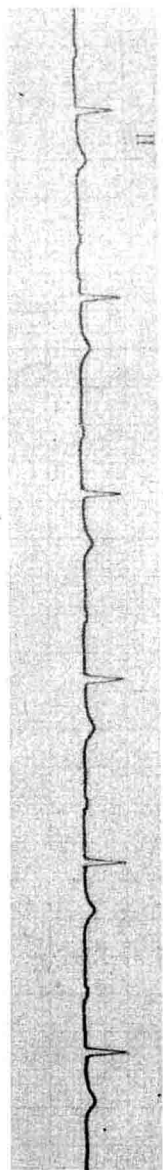

图 10-12 第一度房室传导阻滞

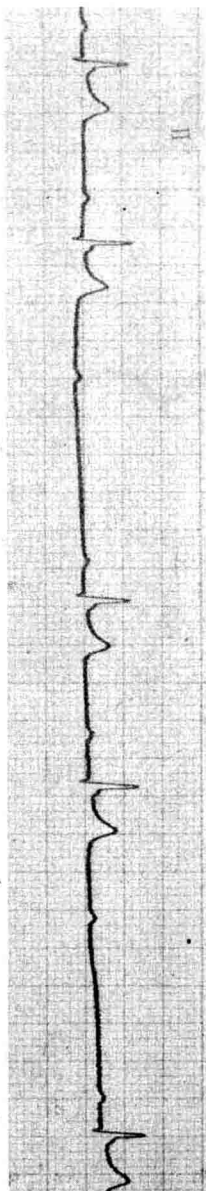

图 10-13(a) 第二度房室传导阻滞莫 I 氏型 (文氏现象)

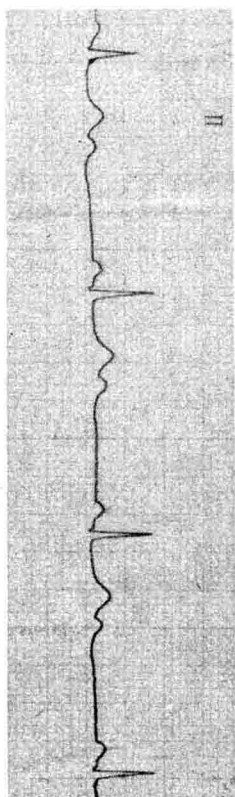

图 10-13(b) 第二度房室传导阻滞莫氏 II 型

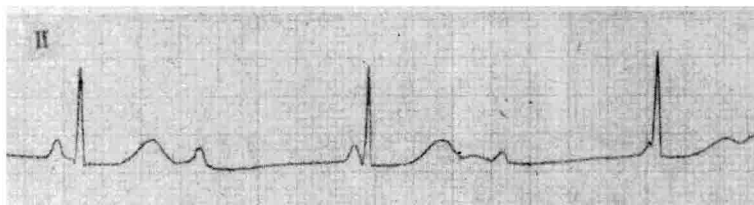

图10-14(a)第三度房室传导阻滞、交界性心律

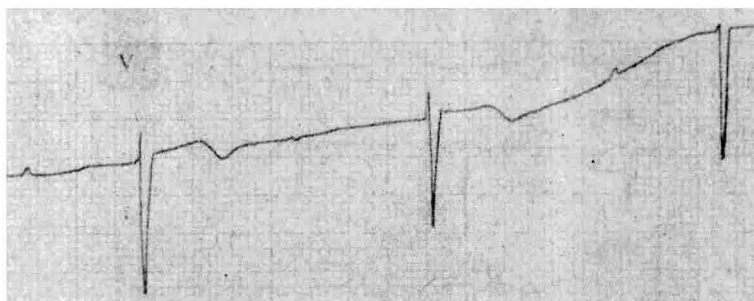

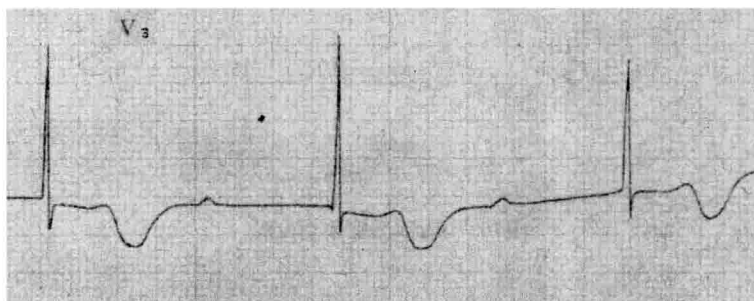

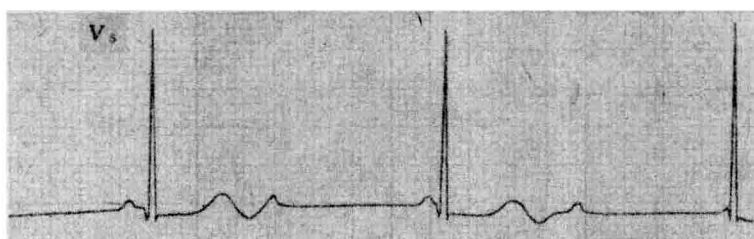

图10-14(b)第三度房室传导阻滞、左心室肥厚及交界性心律

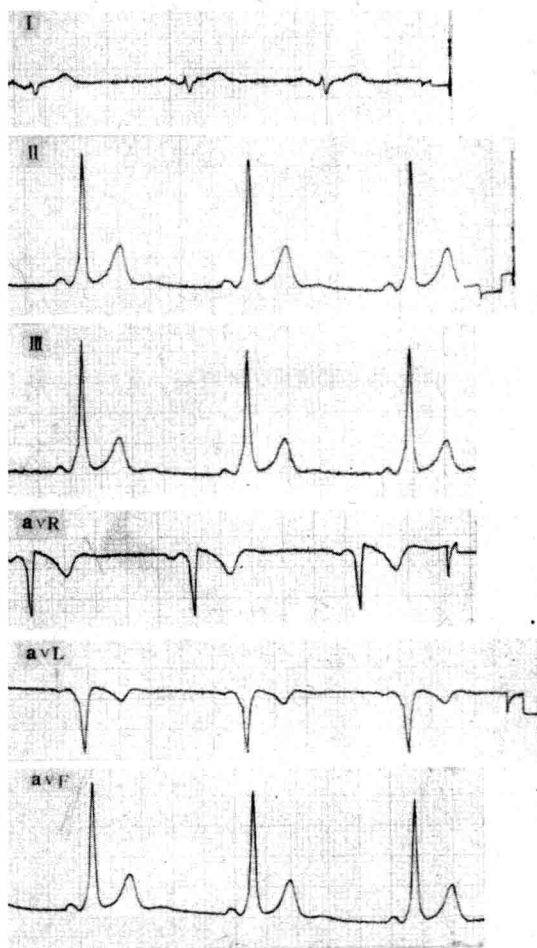

图10-15a 预激症候群A型

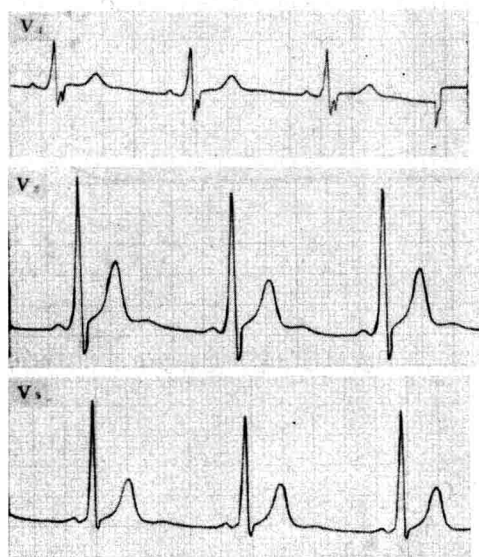

图10-15b 预激症候群A型

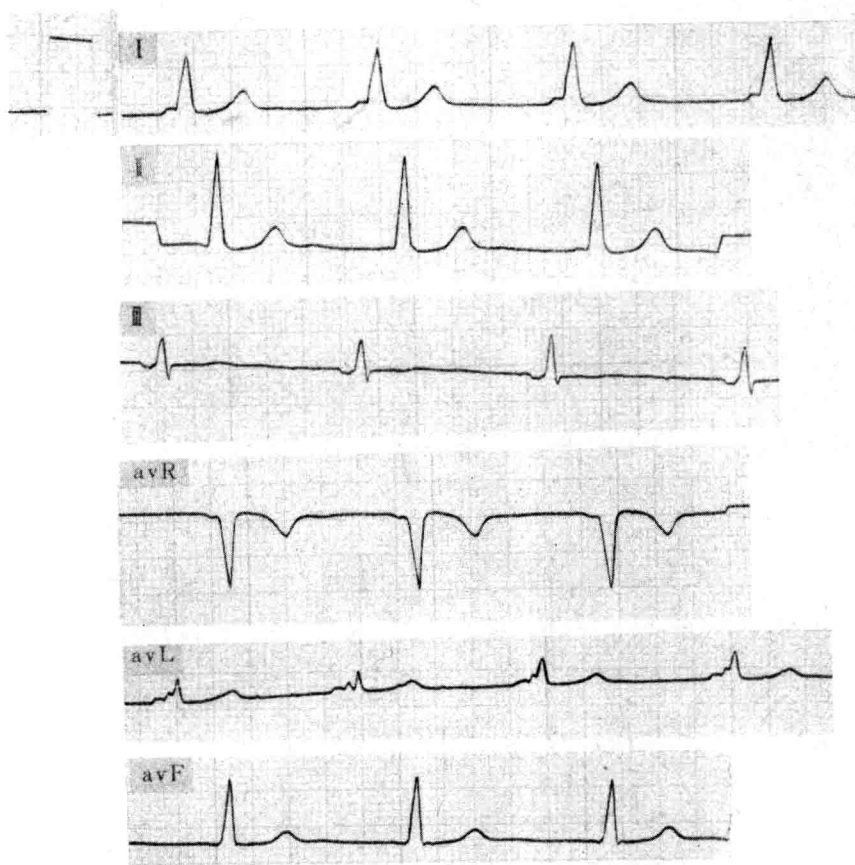

图10 - 16a 预激症候群B型

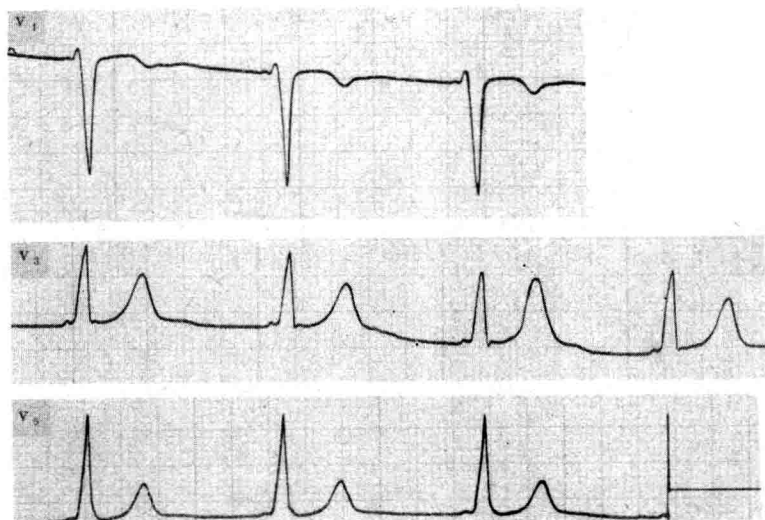

图10 - 16b 预激症候群B型

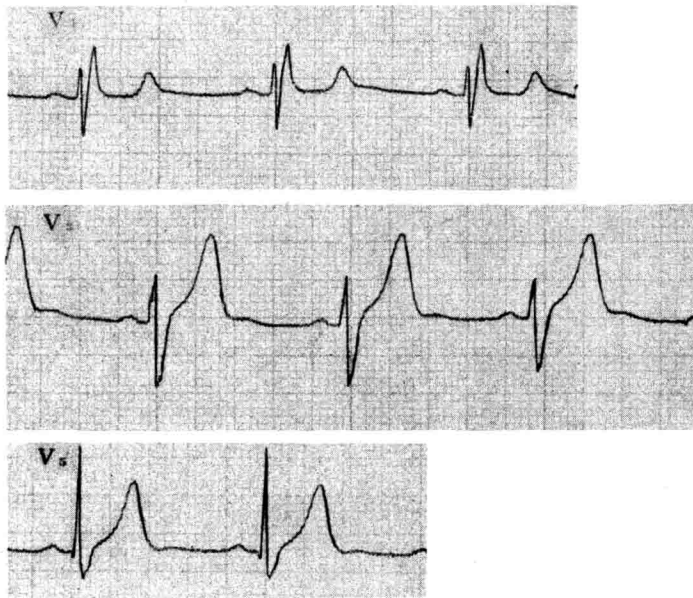

图10 - 17 完全性右束支传导阻滞

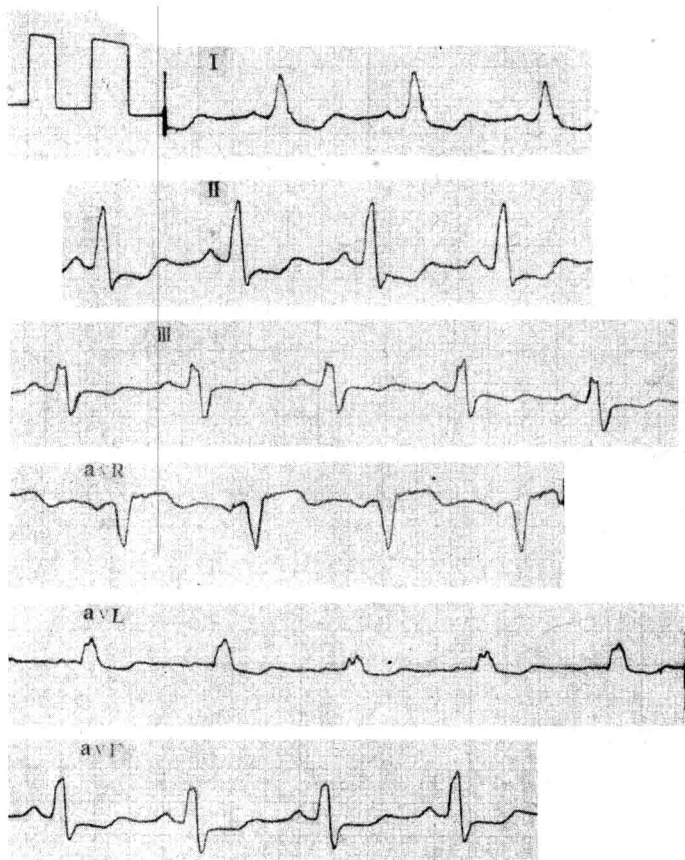

图10-18a左束支传导阻滞

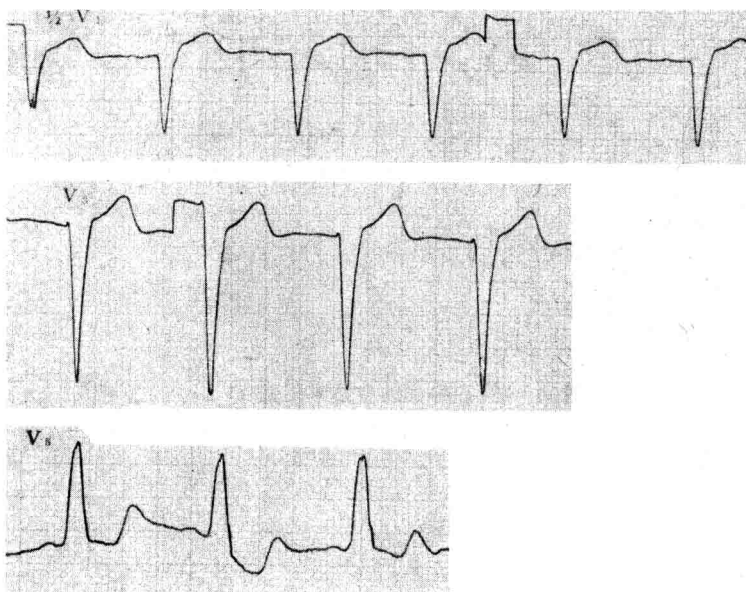

图10-18b左束支传导阻滞

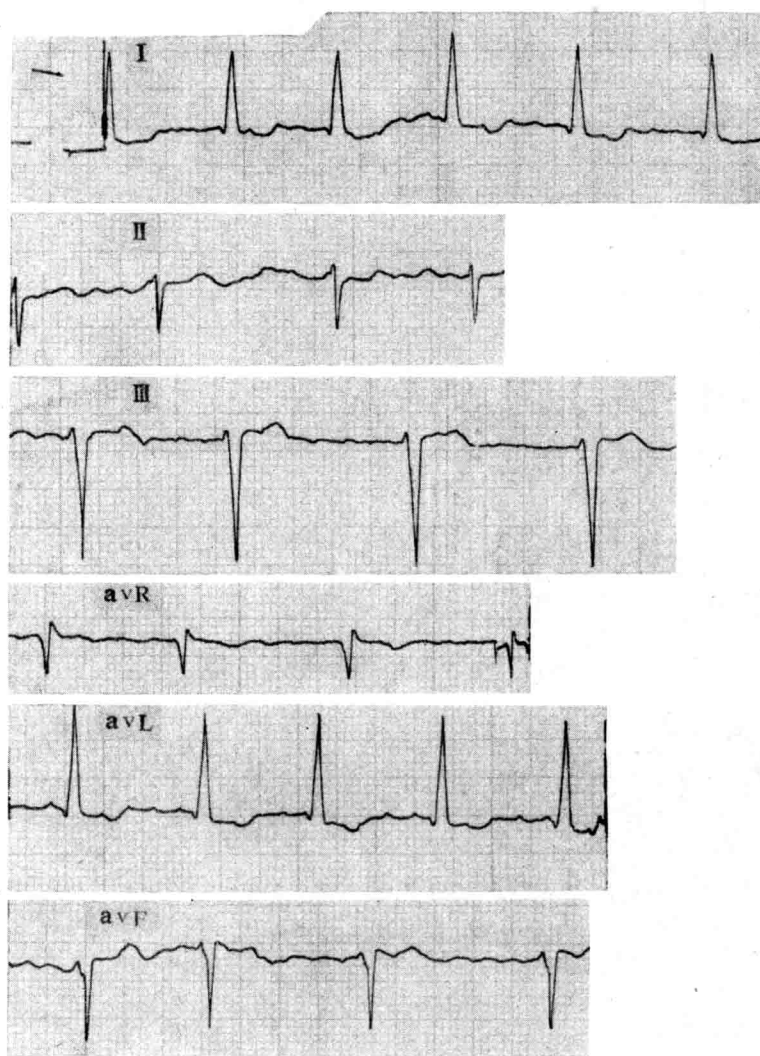

图 10-19a 心房颤动左前半阻滞

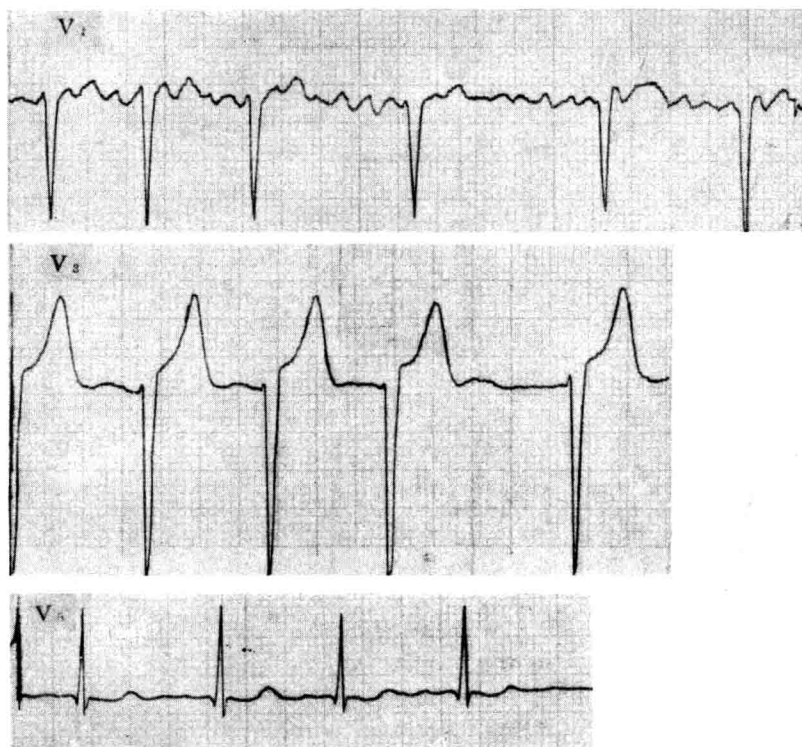

图10 - 19b心房颤动左前半阻滞

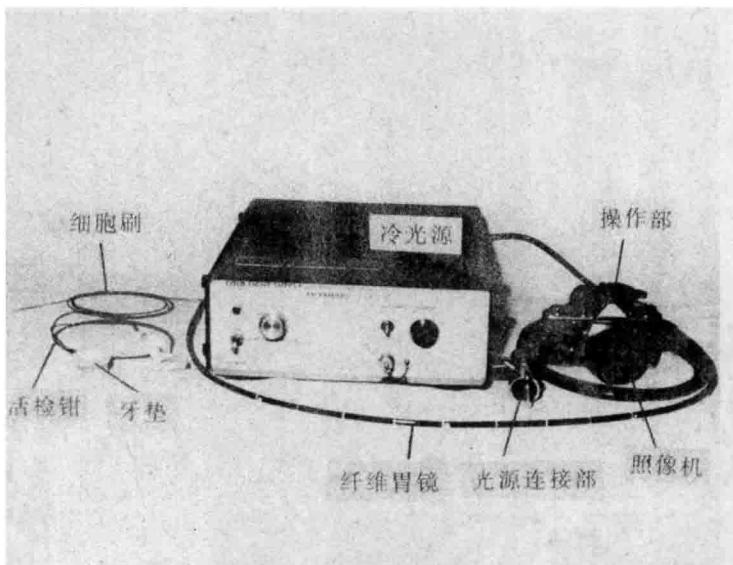

图 24 - 1 一套完整的纤维胃镜

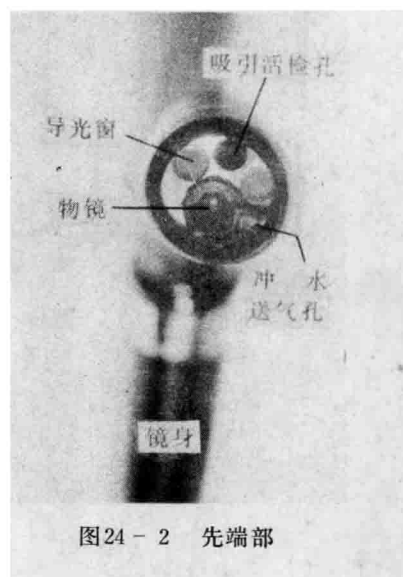

图 24 - 2 先端部

图24 - 3 操作部

图24 - 4 光源连接部 (放大)

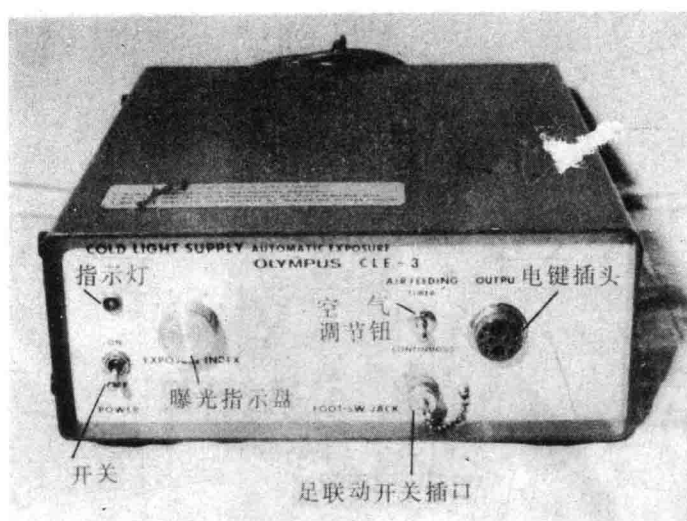

图24-5 冷光源机



图24-6 胃镜贮藏柜