

吉 司 森 塔 戈 泰

人体解剖图谱

第 二 卷

内 脏，心

ATLAS ANATOMIAE II.

人体解剖图谱 第二卷

ATLAS ANATOMIAE CORPORIS HUMANI

COMPOSUERUNT

Dr. med. FRANCISCUS KISS
professor publicus ordinarius universitatis
B u d a p e s t

Dr. med. IOHANNES SZENTÁGOTHAÏ
professor publicus ordinarius universitatis
P é c s

ADIUVANTE

Dr. med. ST. MUNKÁCSI

TOMUS II.

SPLANCHNOLOGIA · GLANDULAE ENDOCRINALES · COR

EDITIO SEXTA

AEDES ACADEMIAE SCIENTIARUM HUNGARICAE — AEDES MEDICINAE POPULARIS
BUDAPESTINI — PEKIN 1959

人 体 解 剖 圖 譜

(第 五 版)

原 著 者

吉 司 教 授

(布达佩斯大学解剖学研究所主任)

森塔戈泰 教 授

(裴峙大学解剖学研究所主任)

协 助 者

蒙卡奇 博 士

第 二 卷

内 脏, 心

匈牙利科学院出版社——布达佩斯

人民卫生出版社——北 京

Typos delineaverunt :

BEZZEGH ZOLTÁN

† KÖVÉR DEZSŐ

Dr. MÁRTONNÉ ZÁGONY IRÉN

© Dr. Kiss Ferenc, Dr. Szentágothai János, 1959

SPLANCHNOLOGIA

APPARATUS DIGESTORIUS

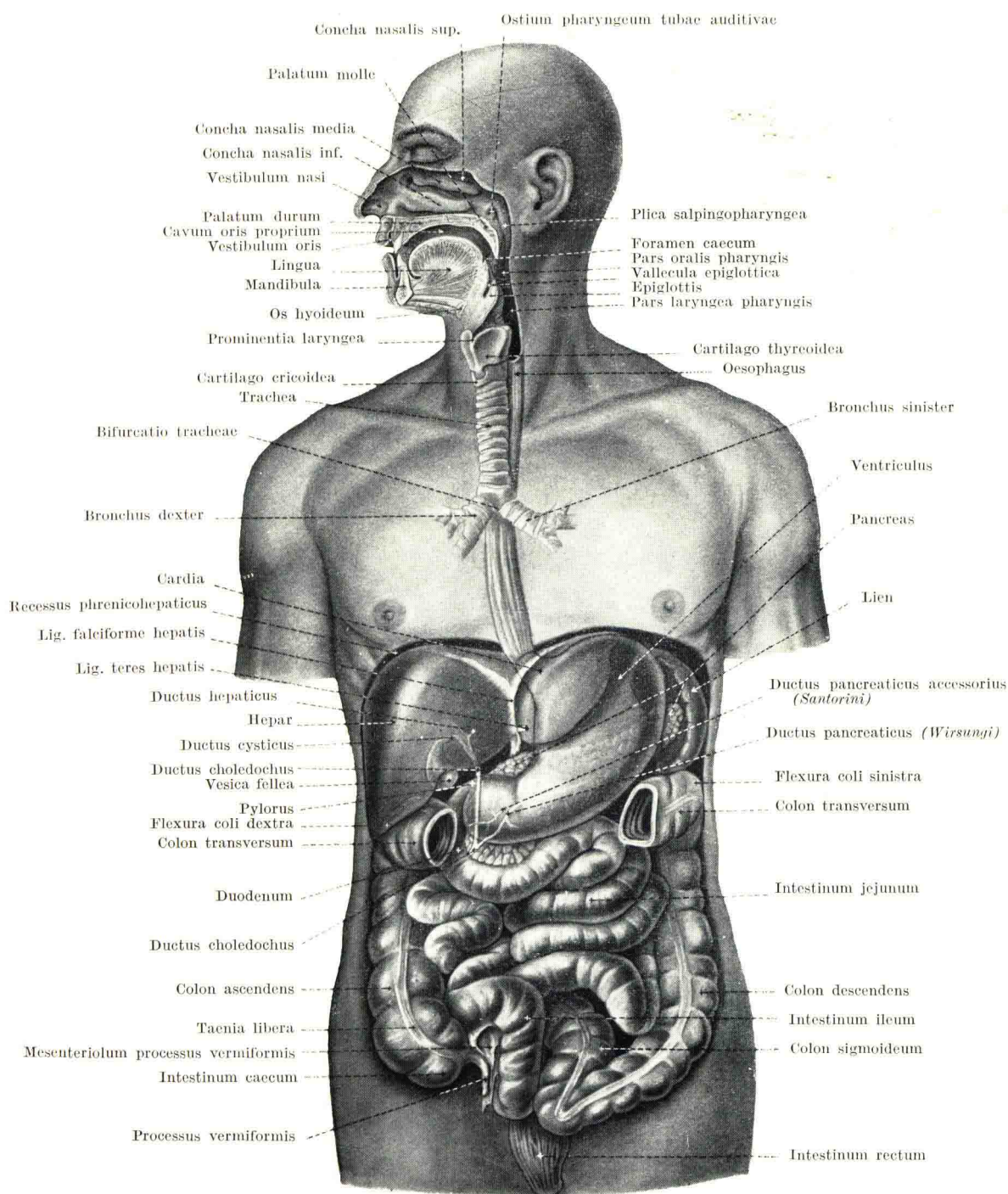

Fig. 1. APPARATUS DIGESTORIUS

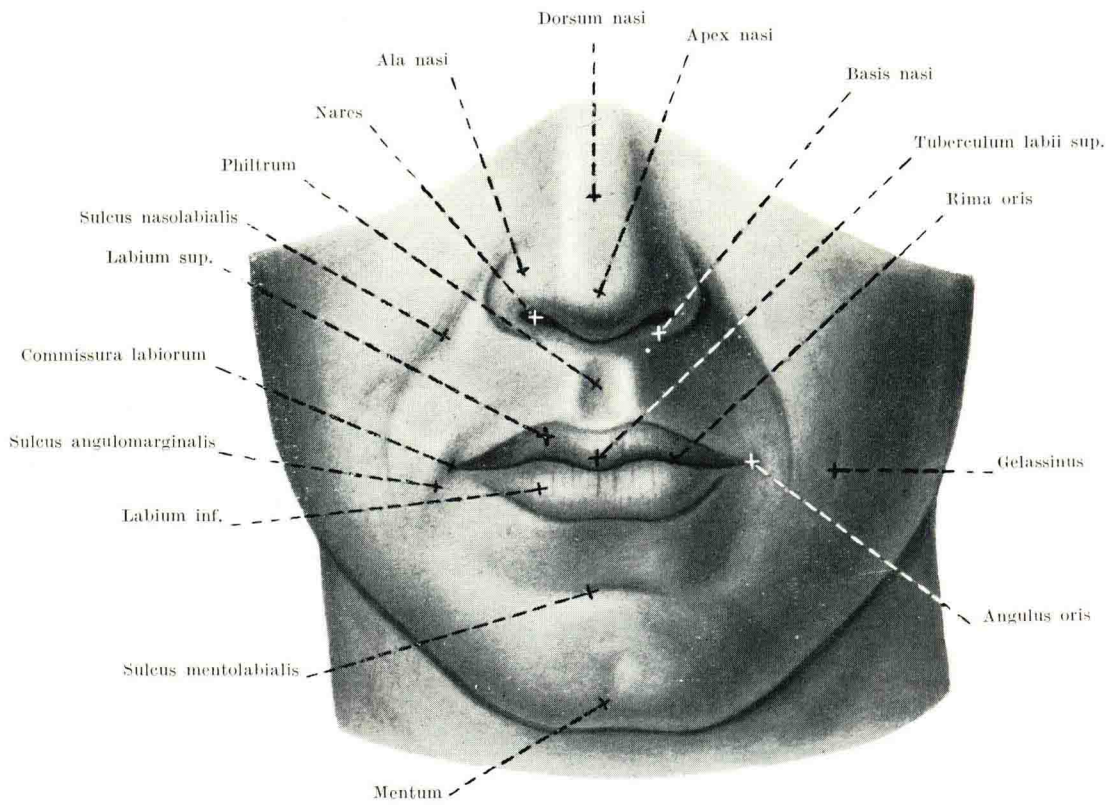

Fig. 2. REGIO ORALIS

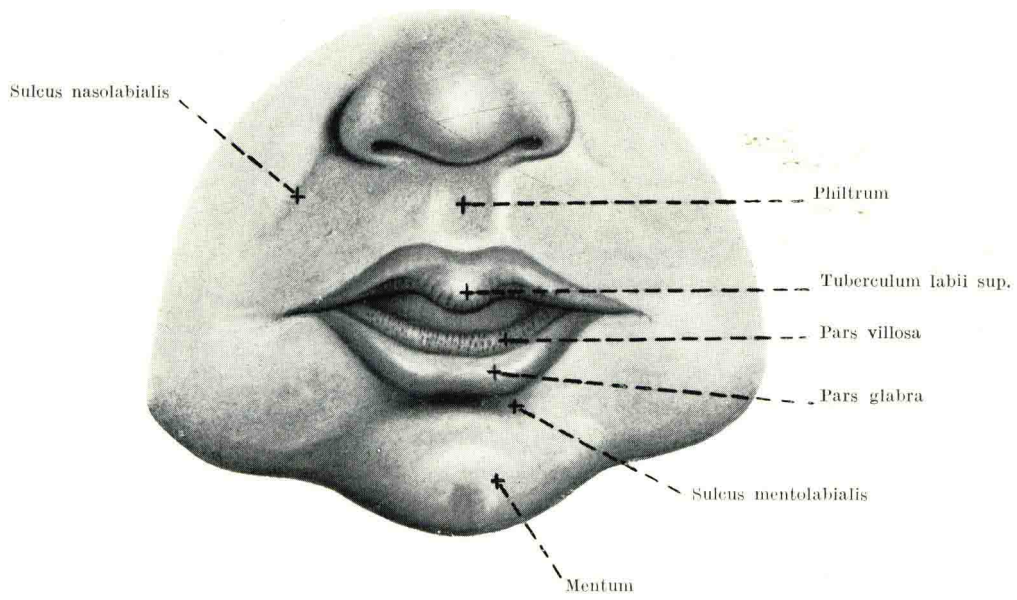

Fig. 3. LABIA NEONATI

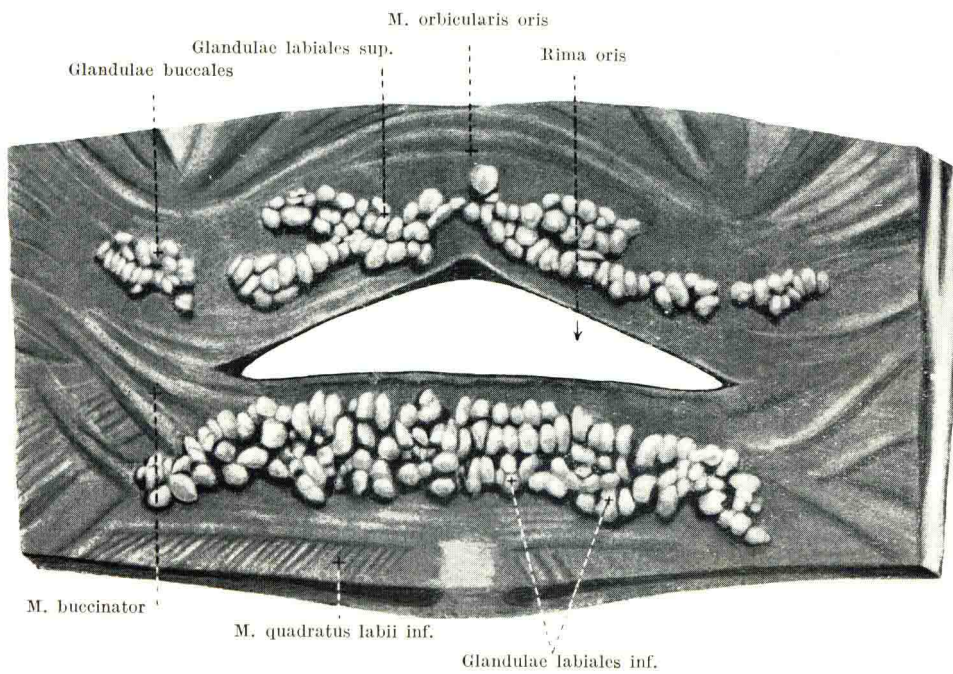

Fig. 4. GLANDULAE LABIALES

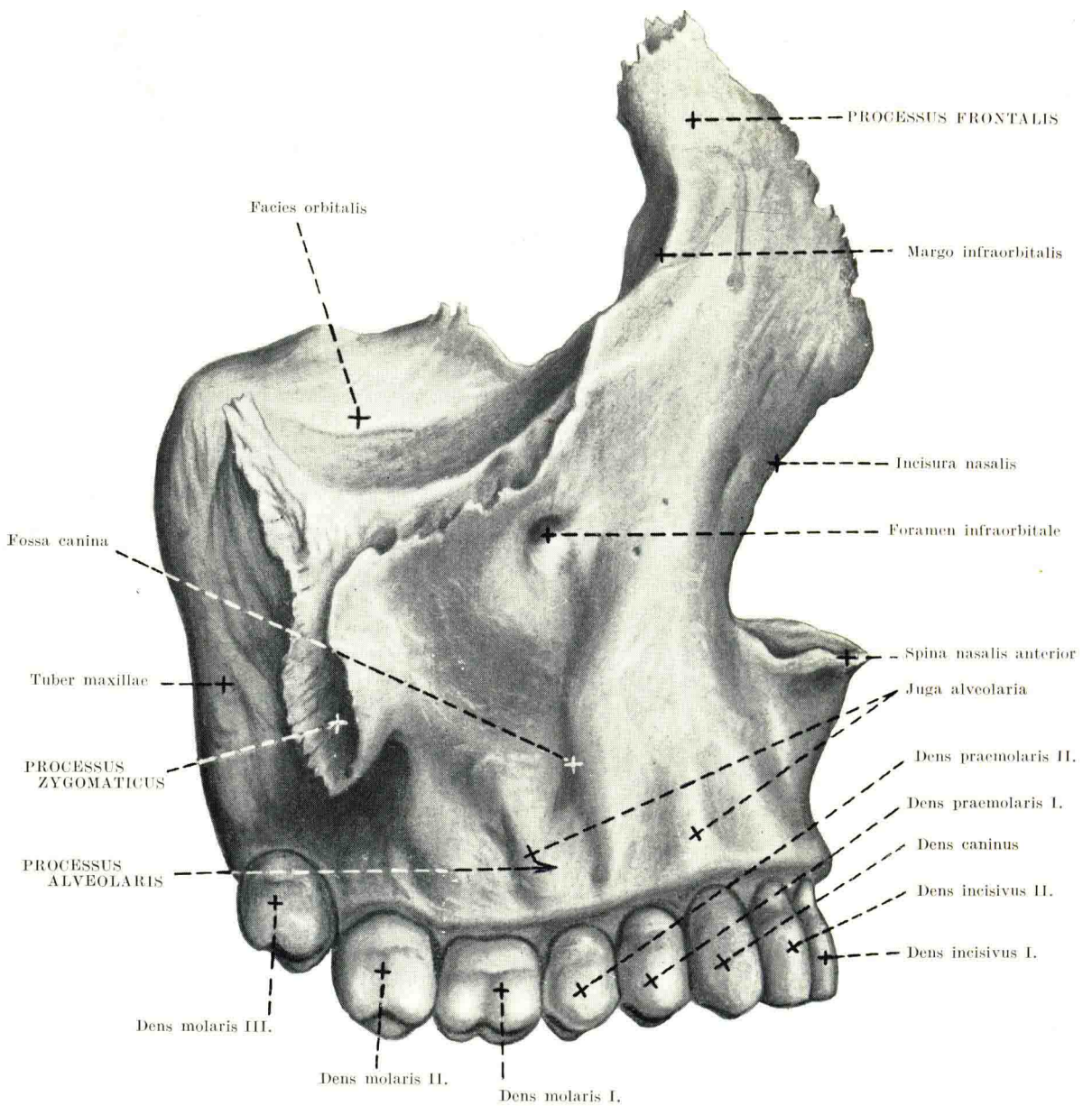

Fig. 5. ARCUS DENTALIS SUPERIOR (LAT. DEXT.)

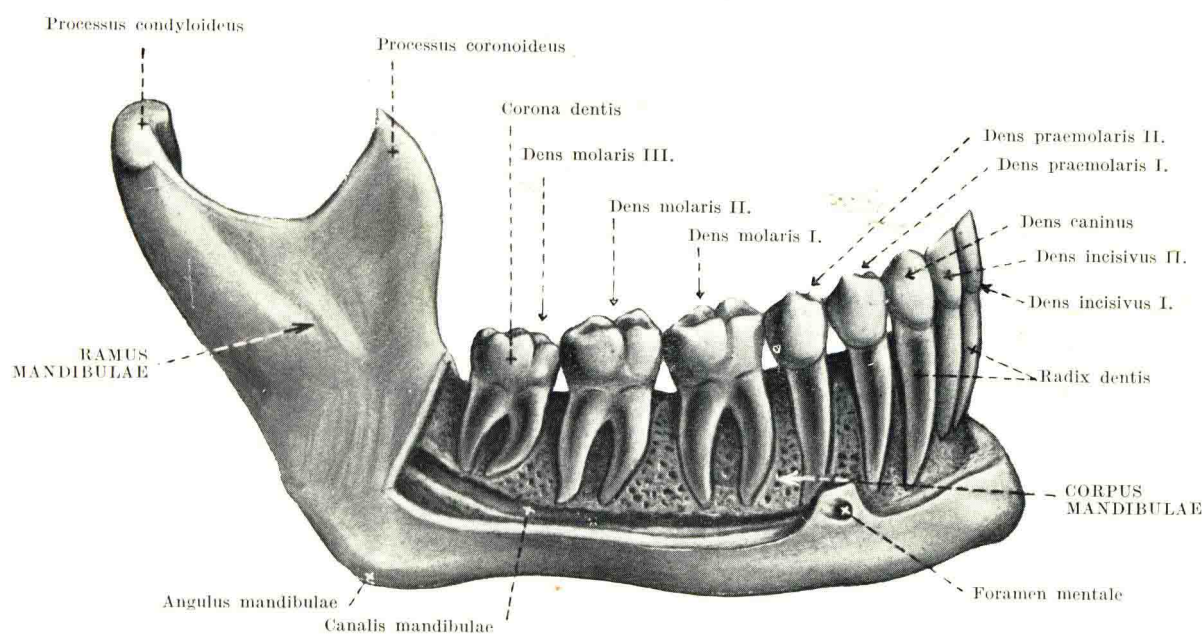

Fig. 6. RADICES DENTIS, ARCUS DENTALIS INFERIOR

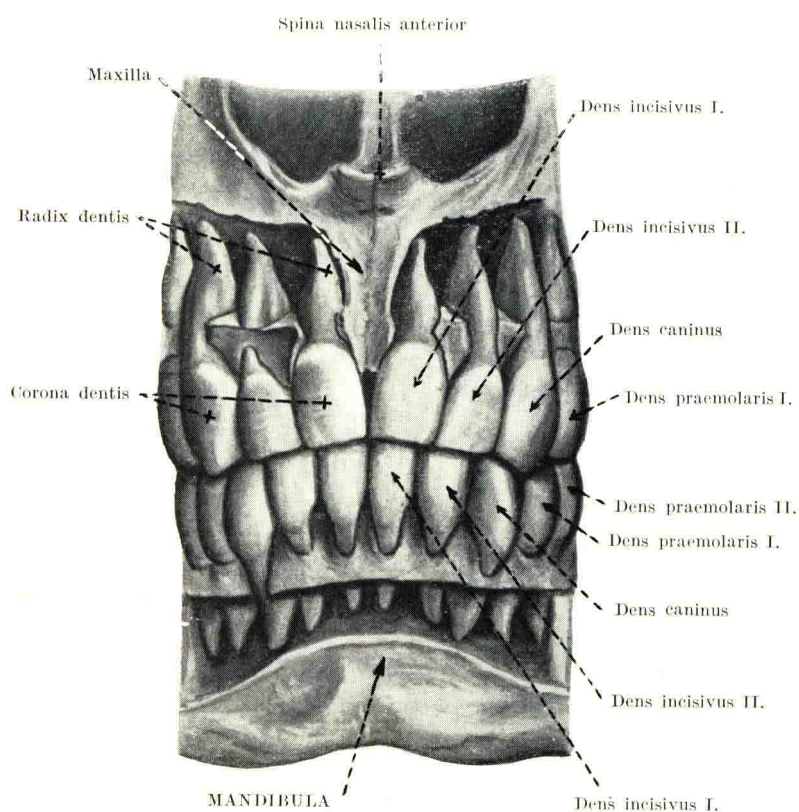

Fig. 7. DENTES

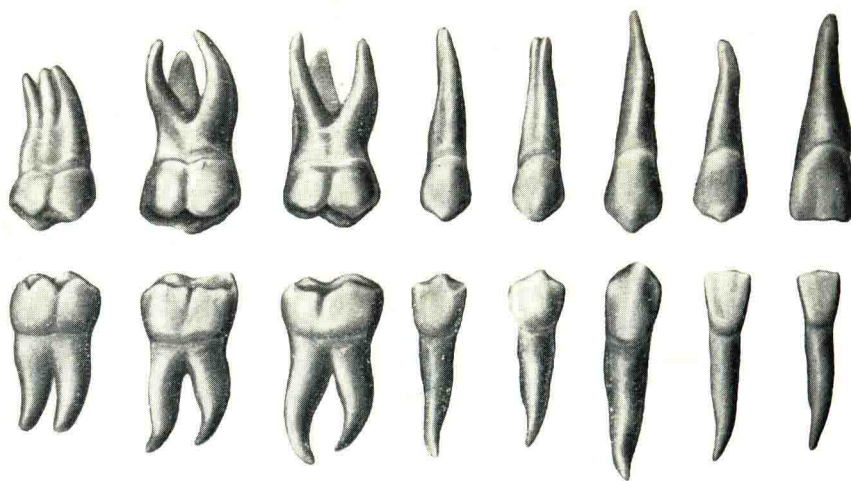

Fig. 8. DENTES, FACIES LABIALIS ET BUCCALIS

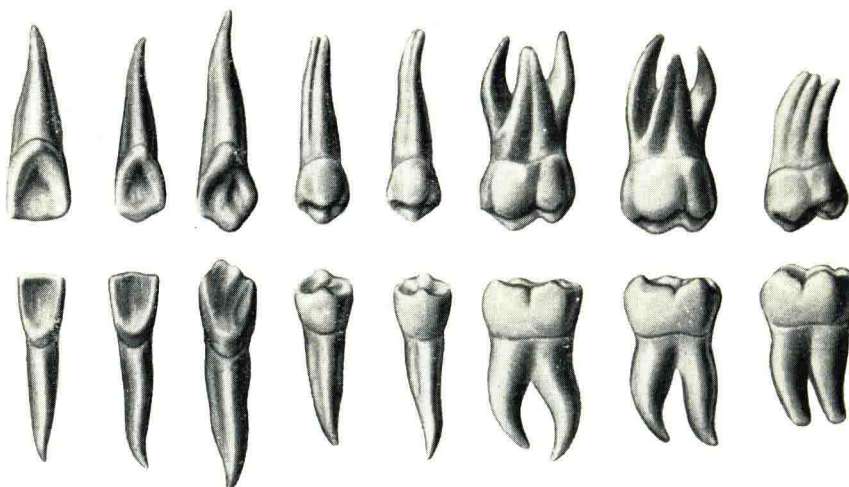

Fig. 9. DENTES, FACIES LINGUALIS

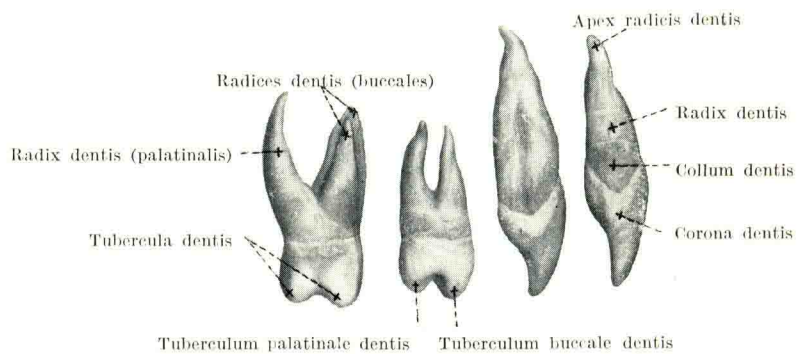

Fig. 10. FACIES CONTACTUS DENTIS INCISIVI, CANINI, PRAEMOLARIS PRIMI ET MOLARIS SUPERIORIS

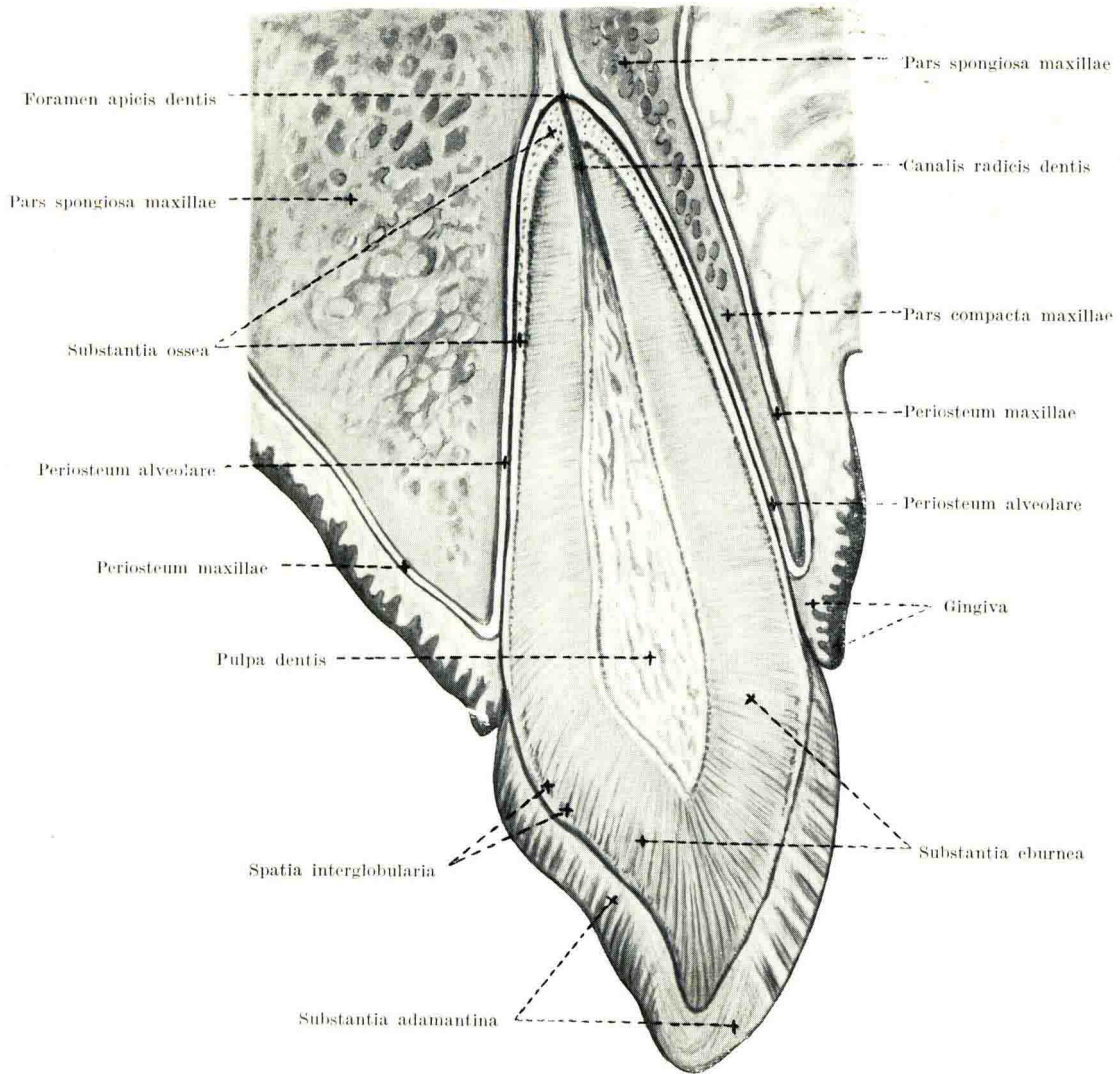

Fig. 11. STRUCTURA DENTIS

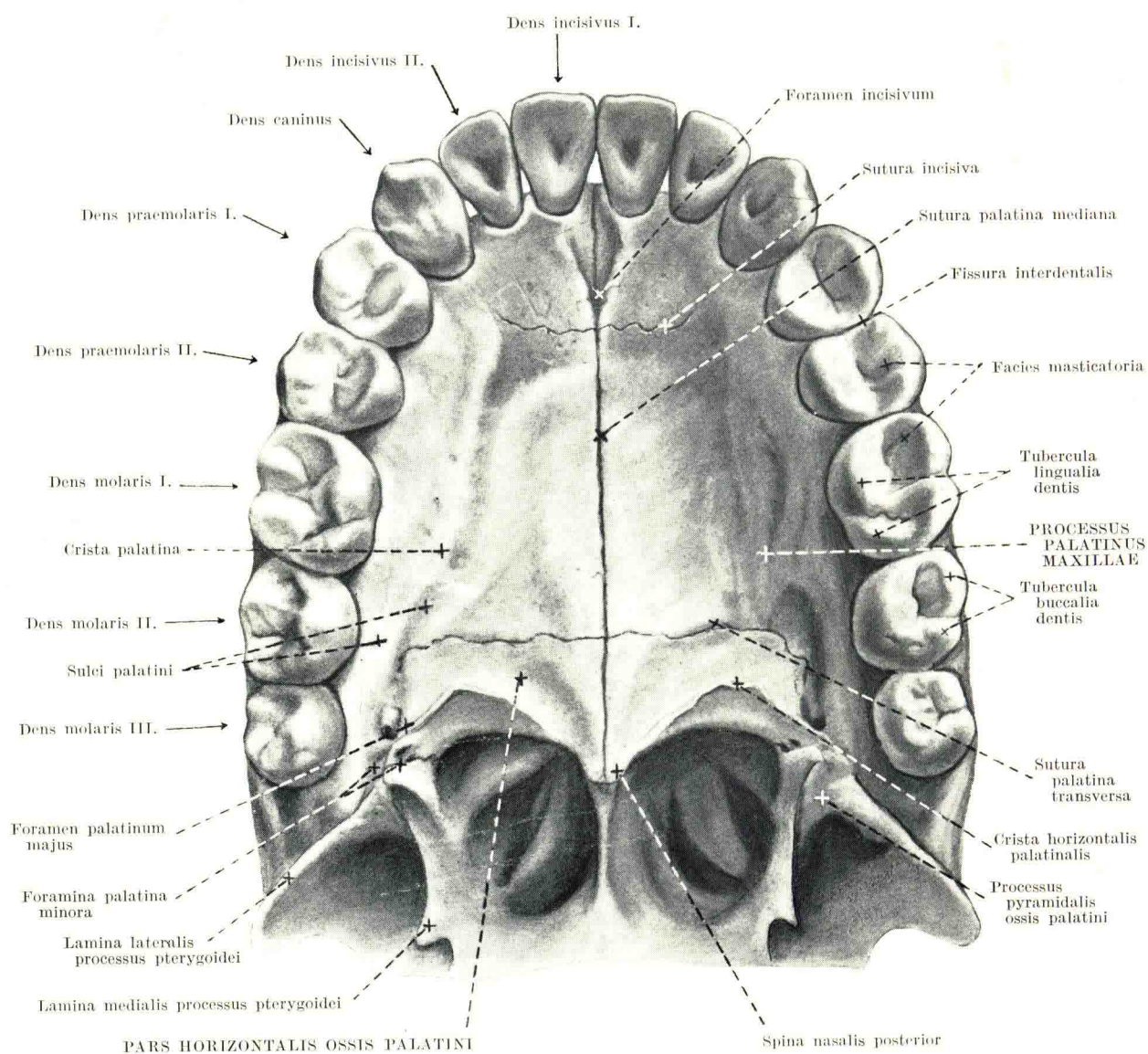

Fig. 12. ARCUS DENTALIS SUPERIOR ET PALATUM DURUM