



病理学

彩色图谱

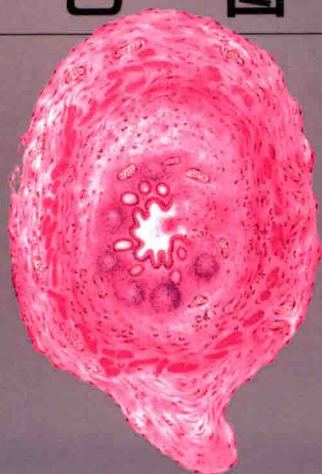

COLOUR ATLAS OF
PATHOLOGY

COMPLETE ATLASES OF
BASIC MEDICAL SCIENCE

主编◎徐国成 邱雪杉 韩秋生

.....
基础医学图谱系列全辑





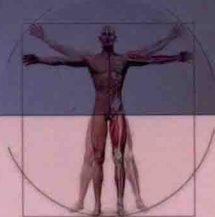

COMPLETE ATLASES OF
BASIC MEDICAL SCIENCE

基础医学图谱系列全辑



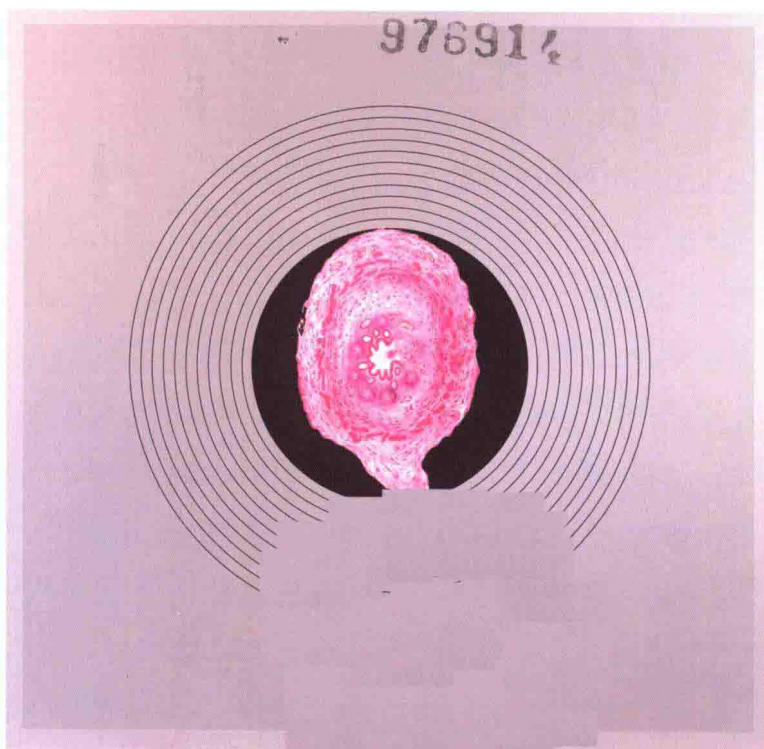

病理学

彩色图谱

COLOUR ATLAS OF PATHOLOGY

主编◎徐国成 邱雪杉 韩秋生

《病理学彩色图谱》编委会名单

主 审	梁成华	王恩华								
主 编	徐国成	邱雪杉	韩秋生							
副 主 编	安圆圆	王彦杰	张 青	巴 静	张 勇					
编绘人员	代文博	颜 南	王 旭	甄丽辉	刘明秋	叶千红	马江波	冯利强	邹卫东	
	荆永显	李 虹	王维东	张国栋	田月娥	郑 伟	陈 禹	刘 悦	梅 雪	
	蔡纪梅	刘明秋	冯利强	张 永	焦旭文	徐增志	金春峰	曾 亮	李军平	
	鄂大治	梁栋阳	崔 勇	孟祥伟	许本柯	李龙飞	刘海星	荆玉辰		
摄 影	李会波	刘 丰								

图书在版编目 (CIP) 数据

病理学彩色图谱 / 徐国成, 邱雪杉, 韩秋生主编. — 武汉:
湖北科学技术出版社, 2018.7

(基础医学图谱系列全辑)

ISBN 978-7-5706-0182-0

I. ①病… II. ①徐… ②邱… ③韩… III. ①病理学—
图谱—医学院校—教材 IV. ① R36-64

中国版本图书馆 CIP 数据核字 (2018) 第 057266 号

出版发行: 湖北科学技术出版社
地 址: 武汉市雄楚大街 268 号
(湖北出版文化城 B 座 13-14 层)
邮 编: 430070
联系电话: 027-87679468
网 址: <http://www.hbstp.com.cn>
印 刷 者: 武汉市金港彩印有限公司
开本尺寸: 787×1092 1/16
字 数: 350 千字

印 张: 9 插页 4
出版时间: 2018 年 7 月第 1 版
印刷时间: 2018 年 7 月第 1 次印刷
策 划: 杨瑰玉
责任编辑: 严 冰
封面设计: 喻 杨
版式设计: 徐国成
定 价: 138.00 元

前言

INTRODUCTION

病理学是以形态变化为主要内容的一门学科,有很强的直观性。在病理学教学过程中,除了观察大体标本和病理切片外,还需要有病理学教学图谱与之配合,使病理改变具体化、理论问题形象化,学者易于贯通,教者便于言表。我们经过两年多的准备,编绘了这本《病理学彩色图谱》,努力使之成为病理学教学和学习的得力工具。

本书选材主要依据普通高等医学院校教学大纲,紧密围绕五年制和七年制全国统编教材的主要内容,同时兼顾高等职业院校的需要。本图谱特点之一在于有大量经过精心选材和编绘的彩色大体图,资料来源于国内外的标本和图谱,并有显微镜照片与之配合,使病变更典型化、形象化,弥补了国内缺少自己的教学大体标本彩色照片的不足。其二,本书含有一些经过精心构思、严密设计、绘制精美的模式图和示意图,生动形象地表现

出科学的内涵,有的还对疾病的全身病变进行了系统的概括和总结,便于学生理解和记忆。本书显微镜下照片也是优中选优,使病变具有典型性,并能补充教科书中照片的不足。

在本书即将出版之际,我们衷心感谢中国医科大学各级领导的热情支持,中国医科大学病理学系宋继渴、李宗铉、崔秀娟、张道荣、洪声明、刘宝宜等教授和辽宁省人民医院病理科王泽兴教授都给予帮助并为本书提供部分资料,在此一并深表谢意。

病理学是一门古老而又充满生机、蓬勃发展的学科,仅就其教科书内容而言也是十分博大精深的。由于编者学识有限,同时还受客观因素制约,本书概括的病理学教学主要内容和图片难免有所不足,期望同道和师生予以批评指正。

徐国成 邱雪杉 韩秋生

2018年7月

目录

CONTENTS

普通病理学 GENERAL PATHOLOGY	1
病理学在医学中的地位 Pathology in medicine	2
病理学分支 Branches of pathology	3
诊断病理学 Diagnostic pathology	4
病理检查报告 Pathologic report	5
1. 心脏萎缩 Atrophy of heart	6
2. 心肌萎缩 Atrophy of myocardium	6
3. 脑压迫性萎缩 Pressure atrophy of brain	7
4. 肾压迫性萎缩 Pressure atrophy of kidney	7
5. 心脏肥大 Hypertrophy of heart	8
6. 心肌肥大 Hypertrophy of myocardium	8
7. 支气管上皮鳞状化生模式图 Diagram showing bronchial epithelial squamous metaplasia	9
8. 支气管上皮鳞状化生 Squamous metaplasia of bronchial epithelia	9
9. 正常气管表面 (扫描电镜) Surface of normal trachea (SEM)	9
10. 气管上皮鳞状化生 (扫描电镜) Squamous metaplasia of trachea epithelia (SEM)	9
11. 胃黏膜肠上皮化生 Intestinal metaplasia of gastric mucosa	10
12. 纤维组织软骨化生 Chondral metaplasia of fibrous tissue	10
13. 粗面内质网脱颗粒、扩张示意图 Diagram showing degranulation and distention of RER	10
14. 滑面内质网扩张示意图 Diagram showing distention of SER	10
15. 线粒体肿胀和无定形电子致密物示意图 Diagram showing mitochondria swelling and dense particles in matrix	11
16. 髓鞘样结构形成示意图 Diagram showing formation of myelin figure	11
17. 髓鞘样结构 Myelin figure (MF)	11
18. 肝细胞水变性 Hydropic degeneration of hepatocyte	12
19. 肾近曲小管水变性 Hydropic degeneration of renal proximal tubule	12
20. 脂肪肝 Fatty liver	12

21. 肝脂肪变性 Fatty degeneration of liver	12
22. 肝脂肪变性苏丹Ⅲ染色 Fatty degeneration of liver stained with Sudan Ⅲ	12
23. 左心室心肌脂肪浸润 Fatty infiltration of left ventricular myocardium	13
24. 心肌脂肪浸润 Fatty infiltration of myocardium	13
25. 虎斑心 Tigroid heart	14
26. 心肌脂肪变性苏丹Ⅲ染色 Myocardial fatty degeneration stained with Sudan Ⅲ	14
27. 正常皮肤结缔组织 Connective tissue of normal skin	15
28. 结缔组织玻璃样变 Hyalinization of connective tissue	15
29. 胸膜玻璃样变 Hyalinization of pleura	15
30. 脾中央动脉玻璃样变 Hyalinization of spleen central artery	16
31. 细胞内玻璃样变示意图 Diagram showing intracellular hyalinization	16
32. 垂体淀粉样变性 Amyloidosis of pituitary gland	17
33. 肾淀粉样变性 Amyloidosis of kidney	17
34. 淀粉样物质刚果红染色 Amyloid stained with Congo red	17
35. 动脉粥样硬化中的黏液样变性 Mycoid degeneration in atherosclerosis	18
36. 残余体 (脂褐素) 形成示意图 Diagram showing formation of residual body (Lipofuscin)	18
37. 次级溶酶体 (吞噬溶酶体 透射电镜) Secondary lysosome (Phagolysosome TEM)	18
38. 残余体 (透射电镜) Residual body (TEM)	19
39. 肾小管上皮细胞中的脂褐素 Lipofuscin in renal tubular epithelium	19
40. 心肌中的脂褐素 Lipofuscin in myocardium	19
41. 肝组织中的含铁血黄素 Hemosiderin in liver	20
42. 淋巴结中的炭末粉尘 Carbon dust in lymph node	20
43. 肝脏中的胆色素 Bile pigment in liver	20
44. 肝灶状坏死 Focal necrosis of liver	21
45. 肾小管上皮细胞坏死 Necrosis of renal tubular epithelium	21
46. 癌瘤凝固性坏死 Coagulative necrosis of malignant tumor	21
47. 肝坏死 Necrosis of liver	22
48. 脑软化 Encephalomalacia	22
49. 脑液化性坏死 Liquefactive necrosis of brain	23
50. 关节软骨坏死 Necrosis of articular cartilage	23
51. 脂肪坏死 Fatty necrosis	23
52. 手指干性坏疽 Dry gangrene of finger	24
53. 小肠湿性坏疽 Wet gangrene of small intestine	24
54. 气性坏疽 Gas gangrene	25

55. 肝细胞凋亡 Apoptosis of hepatocyte	25
56. 癌细胞凋亡 Apoptosis of carcinoma cell	25
57. 肉芽组织① Granulation tissue ①	26
58. 肉芽组织② (高倍) Granulation tissue ② (High power)	26
59. 局部血流障碍示意图 Diagram showing disturbance of local blood stream	26
60. 肾间质充血 Hyperemia of renal interstitium	27
61. 肾小球充血 Hyperemia of glomerulus	27
62. 槟榔肝 (淤血肝) Nutmeg liver (Congestive liver)	27
63. 慢性肝淤血 Chronic congestion of liver	28
64. 淤血性肝硬化 Congestive cirrhosis of liver	28
65. 慢性肺淤血 Chronic congestion of lung	28
66. 心力衰竭细胞 Heart failure cell	28
67. 喉水肿 Edema of larynx	29
68. 肺水肿 Edema of lung	29
69. 血栓形成过程示意图 Diagram showing thrombogenesis	30
70. 动脉血栓 Artery thrombus	30
71. 静脉血栓 Venous thrombus	31
72. 白色血栓 White thrombus	31
73. 血栓再通 Recanalized thrombus within blood vessel	31
74. 血流淤滞和透明血栓 Blood stream stasis and hyaline thrombus	31
75. 肺动脉栓塞 Pulmonary artery embolism	32
76. 肾动脉栓塞示意图 Diagram showing renal arterial embolism	32
77. 肾梗死模式图 Diagram showing renal infarct	32
78. 肾贫血性梗死 Anemic infarct of kidney	33
79. 肾梗死 Infarct of kidney	33
80. 脾贫血性梗死 Anemic infarct of spleen	34
81. 脑梗死 Infarct of brain	34
82. 肺出血性梗死① Hemorrhagic infarct of lung ①	35
83. 肺出血性梗死② Hemorrhagic infarct of lung ②	35
84. 脑出血 Hemorrhage of brain	36
85. 血管通透性升高机制示意图 Diagram showing mechanism of vascular permeability increased	36
86. 白细胞游出过程模式图 Diagram showing exudation of leukocytes	37
87. 炎性细胞 Inflammatory cells	37
88. 白细胞吞噬细菌示意图 Diagram showing phagocytosis of leukocytes	38

89. 皮肤水泡 (浆液性炎) Water vacuole of skin (Serous inflammation)	38
90. 纤维素性心包炎① Fibrinous pericarditis ①	38
91. 纤维素性心包炎② Fibrinous pericarditis ②	39
92. 假膜性炎 (咽白喉) Pseudomembranous inflammation (Pharyngeal diphtheria)	39
93. 白喉假膜 Pseudomembrane in diphtheria	39
94. 肺脓肿 Abscess of lung	40
95. 慢性肝脓肿 Chronic abscess of liver	40
96. 横纹肌蜂窝织炎 Phlegmonous inflammation of striped muscle	40
97. 恶性肿瘤细胞的病理性核分裂 Pathalogic mitoses of malignant tumor cells	41
98. 恶性肿瘤细胞的异型性和多形性 Atypia and polymorphysm of malignant tumor cells	41
99. 淋巴结转移癌① (腺癌) Metastatic carcinoma in lymph node ① (Adenocarcinoma)	41
100. 淋巴结转移癌② (鳞癌) Metastatic carcinoma in lymph node ② (Squamous carcinoma)	41
101. 肺血行转移瘤 Metastatic tumor in lung by blood stream	42
102. 皮肤鳞状上皮乳头状瘤 Squamous epithelial papilloma of skin	42
103. 鳞状上皮乳头状瘤模式图 Diagram showing squamous epithelial papilloma	43
104. 大肠息肉状腺瘤 (腺瘤性息肉) 模式图 Diagram showing polypoid adenoma (Adenoid polyp) of large intestine	43
105. 大肠腺瘤 Adenoma of large intestine	44
106. 皮肤癌 Carcinoma of skin	44
107. 鳞状细胞癌 Squamous cell carcinoma	44
108. 结肠癌① (溃疡型) Carcinoma of colon ① (Ucerative form)	45
109. 结肠癌② (结节型) Carcinoma of colon ② (Massive form)	45
110. 腺癌 Adenocarcinoma	46
111. 黏液腺癌 Mucous adenocarcinoma	46
112. 印戒细胞癌① Signet-ring cell carcinoma ①	46
113. 印戒细胞癌② (高倍) Signet-ring cell carcinoma ② (High power)	46
114. 浆液性囊腺瘤 Serous cystadenoma	47
115. 黏液性囊腺瘤① Mucous cystadenoma ①	47
116. 黏液性囊腺瘤② Mucous cystadenoma ②	48
117. 浆液性乳头状囊腺癌① Serous papillary cystadenocarcinoma ①	48
118. 浆液性乳头状囊腺癌② Serous papillary cystadenocarcinoma ②	48
119. 囊性畸胎瘤 (皮样囊肿) Cytic teratoma (Dermoid cyst)	49
120. 皮样囊肿① Dermoid cyst ①	49
121. 皮样囊肿② Dermoid cyst ②	49

122. 皮样囊肿③ Dermoid cyst ③	50
123. 纤维瘤① Fibroma ①	50
124. 纤维瘤② Fibroma ②	50
125. 纤维肉瘤 Fibrosarcoma	51
126. 子宫平滑肌瘤 Leiomyoma of uterus	51
127. 平滑肌瘤 Leiomyoma	51
128. 平滑肌肉瘤 Leiomyosarcoma	52
129. 小肠脂肪瘤 Lipoma of small intestine	52
130. 脂肪瘤 Lipoma	52
131. 毛细血管瘤 Capillary hemangioma	53
132. 海绵状血管瘤 Cavernous hemangioma	53
133. 神经鞘瘤 Neurinoma	53
134. 黑色素瘤 Melanoma	54
135. 非 Hodgkin 恶性淋巴瘤 Non-Hodgkin malignant lymphoma	54
136. Hodgkin 病 Hodgkin disease	54
137. 骨巨细胞瘤 Giant cell tumor of bone	55
138. 骨肉瘤① Osteosarcoma ①	55
139. 骨肉瘤② Osteosarcoma ②	55
140. 骨肉瘤③ Osteosarcoma ③	56
141. 软骨瘤 Chondroma	56
142. 软骨肉瘤 Chondrosarcoma	56
143. 造釉细胞瘤 Ameloblastoma	57
144. 鼻息肉 Nasal polyp	57
145. 鼻咽癌: 泡状核细胞癌 Nasopharyngeal carcinoma: Bubble nucleus cell carcinoma	57
146. 泡状核细胞癌 (高倍) Bubble nuclear cell carcinoma (High power)	57
147. 声带息肉① Polyp of vocal cord ①	58
148. 声带息肉② (血管型) Polyp of vocal cord ② (Blood vascular type)	58
149. 视网膜母细胞瘤① Retinoblastoma ①	58
150. 视网膜母细胞瘤② Retinoblastoma ②	58

系统病理学 SYSTEMIC PATHOLOGY

59

151. 动脉粥样硬化及其并发症示意图 Diagram showing atherosclerosis and its complications	60
152. 动脉粥样硬化脂纹 Fatty streaks of atherosclerosis of aorta	60
153. 动脉粥样硬化斑块 Atherosclerotic plaques	60

154. 动脉粥样硬化斑块溃疡 Ulcer of atherosclerotic plaque	61
155. 动脉粥样斑块 Atherosclerotic plaque	61
156. 动脉粥样硬化① Atherosclerosis ①	61
157. 动脉粥样硬化② Atherosclerosis ②	62
158. 脑底动脉粥样硬化 Atherosclerosis at base of brain	62
159. 脑梗死(脑软化) Infarct of brain (Cerebral malacia)	62
160. 动脉粥样硬化性固缩肾 Atherosclerotic contracted kidney	63
161. 冠状动脉粥样硬化合并斑块内出血 Coronary atherosclerosis with hemorrhage in plaque	63
162. 心肌梗死① Myocardial infarct ①	63
163. 心肌梗死② Myocardial infarct ②	64
164. 心肌纤维化 Myocardial fibrosis	64
165. 高血压病及其合并症示意图 Diagram showing primary hypertension and its complications	64
166. 高血压性心脏病 Hypertensive heart disease	65
167. 脑出血 Hemorrhage of brain	65
168. 细动脉性硬化肾 Arteriolar nephrosclerosis	66
169. 高血压病肾① Kidney of hypertension ①	66
170. 高血压病肾② Kidney of hypertension ②	66
171. 风湿病的器官病变示意图 Diagram showing rheumatic organic lesions	67
172. 风湿性心肌炎 Rheumatic myocarditis	67
173. 风湿性急性疣状心内膜炎① Rheumatic acute verrucous endocarditis ①	67
174. 风湿性急性疣状心内膜炎② Rheumatic acute verrucous endocarditis ②	68
175. 风湿性心包炎(绒毛心) Rheumatic pericarditis (Cor villosum)	68
176. 二尖瓣狭窄和关闭不全 Mitral stenosis and insufficiency	68
177. 细菌性心内膜炎 Bacterial endocarditis	69
178. 亚急性细菌性心内膜炎 Subacute bacterial endocarditis	69
179. 大叶性肺炎病变分期模式图 Diagram showing pathologic stages of lobar pneumonia	69
180. 大叶性肺炎, 红肝样变期① Lobar pneumonia, stage of red hepatization ①	70
181. 大叶性肺炎, 灰肝样变期① Lobar pneumonia, stage of gray hepatization ①	70
182. 大叶性肺炎, 溶解消散期 Lobar pneumonia, stage of solution	70
183. 肺肉质变 Pulmonary carnification	70
184. 大叶性肺炎, 红肝样变期② Lobar pneumonia, stage of red hepatization ②	71
185. 大叶性肺炎, 灰肝样变期② Lobar pneumonia, stage of gray hepatization ②	71
186. 小叶性肺炎① Lobular pneumonia ①	72
187. 小叶性肺炎② Lobular pneumonia ②	72

188. 阻塞性肺气肿 (全腺泡型) Obstructive emphysema (Panacinar)	73
189. 支气管扩张症 Bronchiectasis	73
190. 硅肺硅结节 Silicotic nodule	74
191. 肺石棉沉着症 Asbestosis of lung	74
192. 肺癌 (周边型) Lung carcinoma (Peripheral type)	74
193. 肺癌 (中心型) Lung carcinoma (Central type)	75
194. 肺小细胞癌 Small cell carcinoma of lung	75
195. 肺癌扩散示意图 Diagram showing spread of lung carcinoma	76
196. 慢性胃溃疡① Chronic gastric ulcer ①	76
197. 慢性胃溃疡② Chronic gastric ulcer ②	77
198. 慢性胃溃疡底部 Ground of chronic ulcer	77
199. 十二指肠溃疡 Duodenal ulcer	77
200. 溃疡型胃癌 Ulcerative type of gastric carcinoma	78
201. 息肉型胃癌 Polypoid type of gastric carcinoma	78
202. 弥漫浸润型胃癌 (革囊胃) Diffuse invasive type of gastric carcinoma (Linitis plastica)	79
203. 胃腺癌 Adenocarcinoma of stomach	79
204. 食管癌 Carcinoma of esophagus	80
205. 早期食管癌 Carcinoma of esophagus in early stage	80
206. 急性化脓性阑尾炎 Acute suppurative appendicitis	81
207. 急性蜂窝织炎性阑尾炎 Acute phlegmonous appendicitis	81
208. 急性病毒性肝炎, 轻型① Acute viral hepatitis, mild type ①	82
209. 急性病毒性肝炎, 轻型② (高倍) Acute viral hepatitis, mild type ② (High power)	82
210. 慢性病毒性肝炎, 中度 Chronic viral hepatitis, middle degree	82
211. 亚急性重型肝炎 Subacute severe hepatitis	82
212. 肝硬化肝功能障碍临床表现示意图 Diagram showing clinic features of hepatic failure in liver cirrhosis	83
213. 肝硬化的门脉高压临床表现示意图 Diagram showing clinic features of portal hypertension in liver cirrhosis	83
214. 门脉性肝硬化① Portal cirrhosis ①	84
215. 门脉性肝硬化② (局部) Portal cirrhosis ② (Part)	84
216. 门脉性肝硬化③ Portal cirrhosis ③	85
217. 门脉性肝硬化④ (Mallory 染色) Portal cirrhosis ④ (Mallory stain)	85
218. 坏死后性肝硬化① Postnecrotic cirrhosis ①	85
219. 坏死后性肝硬化② Postnecrotic cirrhosis ②	86

220. 坏死性肝硬化③ (高倍) Postnecrotic cirrhosis ③ (High power)	86
221. 肝硬化的脾肿大① Splenomegaly in liver cirrhosis ①	86
222. 肝硬化的脾肿大② Splenomegaly in liver cirrhosis ②	87
223. 食管静脉曲张 Esophageal varix	87
224. 原发性肝癌① (巨块型) Primary carcinoma of liver ① (Massive form)	88
225. 原发性肝癌② (多结节型) Primary carcinoma of liver ② (Multiple nodular form)	88
226. 肝细胞癌① Hepatocellular carcinoma ①	88
227. 肝细胞癌② (高倍) Hepatocellular carcinoma ② (High power)	88
228. 肾小球病变分布示意图 Diagram showing distribution of pathologic glomerulus	89
229. 急性弥漫性增生性肾小球肾炎① Acute diffuse proliferative glomerulonephritis ①	89
230. 急性弥漫性增生性肾小球肾炎② Acute diffuse proliferative glomerulonephritis ②	90
231. 急性弥漫性增生性肾小球肾炎③ (透射电镜) Acute diffuse proliferative glomerulonephritis ③ (TEM)	90
232. 快速进行性肾小球肾炎① Rapidly progressive glomerulonephritis ①	90
233. 快速进行性肾小球肾炎② (高倍) Rapidly progressive glomerulonephritis ② (High power)	90
234. 膜性肾小球肾炎① (PAS 染色) Membranous glomerulonephritis ① (PAS stain)	91
235. 膜性肾小球肾炎② (银染色) Membranous glomerulonephritis ② (Silver stain)	91
236. 膜性肾小球肾炎③ (银染色) (高倍) Membranous glomerulonephritis ③ (Silver stain) (High power)	91
237. 膜性肾小球肾炎④ (透射电镜) Membranous glomerulonephritis ④ (TEM)	91
238. 局灶性节段性肾小球肾炎 (PAS 染色) Focal segmental glomerulonephritis (PAS stain)	92
239. 慢性肾小球肾炎 Chronic glomerulonephritis	92
240. 慢性硬化性肾小球肾炎① Chronic sclerosing glomerulonephritis ①	92
241. 慢性硬化性肾小球肾炎② Chronic sclerosing glomerulonephritis ②	93
242. 急性肾盂肾炎① Acute pyelonephritis ①	93
243. 急性肾盂肾炎② Acute pyelonephritis ②	93
244. 急性肾盂肾炎③ Acute pyelonephritis ③	94
245. 慢性肾盂肾炎① Chronic pyelonephritis ①	94
246. 慢性肾盂肾炎② Chronic pyelonephritis ②	94
247. 慢性肾盂肾炎③ Chronic pyelonephritis ③	95
248. 尿毒症的并发症示意图 Diagram showing complications of uremia	95
249. 尿毒症性肺炎 Uremic pneumonia	95
250. 肾癌 Renal carcinoma	96
251. 肾透明细胞癌① Renal clear cell carcinoma ①	96
252. 肾透明细胞癌② (高倍) Renal clear cell carcinoma ② (High power)	96
253. 膀胱癌 Carcinoma of urinary bladder	97

254. 膀胱移行细胞癌① (Ⅰ级) Transitional cell carcinoma of urinary bladder ① (Grade I)	97
255. 膀胱移行细胞癌② (Ⅲ级) Transitional cell carcinoma of urinary bladder ② (Grade III)	97
256. 慢性宫颈炎伴有潴留囊肿 Chronic cervicitis with Nabothian cyst	98
257. 子宫颈糜烂 Cervical erosion	98
258. 子宫颈非典型增生和原位癌 Atypical hyperplasia and carcinoma in situ of cervix	98
259. 子宫颈微小浸润性鳞状细胞癌 Microinvasive squamous cell carcinoma of cervix	98
260. 子宫颈癌 Cervical carcinoma	99
261. 子宫体癌 Carcinoma of uterine body	99
262. 葡萄胎 Hydatidiform mole	100
263. 完全性葡萄胎 Complete hydatidiform mole	100
264. 绒毛膜癌① Choriocarcinoma ①	101
265. 绒毛膜癌② Choriocarcinoma ②	101
266. 绒癌肺内栓塞 Embolism of choriocarcinoma in lung	102
267. 绒癌肺转移 Metastasis of choriocarcinoma in lung	102
268. 卵巢浆液性囊腺瘤 Serous cystadenoma of ovary	102
269. 卵巢黏液性囊腺瘤 Mucinous cystadenoma of ovary	103
270. 卵巢颗粒细胞瘤 Granulosa cell tumor of ovary	103
271. 前列腺增生① Hyperplasia of prostate ①	103
272. 前列腺增生② Hyperplasia of prostate ②	103
273. 乳腺纤维腺瘤① Fibroadenoma of breast ①	104
274. 乳腺纤维腺瘤② Fibroadenoma of breast ②	104
275. 乳腺癌 Carcinoma of breast	105
276. 乳腺浸润性导管癌① (单纯癌) Invasive ductal carcinoma of breast ① (Simple carcinoma)	105
277. 乳腺浸润性导管癌② (硬癌) Invasive ductal carcinoma of breast ② (Scirrhus carcinoma)	106
278. 乳腺浸润性小叶癌 Invasive lobular carcinoma of breast	106
279. 乳腺髓样癌 Medullary carcinoma of breast	106
280. 乳头 Paget 病 Paget disease of nipple	107
281. 结节性甲状腺肿① Nodular goiter ①	107
282. 结节性甲状腺肿② Nodular goiter ②	108
283. 毒性甲状腺肿① Toxic goiter ①	108
284. 毒性甲状腺肿② (高倍) Toxic goiter ② (High power)	108
285. 甲状腺胎儿型腺瘤 Thyroid fetal adenoma	109
286. 甲状腺胶样腺瘤 Thyroid colloid adenoma	109
287. 甲状腺乳头状癌 Thyroid papillary carcinoma	109

288. 化脓性脑膜炎① (由脑膜炎球菌引起) Suppurative meningitis ① (By meningococci)	110
289. 化脓性脑膜炎② Suppurative meningitis ②	110
290. 肾上腺出血 Hemorrhage of adrenal gland	111
291. 流行性乙型脑炎① Epidemic encephalitis B ①	111
292. 流行性乙型脑炎② Epidemic encephalitis B ②	111
293. 流行性乙型脑炎③ Epidemic encephalitis B ③	112
294. 脑星形胶质细胞瘤 Astrocytoma of brain	112
295. 间变性星形胶质细胞瘤 Anaplastic astrocytoma	112
296. 多形性胶质母细胞瘤 Glioblastoma multiforme	113
297. 少突胶质细胞瘤 Oligodendroglioma	113
298. 髓母细胞瘤 Medulloblastoma	113
299. 脑膜瘤① Meningioma ①	114
300. 脑膜瘤② Meningioma ②	114
301. 结核结节 Tubercle	115
302. 干酪样坏死① Caseous necrosis ①	115
303. 干酪样坏死② (肺结核) Caseous necrosis ② (Tuberculosis of lung)	116
304. 肺原发综合征 Primary complex of lung	116
305. 原发性肺结核原发灶 Ghon focus of primary complex	117
306. 原发性肺结核的播散示意图 Diagram showing spread of primary pulmonary tuberculosis	117
307. 急性肺粟粒性结核① Acute pulmonary miliary tuberculosis ①	118
308. 急性肺粟粒性结核② Acute pulmonary miliary tuberculosis ②	118
309. 急性肺粟粒性结核③ Acute pulmonary miliary tuberculosis ③	119
310. 浸润型肺结核的进展示意图 Diagram showing progression of infiltrative pulmonary tuberculosis	119
311. 浸润型肺结核空洞形成 Infiltrative pulmonary tuberculosis with cavitation	120
312. 慢性纤维空洞型肺结核 Chronic fibro-cavitative pulmonary tuberculosis	120
313. 肺结核球 Pulmonary tuberculoma	121
314. 结核性脑膜炎① Tuberculous meningitis ①	121
315. 结核性脑膜炎② Tuberculous meningitis ②	122
316. 肾结核① Tuberculosis of kidney ①	122
317. 肾结核② Tuberculosis of kidney ②	122
318. 肠结核 (溃疡型) Intestinal tuberculosis (Ulcerative form)	123
319. 骨关节结核 Tuberculosis of bone and joint	123
320. 骨结核 Tuberculosis of bone	123
321. 伤寒① (髓样肿胀期) Typhoid fever ① (Stage of medullary swelling)	124

322. 伤寒② (坏死期) Typhoid fever ② (Stage of necrosis)	124
323. 伤寒③ (溃疡期) Typhoid fever ③ (Stage of ulceration)	125
324. 伤寒肠道淋巴小结病变分期示意图 Diagram showing stages of lymphatic follicles lesions of intestinae of typhoid fever	125
325. 伤寒④ (肉芽肿) Typhoid fever ④ (Granuloma)	126
326. 伤寒淋巴结 Lymph node of typhoid fever	126
327. 伤寒肠病变与临床表现的关系 Diagram showing relation between intestinal lesions and clinic manifestations of typhoid fever	126
328. 尖锐湿疣 Condyloma acuminatum	127
329. 凹空细胞 Koilocyte	127
330. I 期梅毒: 硬性下疳 Syphilis stage I : Hard chancre	127
331. 硬性下疳 Hard chancre	127
332. III 期梅毒: 梅毒性主动脉炎和梅毒性心脏病 Syphilis stage III : Syphilitic aortitis with syphilitic cardiopathy	128
333. III 期梅毒: 肝树胶样肿 Syphilis stage III : Liver gumma	128
334. 梅毒螺旋体 Spirochaeta pallida	129
335. 艾滋病淋巴结① Lymph node of AIDS ①	129
336. 艾滋病淋巴结② Lymph node of AIDS ②	129
337. 艾滋病淋巴结③ Lymph node of AIDS ③	129
参考文献 REFERENCES	130

病理学彩色图谱

GENERAL PATHOLOGY

普通病理学



病理学在医学中的地位

PATHOLOGY IN MEDICINE

临床医学 CLINICAL MEDICINE



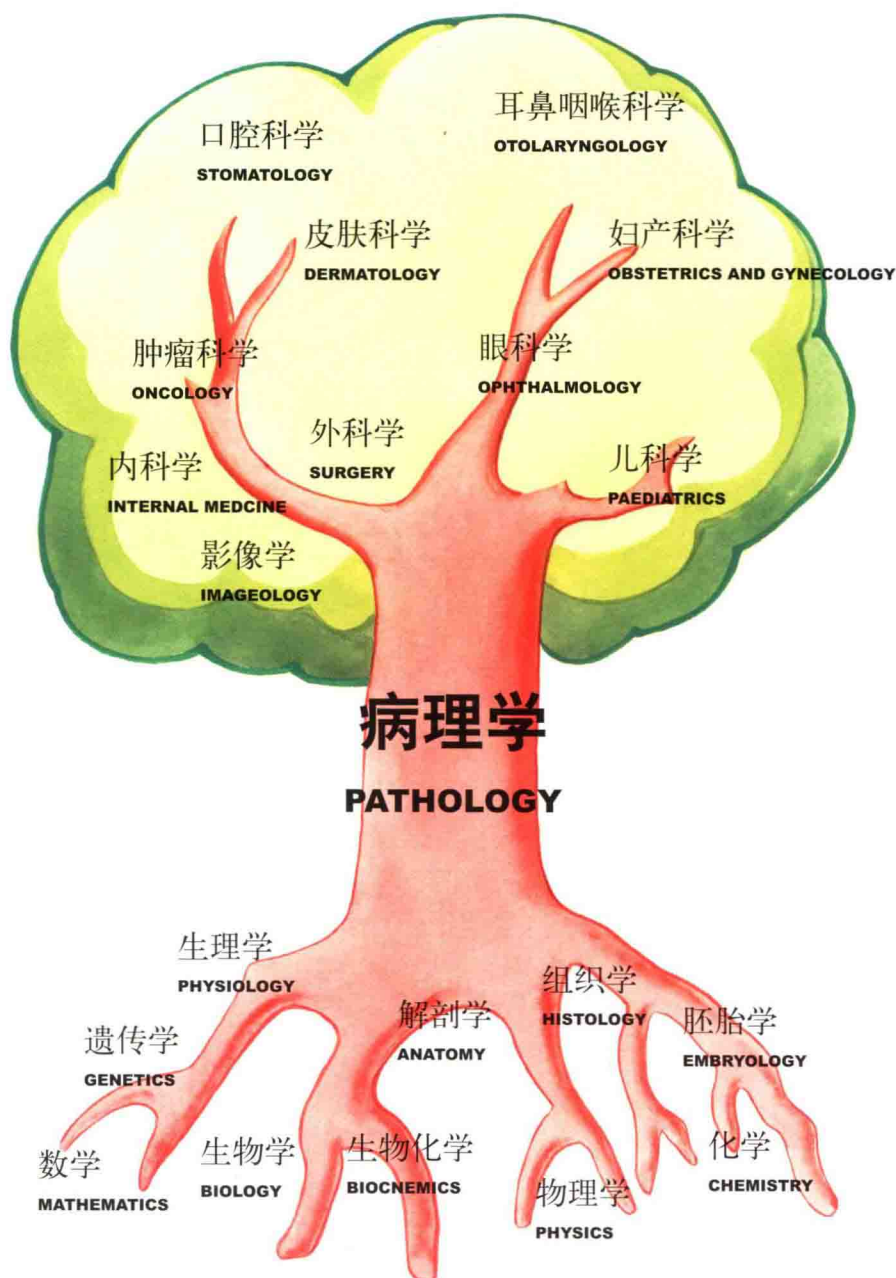

基础医学 BASIC MEDICINE