霍 琨

ATLAS

ATLAS OF HUMAN ANATOMY



 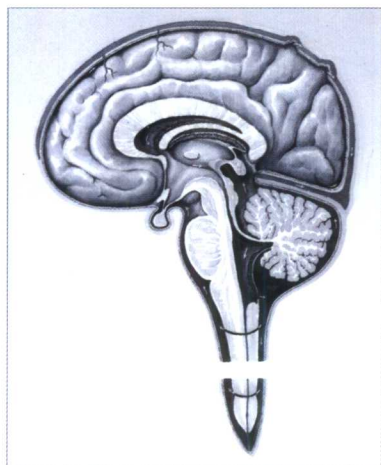  辽宁科学技术出版社

R322-64
H165
2003
C.1



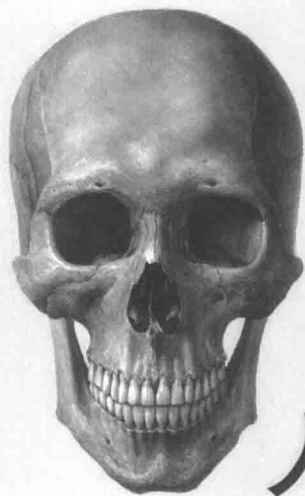

主审 ■ 柏树令 方秀斌
主编 ■ 韩秋生 徐国成 霍 琨

人体解剖学

ATLAS 图谱

HUMAN ANATOMY



辽宁科学技术出版社

中国·沈阳

© 韩秋生, 徐国成, 霍琨 2003

图书在版编目 (CIP) 数据

人体解剖学图谱/韩秋生, 徐国成, 霍琨主编. —沈阳: 辽宁科学技术出版社, 2003.7

ISBN 7-5381-4010-7

I. 人… II. ①韩…②徐…③霍… III. 人体解剖学—图谱
IV. R322-64

中国版本图书馆 CIP 数据核字 (2003) 第 047233 号

人 体 解 剖 学 图 谱			
出版发行: 辽宁科学技术出版社		印 张:	16
地址: 沈阳市和平区十一纬路 25 号		字 数:	320 千字
邮编: 110003		插 页:	4
联系电话: 024-23284360		印 数:	10 001 ~ 20 000
邮购热线: 024-23284502 23284357		出版时间:	2003 年 7 月第 1 版
E-mail: lkzsb@mail.lnpgc.com.cn		印刷时间:	2004 年 1 月第 2 次印刷
http://www.lnkj.com.cn		责任编辑:	宋纯智
印 刷 者: 辽宁美术印刷厂		封面设计:	刘 枫
经 销 者: 各地新华书店		版式设计:	于 浪
幅面尺寸: 190mm × 260mm		责任校对:	东 戈
		定 价:	35.00 元

主 审

柏树令 方秀斌

主 编

韩秋生 徐国成 霍 琨

副主编

丁 炯 金国华 吴爱群 楼新法 祖朝辉

编 绘

(按姓氏笔画为序)

丁 炯	王志斌	王希福	尹维刚	孙 勇
朱永泽	何文智	吴长初	吴爱群	宋吉瑞
张玉和	李 召	李 虹	李文春	杨亚安
邹卫东	孟 镔	武志兵	罗冬梅	金东洙
金国华	祖朝辉	荆永显	倪衡建	徐国成
秦小云	黄绍明	韩 卉	韩秋生	彭福龙
楼新法	熊克仁	谭汉坤	薛 黔	霍 琨

标本制作

王 顺 宋志敏 黎 宪 张宝功 杨跃和

前言

INTRODUCTION

人体解剖学是高等医学院校学生的必修课程。要认识和掌握正常人体的形态和结构,人体解剖学图谱是必不可少的工具书,它能清晰、逼真地展示正常人体的形态和复杂的结构关系。并能指导医学生和医务工作者的学习及临床实践。

近年来,国内外出版了众多的人体解剖学图谱,既有人体标本照相的实体解剖图谱,又有手工绘制的图谱,而且还有从国外引进的图谱。但不是这些图谱价格过高,就是图片质量存在欠缺,给广大医学生的使用带来困难,针对这种情况我们编绘了这部人体解剖学图谱。为了降低成本,本书解剖图全部为黑白水墨手工绘制,采用先进的印刷制版技术,使图片清晰、逼真,确保了本书的物美价廉。

本书是在遵循国内高等医学院校教学大纲的要求,参阅大量国内、外各类图谱资料,并结合我校多年来的教学体会,突出大纲中的重点、难点内

容的基础上编绘而成。

本书共分为五大部分。包括运动系统、内脏学(消化系统、呼吸系统、泌尿系统和生殖系统)、脉管系统、感觉器官、神经和内分泌系统。全书共计489幅解剖图,书中名词以全国自然科学名词审定委员会公布的“人体解剖学名词”为准,并全部采用中英文对照。

本书的编绘得到了中国医科大学各级领导的关心与支持;得到了兄弟院校的大力协助,以及人民卫生出版社具有丰富图谱编辑经验的张之生编审的鼎力支持;在此深表谢意。

由于我们水平所限,难免出现缺点和错误,敬请解剖界同仁和广大读者不吝赐教,以便再版时更正。

编 者

2003年7月于中国医科大学

目录

CONTENTS

运动系统 LOCOMOTOR SYSTEM

1. 人体骨骼 (前面观) The human skeleton (anterior aspect)	2
2. 人体骨骼 (后面观) The human skeleton (posterior aspect)	3
3. 骨的构造 Structure of the bones	4
4. 骨的连结 The osseous joint	4
5. 脊柱 (前面观) The spinal column (anterior aspect)	5
6. 脊柱 (后面观) The spinal column (posterior aspect)	5
7. 脊柱 (外侧面观) The spinal column (lateral aspect)	5
8. 各部椎骨的形态 Features of the individual vertebrae	6
9. 骶骨 (前面观) The sacrum (anterior aspect)	7
10. 尾骨 (前面观) The coccyx (anterior aspect)	7
11. 骶骨 (后面观) The sacrum (posterior aspect)	7
12. 尾骨 (后面观) The coccyx (posterior aspect)	7
13. 椎骨的连结 (正中矢状切面) The intervertebral joints (median sagittal section)	8
14. 椎骨的连结 (前面观) The intervertebral joints (anterior aspect)	8
15. 椎间关节和椎间盘 (水平切面) The intervertebral joint and disc (horizontal section)	8
16. 腰椎 X 线像 (前后位) X-ray of chest (posteroanterior view)	8
17. 腰椎 X 线像 (侧位) X-ray of chest (lateral view)	8
18. 项韧带 (外侧面观) Ligamentum nuchae (lateral aspect)	9
19. 寰枕和寰枢关节 (后面观) The atlantooccipital joint and atlantoaxial joint (posterior aspect)	9
20. 骨性胸廓 (前面观) The osseous thorax (anterior aspect)	9
21. 胸骨 (前面观) The sternum (anterior aspect)	10
22. 胸骨 (侧面观) The sternum (lateral aspect)	10
23. 胸肋关节 (前面观) Sternocostal joint (anterior aspect)	10
24. 肋椎关节 (前面观) Costovertebral joint (anterior aspect)	10
25. 第一肋骨 First rib	10
26. 第七肋骨 Seventh rib	10
27. 颅 (前面观) The skull (anterior aspect)	11
28. 颅的 X 线像 (前后位) X-ray of skull (anteroposterior view)	11
29. 颅 (外侧面观) The skull (lateral aspect)	12
30. 颅的 X 线像 (侧位) X-ray of skull (lateral view)	12
31. 颅底 (内面观) The base of the skull (internal aspect)	13
32. 颅底 (外面观) The base of the skull (external aspect)	14
33. 颅骨 (正中矢状切面) The skull (median sagittal section)	15
34. 颅 (上面观) The skull (superior aspect)	16
35. 颅 (后面观) The skull (posterior aspect)	16

36. 新生儿颅 (前面观) The skull of a newborn infant (anterior aspect)-----	17
37. 新生儿颅 (外侧面观) The skull of a newborn infant (lateral aspect) -----	17
38. 新生儿颅 (上面观) The skull of a newborn infant (superior aspect) -----	18
39. 新生儿颅底 (下面观) The base of skull of a newborn infant (inferior aspect) -----	18
40. 骨性鼻腔外侧壁 The lateral wall of the bony nasal cavity -----	19
41. 骨性鼻腔外侧壁 (示鼻旁窦的开口) The lateral wall of the bony nasal cavity (showing the apertures of the paranasal sinuses)-----	19
42. 颅冠状切面 (前面观) Coronal section of the skull (anterior aspect) -----	20
43. 下颌骨 (外侧面观) The mandible (lateral aspect)-----	20
44. 舌骨 The hyoid bone -----	20
45. 额骨 (前面观) The frontal bone (anterior aspect)-----	21
46. 额骨 (下面观) The frontal bone (inferior aspect)-----	21
47. 筛骨 (上面观) The ethmoid bone (superior aspect) -----	21
48. 筛骨 (后面观) The ethmoid bone (posterior aspect) -----	21
49. 上颌骨 (外面观) The maxilla (external aspect)-----	22
50. 上颌骨 (内面观) The maxilla (internal aspect) -----	22
51. 颞骨 (外面观) The temporal bone (external aspect) -----	22
52. 颞骨 (内面观) The temporal bone (internal aspect)-----	22
53. 颞骨 (下面观) The temporal bone (inferior aspect) -----	23
54. 腭骨 (后面观) The palatine bone (posterior aspect)-----	23
55. 腭骨 (内面观) The palatine bone (internal aspect) -----	23
56. 蝶骨 (前面观) The sphenoid bone (anterior aspect)-----	24
57. 蝶骨 (后面观) The sphenoid bone (posterior aspect) -----	24
58. 枕骨和蝶骨 (上面观) The occipital bone and sphenoid bone (superior aspect)-----	25
59. 颞下颌关节 (外面观) The temporomandibular joint (external aspect) -----	25
60. 颞下颌关节 (矢状切面) The temporomandibular joint (sagittal section) -----	25
61. 锁骨 (上面观) The clavicle (superior aspect) -----	26
62. 肩胛骨 (前面观) The scapula (anterior aspect) -----	26
63. 锁骨 (下面观) The clavicle (inferior aspect) -----	26
64. 肩胛骨 (后面观) The scapula (posterior aspect)-----	26
65. 肱骨 (前面观) The humerus (anterior aspect)-----	27
66. 肱骨 (后面观) The humerus (posterior aspect) -----	27
67. 桡骨和尺骨 (前面观) The radius and ulna (anterior aspect)-----	28
68. 桡骨和尺骨 (后面观) The radius and ulna (posterior aspect) -----	28
69. 手骨 (掌侧面) The bones of the hand (palmar aspect)-----	29
70. 手骨 (背侧面) The bones of the hand (dorsal aspect)-----	29
71. 肩关节 (前面观) The shoulder joint (anterior aspect) -----	30
72. 肩关节 (内面观, 去掉肱骨) The shoulder joint (internal aspect, without humerus) -----	30
73. 肩关节 X 线像 (前后位) X-ray of hip joint (anteroposterior view)-----	30
74. 肩关节 (冠状切面) The shoulder joint (coronal section)-----	31
75. 肘关节 (前面观) The elbow joint (anterior aspect) -----	31
76. 肘关节 X 线像 (前后位) X-ray of elbow joint (anteroposterior view) -----	31
77. 肘关节矢状切面 (示肱尺关节) Sagittal section of the elbow join (showing the humeroulnar joint) -----	32
78. 前臂骨的连结 (前面观) The radioulnar syndesmosis (anterior aspect) -----	32
79. 手关节 (掌面观) The joints of the hand (palmar aspect) -----	33
80. 腕关节 (冠状切面) The joints of the wrist (coronal section) -----	33
81. 腕关节 X 线像 (前后位) X-ray of wrist joint (anteroposterior view) -----	33

82. 髋骨 (内面观) The hip bone (internal aspect)	34
83. 髋骨 (外面观) The hip bone (external aspect)	34
84. 小儿髋骨 (外面观) The hip bone of a child (external aspect)	34
85. 股骨 (前面观) The femur (anterior aspect)	35
86. 股骨 (后面观) The femur (posterior aspect)	35
87. 髌骨 (前面观) The patella (anterior aspect)	36
88. 髌骨 (后面观) The patella (posterior aspect)	36
89. 胫骨和腓骨 (前面观) The tibia and fibula (anterior aspect)	36
90. 胫骨和腓骨 (后面观) The tibia and fibula (posterior aspect)	36
91. 足骨 (背面观) Bones of the foot (dorsal aspect)	37
92. 足骨 (跖面观) Bones of the foot (plantar aspect)	37
93. 骨盆的韧带 (前面观和后面观) The ligaments of the pelvis (anterior aspect and posterior aspect)	38
94. 骨盆 (上面观) The pelvis (superior aspect)	38
95. 骨盆 (正中矢状切面) The pelvis (median sagittal section)	39
96. 骨盆 X 线像 (前后位) X-ray of pelvis (anteroposterior view)	39
97. 髋关节 (前面观) The hip joint (anterior aspect)	40
98. 髋关节 (后面观) The hip joint (posterior aspect)	40
99. 髋关节 X 线像 (前后位) X-ray of hip joint (anteroposterior view)	40
100. 切开关节囊 (示髋关节腔内面) The opened articular capsule (showing the internal surface of the hip joint cavity)	41
101. 髋关节 (冠状切面) The hip joint (coronal section)	41
102. 膝关节 (前面观) The knee joint (anterior aspect)	41
103. 膝关节 (后面观) The knee joint (posterior aspect)	41
104. 切开关节囊前部 (示膝关节腔内面) The anterior aspect of the opened articular capsule (showing the internal surface of the knee joint cavity)	42
105. 膝关节半月板和交叉韧带 (上面观) The articular meniscus and cruciate ligament of the knee joint (superior aspect)	42
106. 膝关节前面观 (切除关节囊) The anterior aspect of the knee joint (without the articular capsule)	42
107. 膝关节后面观 (切除关节囊) The posterior aspect of the knee joint (without the articular capsule)	42
108. 小腿骨连结 (前面观) The tibiofibular syndesmosis (anterior aspect)	43
109. 足关节 (切面) The joints of foot (section)	43
110. 距小腿关节和足关节 (外侧面观) The talocrural joint and the joints of foot (lateral aspect)	44
111. 足关节 (下面观) The joints of foot (inferior aspect)	44
112. 踝和足的 X 线像 (内斜位) X-ray of ankle and foot (medial oblique view)	44
113. 全身肌肉 (前面观) Muscles of the whole body (anterior aspect)	45
114. 全身肌肉 (后面观) Muscles of the whole body (posterior aspect)	46
115. 头颈肌 (前面观) Muscles of the head and neck (anterior aspect)	47
116. 头颈肌的浅层 (外侧面观) Superficial layer of the muscles of the head and neck (lateral aspect)	48
117. 头颈肌的深层 (外侧面观) Deep layer of muscles of the head and neck (lateral aspect)	49
118. 颈深肌群 (前面观) Deep cervical muscle group (anterior aspect)	50
119. 胸部肌深层 (前面观) Muscles of the deep layer of the thorax (anterior aspect)	50
120. 胸前壁 (内面观) The anterior thoracic wall (internal aspect)	51
121. 胸后壁 (内面观) The posterior thoracic wall (internal aspect)	51
122. 腹前外侧壁肌 (前面观) Muscles of the anterolateral abdominal wall (anterior aspect)	52
123. 腹后壁肌及膈 (前面观) Muscles of the posterior abdominal wall and the diaphragm (anterior aspect)	52
124. 腹壁的层次 The layers of the abdominal wall	53

125. 腹前壁的内面 The internal aspect of the anterior abdominal wall-----	54
126. 腹股沟区 (1) Inguinal region (1) -----	55
127. 腹股沟区 (2) Inguinal region (2) -----	55
128. 腹股沟区 (3) Inguinal region (3) -----	56
129. 腹股沟区 (4) Inguinal region (4) -----	56
130. 腹股沟三角 (内面观) Inguinal triangle (internal aspect) -----	56
131. 背部肌肉 (1) Muscles of the back (1) -----	57
132. 背部肌肉 (2) Muscles of the back (2) -----	58
133. 膈 (上面观) The diaphragm (superior aspect) -----	59
134. 膈 (下面观) The diaphragm (inferior aspect) -----	59
135. 上肢肌 (前面观) (1) Muscles of the upper limb (anterior aspect) (1) -----	60
136. 上肢肌 (前面观) (2) Muscles of the upper limb (anterior aspect) (2) -----	60
137. 上肢肌 (外侧面观) Muscles of the upper limb (lateral aspect) -----	61
138. 上肢肌 (后面观) (1) Muscles of the upper limb (posterior aspect) (1) -----	61
139. 上肢肌 (后面观) (2) Muscles of the upper limb (posterior aspect) (2) -----	62
140. 手掌侧肌 (1) Palmar muscles of the hand (1) -----	63
141. 手掌侧肌 (2) Palmar muscles of the hand (2) -----	63
142. 手掌侧肌 (3) Palmar muscles of the hand (3) -----	64
143. 手背侧肌 (1) Dorsal muscles of the hand (1) -----	64
144. 手背侧肌 (2) Dorsal muscles of the hand (2) -----	65
145. 手掌侧腱鞘 The tendinous sheaths of the palmar side of the hand -----	65
146. 手背侧腱鞘 The tendinous sheaths of the dorsal side of the hand -----	65
147. 下肢肌深层 (前面观) Deep layer of the muscles of the lower limb (anterior aspect) -----	66
148. 下肢肌深层 (后面观) Deep layer of the muscles of the lower limb (posterior aspect) -----	66
149. 下肢肌 (外侧面观) Muscles of the lower limb (lateral aspect) -----	67
150. 足底肌 (1) Plantar muscles (1) -----	68
151. 足底肌 (2) Plantar muscles (2) -----	68
152. 足腱鞘 (内侧面观) The tendinous sheaths of the foot (medial aspect) -----	69
153. 足腱鞘 (外侧面观) The tendinous sheaths of the foot (lateral aspect) -----	69
154. 男性会阴肌 Male perineal muscles -----	70
155. 女性会阴肌 Female perineal muscles -----	70

内脏学 SPLANCHNOLOGY

156. 消化系统全貌 General arrangement of the alimentary system -----	72
157. 口腔的结构 (1) Structure of the oral cavity (1) -----	73
158. 口腔的结构 (2) Structure of the oral cavity (2) -----	73
159. 牙的构造 (模式图) The structure of tooth (schema chart) -----	74
160. 上颌恒牙的排列 (下面观) Arrangement of the permanent teeth of maxilla (inferior aspect) -----	74
161. 下颌恒牙的排列 (上面观) Arrangement of the permanent teeth of mandible (superior aspect) -----	74
162. 恒牙 (外面观) The permanent teeth (external aspect) -----	75
163. 乳牙 (外面观) The deciduous teeth (external aspect) -----	75
164. 舌 (冠状切面) The tongue (coronal section) -----	75
165. 舌 (正中矢状切面) The tongue (median sagittal section) -----	75
166. 腮腺、下颌下腺和舌下腺 The parotid gland, submandibular gland and sublingual gland -----	76
167. 腮腺、下颌下腺和舌下腺 (内面观) The parotid gland, submandibular gland and sublingual gland (internal aspect) -----	76

168. 咽与鼻、口、喉的交通 Connection of the pharynx and nose, mouth, larynx	77
169. 咽腔 (后面观) The pharyngeal cavity (posterior aspect)	78
170. 咽肌 (内面观) The pharyngeal muscles (internal aspect)	78
171. 咽肌 (外侧面观) The pharyngeal muscles (lateral aspect)	79
172. 咽肌 (后面观) The pharyngeal muscles (posterior aspect)	79
173. 食管的位置及毗邻 Position and relations of the esophagus	80
174. 胃的肌肉 The gastric muscles	80
175. 胃腔 The gastric lumen	80
176. 食管 X 线像 (斜位) X-ray of esophagus (oblique view)	80
177. 胃 X 线像 (前后位) X-ray of stomach (anteroposterior view)	80
178. 十二指肠及毗邻 (前面观) The duodenum and its relations (anterior aspect)	81
179. 空肠 The jejunum	81
180. 回肠 The ileum	81
181. 小肠和大肠 (前面观) The small intestine and the large intestine (anterior aspect)	82
182. 盲肠和阑尾 The cecum and vermiform appendix	82
183. 回盲部 (内面观) The ileocecal part (internal aspect)	82
184. 大肠、小肠 X 线像 (前后位) X-ray of small and large intestines (anteroposterior view)	82
185. 直肠 (冠状切面) The rectum (coronal section)	83
186. 直肠和肛管的肌肉 Muscles of the rectum and the anal canal	83
187. 肛门括约肌 (冠状切面) The anal sphincter (coronal section)	83
188. 肝 (前面观) The liver (anterior aspect)	84
189. 肝 (后面观) The liver (posterior aspect)	84
190. 肝 (上面观) The liver (superior aspect)	85
191. 肝 (下面观) The liver (inferior aspect)	85
192. 输胆管道及开口 (前面观) The bile passage and its openings (anterior aspect)	86
193. 呼吸系全貌 General arrangement of respiratory system	86
194. 鼻旁窦的开口 The openings of paranasal sinuses	87
195. 甲状软骨 (侧面观) The thyroid cartilage (lateral aspect)	87
196. 杓状软骨和小角软骨 (前面观) The arytenoid and corniculate (anterior aspect)	87
197. 环状软骨 (侧面观) The cricoid cartilage (lateral aspect)	87
198. 喉软骨和韧带 (前面观) The cartilages and ligaments of larynx (anterior aspect)	88
199. 喉软骨和韧带 (后面观) The cartilages and ligaments of larynx (posterior aspect)	88
200. 喉软骨和韧带 (外侧面观) The cartilages and ligaments of larynx (lateral aspect)	89
201. 喉肌 (外侧面观) Muscles of the larynx (lateral aspect)	89
202. 喉腔 (后面观) The laryngeal cavity (posterior aspect)	90
203. 喉腔冠状切面 (后面观) Coronal section through the laryngeal cavity (posterior aspect)	90
204. 气管和肺段支气管 The trachea and segmental bronchi	91
205. 右肺 (前面观) Right lung (anterior aspect)	92
206. 右肺 (内侧面观) Right lung (medial aspect)	92
207. 左肺 (前面观) Left lung (anterior aspect)	92
208. 左肺 (内侧面观) Left lung (medial aspect)	92
209. 支气管肺段 (前面观) The bronchopulmonary segments (anterior aspect)	93
210. 支气管肺段 (后面观) The bronchopulmonary segments (posterior aspect)	93
211. 支气管肺段 (左外侧面观) The bronchopulmonary segments (left lateral aspect)	94
212. 支气管肺段 (右外侧面观) The bronchopulmonary segments (right lateral aspect)	94
213. 支气管肺段 (左内侧面观) The bronchopulmonary segments (left medial aspect)	94

214. 支气管肺段 (右内侧面观) The bronchopulmonary segments (right medial aspect)	94
215. 肺和胸膜 (前面观) The lungs and the pleura (anterior aspect)	95
216. 纵隔 (左外侧面观) The mediastinum (left lateral aspect)	96
217. 纵隔 (右外侧面观) The mediastinum (right lateral aspect)	97
218. 男性泌尿生殖系统全貌 General arrangement of the male urogenital system	98
219. 右肾 (前面观) The right kidney (anterior aspect)	98
220. 右肾 (后面观) The right kidney (posterior aspect)	98
221. 肾和输尿管的体表投影 The surface projection of the kidneys and ureters	99
222. 肾窦及其结构 The renal sinus and its structures	99
223. 肾的冠状切面 (后面观) The coronal section of the kidney (posterior aspect)	99
224. 肾段和肾段动脉 (前面观) The renal segments and the segmental arteries (anterior aspect)	100
225. 肾段和肾段动脉 (后面观) The renal segments and the segmental arteries (posterior aspect)	100
226. 肾的位置和毗邻 (前面观) The position of the kidneys and their relations (anterior aspect)	100
227. 腹后壁 (示肾和输尿管) Posterior abdominal wall (showing the kidneys and the ureters)	101
228. 肾的位置和毗邻 (后面观) The position of kidneys and their relations (posterior aspect)	101
229. 肾盂 X 线像 (前后位) X-ray of renal pelvis (anteroposterior view)	101
230. 睾丸、附睾及其被膜 (外侧面观) The testis, epididymis and their capsule (lateral aspect)	102
231. 睾丸、附睾的内部结构 Internal structures of the testis and the epididymis	102
232. 膀胱、前列腺及精囊腺 (后面观) The urinary bladder, prostate and seminal vesicles (posterior aspect)	103
233. 膀胱底及男性尿道前列腺部 (内面观) The fundus of bladder and the prostatic part of the male urethra (internal aspect)	103
234. 阴茎的海绵体 (1) Cavernous bodies of the penis (1)	103
235. 阴茎的海绵体 (2) Cavernous bodies of the penis (2)	103
236. 阴茎体横切面 Transverse section through body of the penis	103
237. 男性盆腔 (正中矢状切面) Male pelvic cavity (median sagittal section)	104
238. 女性盆腔 (正中矢状切面) Female pelvic cavity (median sagittal section)	104
239. 女性盆腔器官 (上面观) Female pelvic organs (superior aspect)	105
240. 女性内生殖器 (冠状切面) Female internal genital organs (coronal section)	105
241. 女性外生殖器 Female external genital organs	106
242. 前庭球和前庭大腺 The bulb of vestibule and the greater vestibular gland	106
243. 男性会阴分区 The divisions of the male perineum	106
244. 女性会阴分区 The divisions of the female perineum	106
245. 女性乳房 (前面观) Female mamma (anterior aspect)	107
246. 女性乳房 (矢状切面) Female mamma (sagittal section)	107
247. 男性盆腔 (冠状切面) Male pelvic cavity (coronal section)	108
248. 女性盆腔 (冠状切面) Female pelvic cavity (coronal section)	108
249. 小网膜和大网膜 Lesser omentum and greater omentum	109
250. 女性腹腔 (正中矢状切面) Female abdominal cavity (median sagittal section)	109
251. 小网膜和胃 The lesser omentum and stomach	110
252. 网膜囊 (1) The omental bursa (1)	110
253. 网膜囊 (2) The omental bursa (2)	111
254. 网膜囊 (3) The omental bursa (3)	111
255. 大肠及腹后壁腹膜的配布 The large intestine and distribution of the peritoneum on the posterior abdominal wall	112
256. 腹后壁腹膜的配布 (示系膜根) Distribution of the peritoneum on the posterior abdominal wall (showing the radix of mesentery)	112

脉管系统 VASCULAR SYSTEM

257. 心包及毗邻器官 Pericardium and its adjacent organs	114
258. 心脏的位置和毗邻 Position and relations of the heart	115
259. 胸部 X 线像 (后前位) posteroanterior view	115
260. 胸部 X 线像 (侧位) lateral view	115
261. 心脏的外形和血管 (前面观) Outline form of the heart and its blood vessels (anterior aspect)	116
262. 心脏的外形和血管 (后面观) Outline form of the heart and its blood vessels (posterior aspect)	116
263. 右心房 (内面观) The right atrium (internal aspect)	117
264. 右心室 (内面观) The right ventricle (internal aspect)	117
265. 左心房和左心室 (内面观) The left atrium and left ventricle (internal aspect)	118
266. 左心室 (内面观) The left ventricle (internal aspect)	118
267. 心脏的瓣膜 (上面观) Cardiac valves (superior aspect)	119
268. 房间隔和室间隔 (切面) Interatrial septum and interventricular septum (section)	119
269. 心脏传导系统 (右内面观) Conducting system of the heart (right internal aspect)	120
270. 心脏传导系统 (左内面观) Conducting system of the heart (left internal aspect)	120
271. 心包腔 (1) The pericardial cavity (1)	121
272. 心包腔 (2) The pericardial cavity (2)	121
273. 肺根 (前面观) Root of the lung (anterior aspect)	122
274. 肺根 (后面观) Roots of the lungs (posterior aspect)	122
275. 肺循环的血管 (模式图) Vessels of pulmonary circulation (diagram)	122
276. 主动脉弓分支和后纵隔的结构 (前面观) The branches of the aortic arch and structures of posterior mediastinum (anterior aspect)	123
277. 头、颈部的动脉 Arteries of the head and neck	124
278. 腋窝的动脉 Arteries of the axillary fossa	124
279. 上肢的动脉 (前面观) Arteries of the upper limb (anterior aspect)	125
280. 上肢的动脉 (后面观) Arteries of the upper limb (posterior aspect)	125
281. 右手掌面的动脉 (浅层) Arteries of the palm of right hand (superficial layer)	126
282. 右手掌面的动脉 (深层) Arteries of the palm of right hand (deep layer)	126
283. 胸主动脉、腹主动脉及其分支 Thoracic aorta and abdominal aorta and their branches	127
284. 腹腔干及其分支 (1) Celiac trunk and its branches (1)	128
285. 腹腔干及其分支 (2) Celiac trunk and its branches (2)	128
286. 肠系膜上动脉及其分支 The superior mesenteric artery and its branches	129
287. 肠系膜下动脉及其分支 The inferior mesenteric artery and its branches	129
288. 男性盆腔的动脉 (正中矢状切面) Arteries of the male pelvic cavity (median sagittal section)	130
289. 女性盆腔的动脉 (正中矢状切面) Arteries of the female pelvic cavity (median sagittal section)	130
290. 直肠和肛管的血管 Blood vessels of rectum and anal canal	131
291. 男性会阴部的动脉 Arteries of the male perineum	132
292. 女性会阴部的动脉 Arteries of the female perineum	132
293. 下肢的动脉 (前面观) Arteries of the lower limb (anterior aspect)	133
294. 下肢的动脉 (后面观) Arteries of the lower limb (posterior aspect)	133
295. 足背的动脉 Arteries of the dorsum of foot	134
296. 足底的动脉 Plantar arteries	134
297. 头、颈部的静脉 Veins of head and neck	135
298. 颅内、外静脉的交通 Communications between intracranial and extracranial veins	136
299. 手背的浅静脉 Superficial veins of the back of hand	137
300. 上肢的浅静脉 Superficial veins of the upper limb	137

301. 上、下腔静脉及其属支 Superior vena cava, inferior vena cava and their tributaries	138
302. 胸、腹壁的浅静脉 Superficial veins of the thoracic and abdominal wall	138
303. 肝门静脉及其属支 Hepatic portal vein and its tributaries	139
304. 肝门静脉和门腔静脉吻合 Hepatic portal vein and portacaval anastomosis	140
305. 大隐静脉 The great saphenous vein	141
306. 小隐静脉 The small saphenous vein	141
307. 体腔后壁淋巴结和淋巴导管 Lymph nodes and lymphatic ducts of the posterior wall of the coelom	142
308. 颈部浅层淋巴 Superficial cervical lymph	143
309. 颈部深层淋巴 Deep cervical lymph	144
310. 腋窝、乳腺的淋巴管和淋巴结 The lymphatic vessels and the lymph nodes of the axilla and the mammary glands	145
311. 气管、支气管和肺部的淋巴结 Lymph nodes of the trachea, the bronchi and the lungs	145
312. 胸骨旁淋巴结 The parasternal lymph nodes	145
313. 胃的淋巴 (前面观) Lymph of stomach (anterior aspect)	146
314. 胃的淋巴 (后面观) Lymph of stomach (posterior aspect)	146
315. 结肠的淋巴 Lymph of colon	147
316. 腹膜后隙的淋巴 The lymph of the retroperitoneal space	148
317. 女性生殖器的淋巴管和淋巴结 (1) The lymphatic vessels and lymph nodes of the female genital organs (1)	149
318. 女性生殖器的淋巴管和淋巴结 (2) The lymphatic vessels and lymph nodes of the female genital organs (2)	149
319. 上肢浅部淋巴管和淋巴结 Superficial lymphatic vessels and lymph nodes of upper limb	150
320. 上肢深部淋巴管和淋巴结 Deep lymphatic vessels and lymph nodes of upper limb	150
321. 下肢浅部淋巴管和淋巴结 Superficial lymphatic vessels and lymph nodes of lower limb	151
322. 腹股沟深部淋巴结 Deep inguinal lymph nodes	151
323. 脾 (膈面) Spleen (diaphragmatic surface)	152
324. 脾 (脏面) Spleen (visceral surface)	152

感觉器官 SENSATIVE ORGANS

325. 眼球水平切面 (模式图) Horizontal section of the eyeball (diagram)	154
326. 眼球前部水平切面 (虹膜、睫状体、晶状体切面) Horizontal section of the anterior part of the eyeball (section through iris, ciliary body and lens)	154
327. 眼球前部 (内面观) Anterior part of the eyeball (internal aspect)	155
328. 眼球后部 (内面观) Posterior part of the eyeball (internal aspect)	155
329. 右侧泪器 (前面观) Right lacrimal apparatus (anterior aspect)	156
330. 眼球外肌 (外侧面观) The ocular muscles (lateral aspect)	156
331. 右侧眼球及眶矢状切面 Sagittal section through the right eyeball and orbital cavity	157
332. 眼球外肌 (上面观) Extraocular muscles (superior aspect)	157
333. 眼的动脉 Arteries of eye	158
334. 眼球的血管 Blood vessels of eyeball	158
335. 前庭蜗器 (切面) Vestibulocochlear organ (section)	159
336. 右侧鼓膜 (外侧面观) Right tympanic membrane (lateral aspect)	159
337. 右侧听小骨 Right auditory ossicles	159
338. 右侧鼓室 (内侧壁) Right tympanic cavity (medial walls)	160
339. 右侧鼓室 (外侧壁) Right tympanic cavity (lateral walls)	160

340. 矢状窦、横窦和乙状窦的体表投影 The surface projection of the sagittal sinus, transverse sinus and the sigmoid sinus-----	161
341. 乳突、乙状窦和面神经的关系 Relations among the mastoid process, sigmoid sinus and the facial nerve-----	161
342. 右侧骨迷路和膜迷路 (前外侧观) Right bony labyrinth and membranous labyrinth (anterior lateral aspect)-----	162
343. 右侧骨迷路内腔 Internal cavity of the right osseous labyrinth-----	162

神经和内分泌系统 NERVOUS AND ENDOCRINE SYSTEMS

344. 神经系统概观 General view of the nervous system-----	164
345. 神经元的类型 Types of the neuron-----	165
346. 神经元的结构 (电镜模式图) Structure of the neuron (electron microscopic diagram)-----	165
347. 脊髓颈段横切面 Transverse section through cervical segment of spinal cord-----	166
348. 脊髓的细胞构筑分层 Cytoarchitectonic layers of the spinal cord-----	166
349. 脊髓的被膜 (后面观) Capsules of spinal cord (posterior aspect)-----	167
350. 脊髓的动脉 Arteries of spinal cord-----	167
351. 脊髓的血管 Blood vessels of spinal cord-----	168
352. 脊髓的静脉 Veins of spinal cord-----	168
353. 脑底面 Basal surface of the brain-----	169
354. 脑 (外侧观) Brain (lateral aspect)-----	170
355. 脑 (内侧观) Brain (medial aspect)-----	170
356. 脑干 (腹侧面观) Brain stem (ventral aspect)-----	171
357. 脑干 (背面观) Brain stem (dorsal aspect)-----	171
358. 延髓尾侧部水平切面 (经锥体交叉) Horizontal section of the caudal part of the medulla oblongata (through the pyramidal decussation)-----	172
359. 延髓水平切面 (经内侧丘系交叉) Horizontal section of the medulla oblongata (through the decussation of the medial lemniscus)-----	172
360. 延髓水平切面 (经橄榄中部) Horizontal section of the medulla oblongata (through the middle part of the olive)-----	173
361. 延髓水平切面 (经橄榄上部) Horizontal section of the medulla oblongata (through the superior part of the olive)-----	173
362. 脑桥水平切面 (经脑桥中、下部) Horizontal section of the pons (through the middle, inferior part of the pons)-----	174
363. 脑桥水平切面 (经脑桥中部) Horizontal section of the pons (through the middle part of the pons)-----	174
364. 脑桥水平切面 (经脑桥上部) The horizontal section of the pons (through the superior part of pons)-----	175
365. 中脑水平切面 (经下丘) The horizontal section of midbrain (through the inferior colliculus)-----	175
366. 中脑水平切面 (经上丘颅侧部) The horizontal section of midbrain (through the cranial part of superior colliculus)-----	176
367. 中脑上端与间脑之间水平切面 (经后连合) The horizontal section between mesencephalic superior extremity and diencephalon (through posterior commissure)-----	176
368. 小脑 (上面观) Cerebellum (superior aspect)-----	177
369. 小脑 (下面观) Cerebellum (inferior aspect)-----	177
370. 小脑深核 Deep cerebellar nucleus-----	178
371. 间脑 (内侧观) Diencephalon (medial aspect)-----	178
372. 间脑 (后上面观) Diencephalon (posteriosuperior aspect)-----	179
373. 间脑冠状切面 (乳头体平面) Coronal section of diencephalon (level of the mammillary body)-----	179
374. 下丘脑 (下面观) Hypothalamus (inferior aspect)-----	179

375. 大脑半球内面的沟回 Gyri and sulci of medial surface of the cerebral hemisphere	180
376. 大脑岛叶的沟回 Sulci and gyri of cerebral insula	180
377. 脑的水平切面 Horizontal section of the brain	181
378. 脑的冠状切面 Coronal section of the brain	181
379. 大脑的动脉 (内侧面观) Cerebral arteries (medial aspect)	182
380. 大脑的动脉 (外侧面观) Cerebral arteries (lateral aspect)	182
381. 脑底部的动脉 Arteries at the base of the brain	183
382. 大脑中动脉的皮质支和中央支 The cortical and median branches of the middle cerebral artery	184
383. 大脑的深静脉 (上面观) The deep cerebral veins (superior aspect)	184
384. 大脑表面的静脉和上矢状窦 Veins of cerebral surface and superior sagittal sinus	185
385. 蛛网膜及蛛网膜粒 (上面观) Arachnoid mater and granulations (superior aspect)	185
386. 大脑表面的静脉 (外侧面观) Superficial veins of cerebrum (lateral aspect)	185
387. 脑室铸型 (上面观) Cast form of the cerebral ventricle (superior aspect)	186
388. 脑室铸型 (侧面观) Cast form of the cerebral ventricle (lateral aspect)	186
389. 侧脑室 (上面观) Lateral ventricle (superior aspect)	186
390. 硬脑膜、硬脑膜窦和脑神经 Cerebral dura mater, sinuses of dura mater and cranial nerves	187
391. 硬脑膜及硬脑膜静脉窦 Cerebral dura mater and venous sinuses of cerebral dura mater	187
392. 脑脊液循环 (模式图) Cerebrospinal fluid circulation (diagram)	188
393. 脊神经的后支 Posterior branches of spinal nerves	189
394. 颈神经丛的皮支 Cutaneous branches of cervical plexus	190
395. 颈部浅层神经 Nerves of the superficial layer of the neck	190
396. 颈部深层神经 Nerves of the deep layer of the neck	191
397. 臂丛及毗邻 (1) Brachial plexus and its relations (1)	191
398. 臂丛及毗邻 (2) Brachial plexus and its relations (2)	192
399. 上肢的皮神经 (前面观) Cutaneous nerves of upper limb (anterior aspect)	193
400. 上肢的皮神经 (后面观) Cutaneous nerves of upper limb (posterior aspect)	193
401. 腋窝的神经及其毗邻 (1) Nerves of axillary fossa and their neighbours (1)	194
402. 腋窝的神经及其毗邻 (2) Nerves of axillary fossa and its neighbours (2)	194
403. 臂部的神经 (前面观) (1) Nerves of the arm (anterior aspect) (1)	195
404. 臂部的神经 (前面观) (2) Nerves of the arm (anterior aspect) (2)	195
405. 臂部的神经 (后面观) Nerves of the arm (posterior aspect)	196
406. 臂部的神经 (外侧面观) Nerves of the arm (lateral aspect)	196
407. 肘窝的神经 (1) Nerves of cubital fossa (1)	197
408. 肘窝的神经 (2) Nerves of cubital fossa (2)	197
409. 肘窝的神经 (3) Nerves of cubital fossa (3)	198
410. 肘窝的神经 (内侧面观) Nerves of cubital fossa (medial aspect)	198
411. 前臂的神经 (前面观) (1) Nerves of the forearm (anterior aspect) (1)	199
412. 前臂的神经 (前面观) (2) Nerves of the forearm (anterior aspect) (2)	199
413. 前臂的神经 (前面观) (3) Nerves of the forearm (anterior aspect) (3)	200
414. 前臂的神经 (前面观) (4) Nerves of the forearm (anterior aspect) (4)	200
415. 手部神经及血管的体表投影 Surface projection of the nerves and blood vessels of the hand	201
416. 手掌侧的神经及血管 Nerves and blood vessels of the palm of the hand	201
417. 手背部的神经及其毗邻结构 (1) The nerves and neighboring structures of the dorsum of the hand (1)	202
418. 手背部的神经及其毗邻结构 (2) The nerves and adjacent structures of the dorsum of the hand (2)	202
419. 肋间神经及其分布 Intercostal nerves and their distribution	203
420. 胸神经前支的配布 Distribution of anterior branches of thoracic nerves	203
421. 腰丛和骶丛 Lumbar plexus and sacral plexus	204

422. 骶尾丛及其毗邻结构 Sacrococcygeal plexus and its neighbours	204
423. 下肢的皮神经和节段分布 (前面观) Cutaneous nerves and segmental distributions of the lower limb (anterior view)	205
424. 下肢的皮神经和节段分布 (后面观) Cutaneous nerves and segmental distributions of the lower limb (posterior view)	205
425. 下肢的神经 (前面观) Nerves of the lower limb (anterior aspect)	206
426. 下肢的神经 (后面观) Nerves of the lower limb (posterior aspect)	206
427. 股前部神经及其毗邻结构 (1) Nerves of the anterior aspect of the thigh and their adjacent structures (1)	207
428. 股前部神经及其毗邻结构 (2) Nerves of the anterior aspect of the thigh and their adjacent structures (2)	207
429. 臀部和股后部神经及其毗邻结构 The gluteal region and nerves of the posterior aspect of the thigh and its adjacent structures	208
430. 小腿前部神经及其毗邻结构 (1) Nerves of the anterior aspect of the leg and their adjacent structures (1)	209
431. 小腿前部神经及其毗邻结构 (2) Nerves of the anterior aspect of the leg and their adjacent structures (2)	209
432. 小腿后部神经及其毗邻结构 (1) Nerves of the posterior aspect of the leg and their adjacent structures (1)	210
433. 小腿后部神经及其毗邻结构 (2) Nerves of the posterior aspect of the leg and their adjacent structures (2)	210
434. 足背部的神经及静脉 Nerves and veins of the dorsum of the foot	211
435. 足背部的神经及动脉 Nerves and arteries of the dorsum of the foot	211
436. 足底部的神经及血管 (1) Nerves and blood vessels of the sole of the foot (1)	212
437. 足底部的神经及血管 (2) Nerves and blood vessels of the sole of the foot (2)	212
438. 男性会阴部的神经及其毗邻结构 Nerves in the male perineum and their adjacent structures	213
439. 女性会阴部的神经及其毗邻结构 Nerves in the female perineum and their adjacent structures	213
440. 右臂近侧 1/3 横切面 (A) The transverse section through the proximal 1/3 of the right arm (A)	214
441. 右臂中 1/3 横切面 (B) The transverse section through the middle 1/3 of the right arm (B)	214
442. 右臂远侧 1/3 横切面 (C) The transverse section through the distal 1/3 of the right arm (C)	214
443. 右前臂近侧 1/3 横切面 (A) The transverse section through the proximal 1/3 of right forearm (A)	215
444. 右前臂中 1/3 横切面 (B) The transverse section through the middle 1/3 of right forearm (B)	215
445. 右前臂远侧 1/3 横切面 (C) The transverse section through the distal 1/3 of right forearm (C)	215
446. 右大腿近侧 1/3 横切面 (A) The transverse section through the proximal 1/3 of the right thigh (A)	216
447. 右大腿中 1/3 横切面 (B) The transverse section through the middle 1/3 of the right thigh (B)	216
448. 右大腿远侧 1/3 横切面 (C) The transverse section through the distal 1/3 of the right thigh (C)	216
449. 右小腿近侧 1/3 横切面 (A) The transverse section through the proximal 1/3 of the right leg (A)	217
450. 右小腿中 1/3 横切面 (B) The transverse section through the middle 1/3 of the right leg (B)	217
451. 右小腿远侧 1/3 横切面 (C) The transverse section through the distal 1/3 of the right leg (C)	217
452. 十二对脑神经出颅部位 The inlet and exit points of the 12 pairs of cranial nerves	218
453. 鼻腔内的神经 Nerves in the nasal cavity	218
454. 眶腔内的神经 (上面观) Nerves in the orbit (superior aspect)	219
455. 眶腔内的神经 (外侧面观) Nerves in the orbit (lateral aspect)	219
456. 三叉神经及其分支 (1) The trigeminal nerve and its branches (1)	220
457. 三叉神经及其分支 (2) The trigeminal nerve and its branches (2)	221
458. 三叉神经的纤维成分及其分布 (模式图) Fiber compositions and distribution of the trigeminal nerve (diagram)	222
459. 下颌神经的分支和下颌下神经节 Branches of the mandibular nerve and submandibular ganglion	223
460. 面神经的分支及其毗邻结构 Branches and adjacent structures of the facial nerve	224
461. 面神经的纤维成分及其分布 (模式图) Fiber compositions and distribution of the facial nerve (diagram)	225
462. 睫状神经节、翼腭神经节、耳神经节及下颌下神经节和脑神经 Ciliary ganglion, pterygopalatine ganglion, otic ganglion, submandibular ganglion and cranial nerves	226
463. 前庭蜗神经和面神经 (模式图) Vestibulocochlear nerve and facial nerve (diagram)	227

464. 舌咽神经的纤维成分及其分布 Fiber composition and distribution of the glossopharyngeal nerve -----	227
465. 舌咽神经、迷走神经、副神经和舌下神经 Glossopharyngeal nerve, vagus nerve, accessory nerve and hypoglossal nerve -----	228
466. 左、右迷走神经颈胸部的分支 (后面观) Cervicothoracic branches of left and right vagus nerves (posterior aspect) -----	229
467. 迷走神经的纤维成分及其分布 (模式图) Fiber compositions and distribution of the vagus nerve (diagram) -----	230
468. 胸部自主神经 Autonomic nerves of the thorax -----	231
469. 腹、盆部的自主神经丛和节 Plexuses and ganglia of autonomic nerves in abdomen and pelvis -----	231
470. 躯干、四肢痛、温、触觉传导路 The pain, thalpotic and pselaphesic conductive pathways of the trunk and limbs -----	232
471. 头面部痛、温、触觉传导路 Pathways of pain, thalposis, tactile sensation of head and face -----	232
472. 躯干、四肢本体感觉和精细触觉传导路 The proprioception and refined tactile sensation pathway of trunk and limbs -----	233
473. 传向小脑的本体感觉传导路 Pathway of the proprioceptive sensibility conducting to the cerebellum -----	233
474. 视觉传导路 The visual pathway -----	234
475. 听觉传导路 The auditory pathway -----	234
476. 嗅觉传导路 The olfactory pathway -----	235
477. 平衡觉传导路 The pathway of the equilibrium sense -----	235
478. 锥体系 (皮质脊髓束) The pyramidal system (corticospinal tract) -----	236
479. 锥体系 (皮质核束) The pyramidal system (corticobulbar tract) -----	236
480. 锥体外系 (纹状体—苍白球系) Extrapyramidal system (corpus striatum-globus pallidus) -----	237
481. 锥体外系 (皮质—脑桥—小脑系) The extrapyramidal system (cortex-pons-cerebellum system) -----	237
482. 自主神经系概观 General view of autonomic nervous system -----	238
483. 松果体 Pineal body -----	239
484. 甲状腺和甲状旁腺 Thyroid gland and parathyroid gland -----	239
485. 睾丸 Testis -----	239
486. 内分泌腺概观 General view of endocrine glands -----	239
487. 肾上腺 Suprarenal gland -----	239
488. 垂体的分部 Divisions of the hypophysis -----	239
489. 卵巢 Ovary -----	239