

英汉双语版

最新国际标准
解剖学术语

Wolf-Heidegger's Atlas of Human Anatomy 沃氏人体解剖学图谱

• 第5版 • 第2卷

总主编 Petra Köpf—Maier

主审 任惠民 曾志成

主译 张栓才 马东亮

李月英 任卫军

Head and Neck, Thorax, Abdomen,
Pelvis, CNS, Eye, Ear

头和颈, 胸, 腹, 盆腔, 中枢神经系统, 眼, 耳

KARGER

W 世界图书出版公司

Wolf-Heidegger's

Atlas of Human Anatomy

Volume 2

**Head and Neck, Thorax, Abdomen,
Pelvis, CNS, Eye, Ear**

5th, completely revised
and supplemented edition, 2000

866 figures of which 677 are in color

沃氏人体解剖学图谱

第 2 卷

头和颈，胸，腹，盆腔，
中枢神经系统，眼，耳

2000 年第 5 次完全修订版

插图 866 幅，其中彩图 677 幅

主 编	Petra Köpf-Maier
主 译	张栓才 马东亮 李月英 任卫军
责任编辑	任卫军

出版发行	世界图书出版西安公司
地 址	西安市南大街 17 号
邮 编	710002
电 话	029-7259974, 7265319
传 真	029-7279675, 7279676
E-mail	wmcxian@public.xa.sn.cn
印 刷	深圳中华商务联合印刷有限公司
经 销	各地新华书店经销
开 本	889 × 1194 1/16
字 数	1209.6 千字
插 图	1452 幅
印 张	47.25 印
版 次	2003 年 1 月第 1 版 2003 年 1 月第 1 次印刷
书 号	ISBN 7-5062-5482-4/R·574
定 价	580.00 元(全二卷)

☆版权所有，请勿擅用本书所有图片制作任何出版物，违者必究。

Contents

目 录

1-102 Head and Neck

头和颈

- 2-17 Skull
颅
- 18-25 Bones of the skull
颅骨
- 26-27 Temporomandibular joint
颞下颌关节
- 28-32 Superficial and deep muscles of the scalp
and face
头面部浅、深层肌肉
- 33 Cervical fascia
颈筋膜
- 34-37 Muscles of the neck
颈部肌肉
- 38-43 Oral cavity and teeth
口腔和牙齿
- 44-45 Salivary glands and tonsils
唾液腺和扁桃体
- 46-47 Tongue
舌
- 48-53 Pharynx
咽
- 54-57 External nose and nasal cavity
外鼻和鼻腔
- 58-63 Sections and tomograms of the face
面部断层及影像
- 64-69 Larynx
喉
- 70-71 Thyroid gland
甲状腺
- 72-75 Sections and tomograms of the neck
颈部断层及影像
- 76-80 Blood vessels of the head and neck
头颈部血管

- 81 Lymphatic vessels and lymph nodes of
the head and neck
头颈部淋巴管和淋巴结
- 82-83 Cutaneous innervation of the head and neck
头颈部皮神经分布
- 84-90 Blood vessels and nerves of the head
头部血管和神经
- 91-101 Blood vessels and nerves of the neck
颈部血管和神经

103-168 Thoracic Viscera

胸腔脏器

- 104 Mediastinum and thymus
纵隔和胸腺
- 105-107 Esophagus
食管
- 108-110 Trachea and bronchi
气管和支气管
- 111-117 Lungs, bronchial tree, and broncho-
pulmonary segments
肺, 支气管树, 支气管肺段
- 118 Aortic arch and its branches
主动脉弓及其分支
- 119-121 Pulmonary arteries and bronchial tree
肺动脉和支气管树
- 122-123 Pericardial sac
心包
- 124-127 Heart and great blood vessels
心脏和大血管
- 128-131 Sections and tomograms of the heart
心脏断层
- 132-139 Cavities and valves of the heart
心腔和心瓣膜
- 140-141 Conducting system of the heart and myocardium
心脏传导系统和心肌

- 142-148 Arteries and veins of the heart
心脏血管
- 149-153 Thoracic viscera
胸腔脏器
- 154-161 Sections and tomograms of the thoracic viscera
胸腔断层和影像
- 162-165 Large blood vessels and lymphatic vessels
in the mediastinum
纵隔内的大血管和淋巴管
- 166-167 Autonomic nervous system in the thorax
and neck
颈部和胸部自主神经系统

169-262 Abdominal and Pelvic

Viscera

腹腔和盆腔脏器

- 170-171 Peritoneal cavity
腹膜腔
- 172 Surface projections of abdominal viscera
腹部脏器体表投影
- 173-179 Stomach, small intestine, colon, and rectum
胃, 小肠, 结肠, 直肠
- 180-187 Liver, segmentation of the liver, gallbladder,
and bile duct system
肝, 肝段, 胆囊, 胆道系统
- 188-189 Pancreas and spleen
胰和脾
- 190-195 Viscera of the upper and lower abdomen
上、下腹部脏器
- 196-203 Blood vessels and lymph nodes in the
abdomen
腹部血管和淋巴结
- 204-207 Large intestine and posterior abdominal wall
大肠和腹后壁
- 208-217 Kidneys, suprarenal glands, renal blood vessels,
renal pelvis, and ureter
肾, 肾上腺, 肾血管, 肾盂, 输尿管
- 218-219 Great blood vessels in the retroperitoneal space
腹膜后隙大血管
- 220-225 Sections and tomograms of the abdominal viscera
腹部断层及影像

- 226-227 Lumbosacral plexus
腰骶丛
- 228-229 Great blood vessels in the lower retroperitoneal
space and pelvis
腹膜后隙下部和盆部的大血管
- 230-231 Blood vessels and nerves of the rectum
直肠的血管和神经
- 232-245 Male and female pelvis with urogenital viscera
and blood vessels
男、女盆部及其泌尿生殖系脏器和血管
- 246-247 Connective tissue in the lesser pelvis
小骨盆的结缔组织
- 248-249 Autonomic nervous system in the
retroperitoneal space
腹膜后隙的自主神经系统
- 250-261 Sections and tomograms of the female and
male pelvis
男、女性盆部断层

263-282 Pelvic Diaphragm and

External Genitalia

盆膈和外生殖器

- 264-267 Pelvic diaphragm and perineum
盆膈和会阴
- 268-269 External genitalia of a female
女性外生殖器
- 270-271 Testis and epididymis
睾丸和附睾
- 272-273 Spermatic cord and inguinal region of a male
精索和腹股沟区
- 274-278 External genitalia of a male
男性外生殖器
- 279-281 Blood vessels and nerves of the perineal region
会阴区血管和神经

283-362 Central Nervous System

中枢神经系统

- 284-288 Spinal cord, Spinal meninges, and blood

vessels of the vertebral canal

脊髓, 脊髓被膜, 椎管的血管

289-302 Cranial meninges and blood vessels of the
cranial meninges and the brain

脑膜、脑和脑膜的血管

303-306 Brain

脑

307-311 Cerebellum and brainstem

小脑和脑干

312-319 Cerebrum

大脑(端脑)

320-323 Ventricles of the brain and subarachnoid space

脑室和蛛网膜下隙

324-325 Fornix, hippocampus, and limbic system

穹隆, 海马, 边缘系统

326 Choroid plexuses

脉络丛

327-328 Thalamus, hypothalamus, and midbrain

丘脑, 下丘脑, 中脑

329-332 Nuclei of the forebrain and internal capsule

前脑核和内囊

333 Nerve fascicules of the cerebrum

大脑神经束

334 Cerebellorubral connections

小脑红核联系

335 Visual pathway

视觉通路

336-362 Sections and tomograms of the brain

脑断层及影像

378-383 Contents and topography of the orbital cavity

眼眶内容及其解剖

384-387 Sections and tomograms of the orbital cavity

眼眶断层及影像

389-410 Vestibulocochlear Organ

前庭蜗器

390-392 External ear and tympanic membrane

外耳和鼓膜

393-399 Middle ear with mastoid air cells, tympanic
cavity, facial canal, pharyngotympanic tube,
and auditory ossicles

中耳及乳突小房, 鼓室, 面神经管,
咽鼓管, 听小骨

400-405 Bony and membranous labyrinth with
internal ear

内耳及骨迷路和膜迷路

406-409 Sections and tomograms of the petrous part
of temporal bone

颞骨岩部断层及影像

411 Subject Index

主题词索引

363-388 Visual Organ and

Orbital Cavity

视器和眼眶

364-366 Eye, lacrimal apparatus, and eyelids

眼, 泪器, 眼睑

367-369 Orbital cavity

眼眶

370-371 Extra-ocular muscles

眼外肌

372-377 Eyeball

眼球

Contents of Volume 1:

第1卷内容:

Systemic Anatomy, Body Wall,

Upper and Lower Limbs

系统解剖学, 体壁, 上、下肢

Head and Neck

头和颈

a



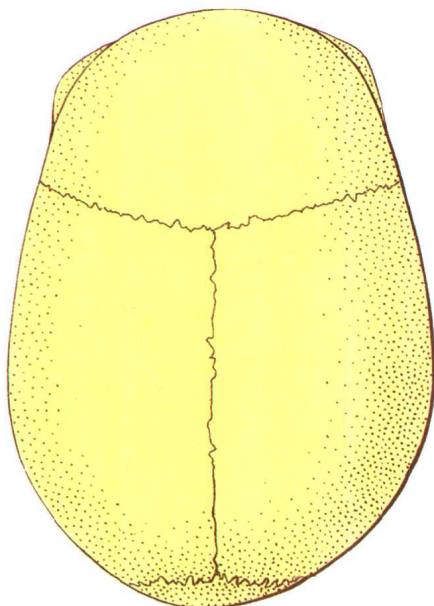

b



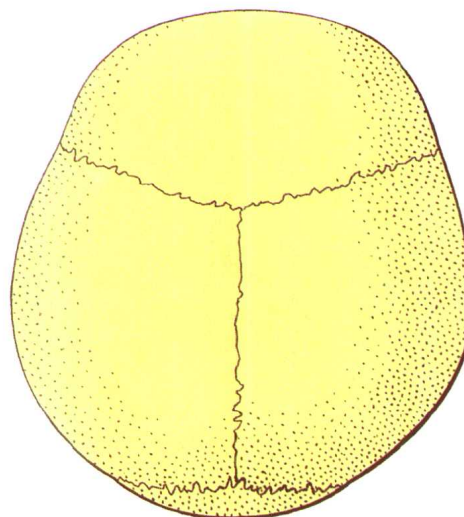

c



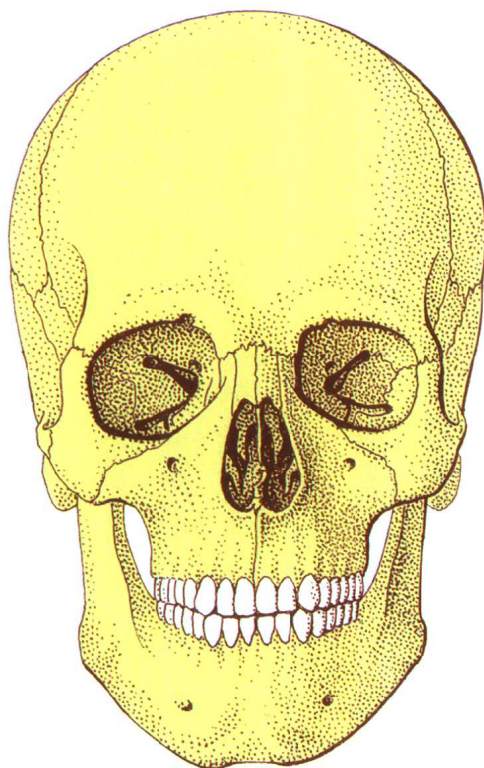

d



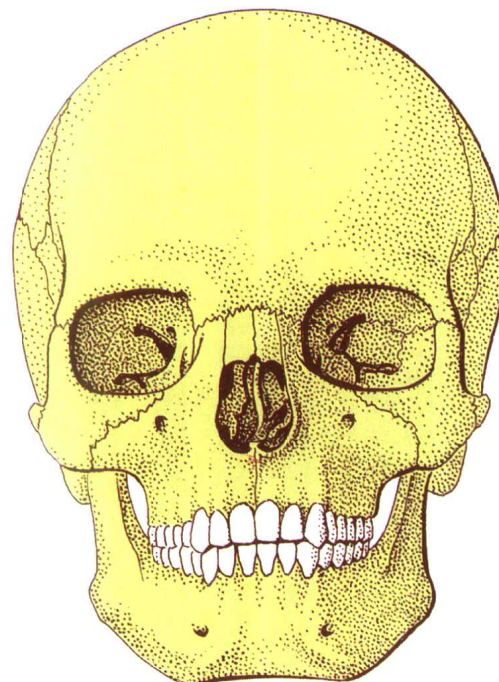

2 Shape differences of skull (= cranium) 颅骨的形状差异

a, b Skull cap = calvaria, superior aspect (vertical aspect) 颅盖+上面观

c, d Skull = cranium, facial aspect (frontal aspect) 颅前面观

a Long (dolichocephalic) skull 长颅

b Broad (brachycephalic) skull 宽颅

c Long (dolichocephalic) skull with a narrow face (leptoprosopia) 长颅窄面

d Broad (brachycephalic) skull with a broad face (euryprosopia) 宽颅宽面

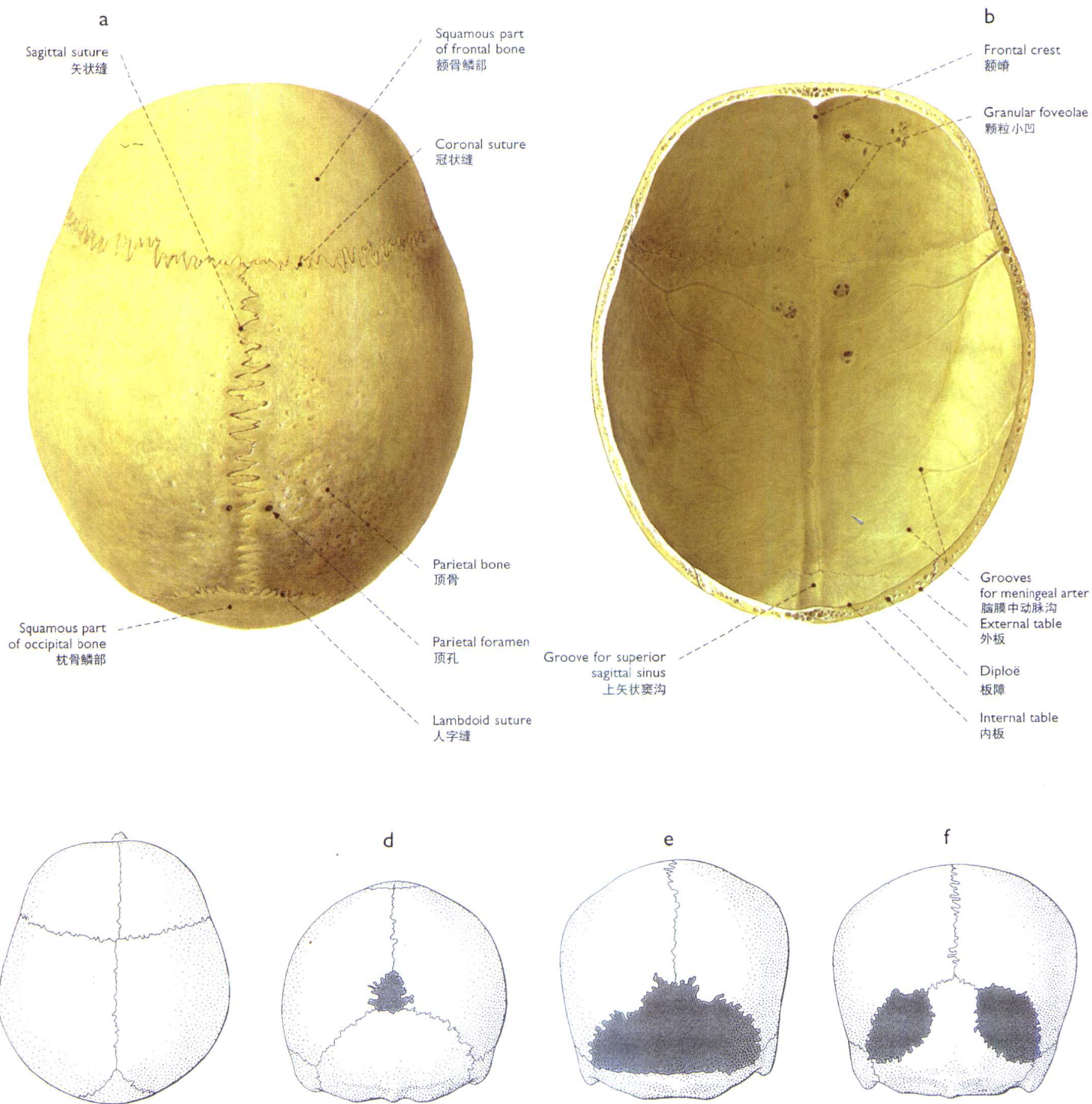

3 Skull cap (= calvaria) and sutural bones 颅盖和缝骨

- a Superior aspect (vertical aspect) (50%) 上面观
- b Inferior aspect (internal aspect) (50%) 下面观
- c Persisting frontal suture 永久额状缝
- d Sutural bone (gray) in the sagittal suture 矢状缝的缝骨(灰)
- e Inca bone (interparietal bone) (gray) 顶骨(灰)
- f Sutural bones (gray) in the lambdoid suture 人字缝的缝骨(灰)

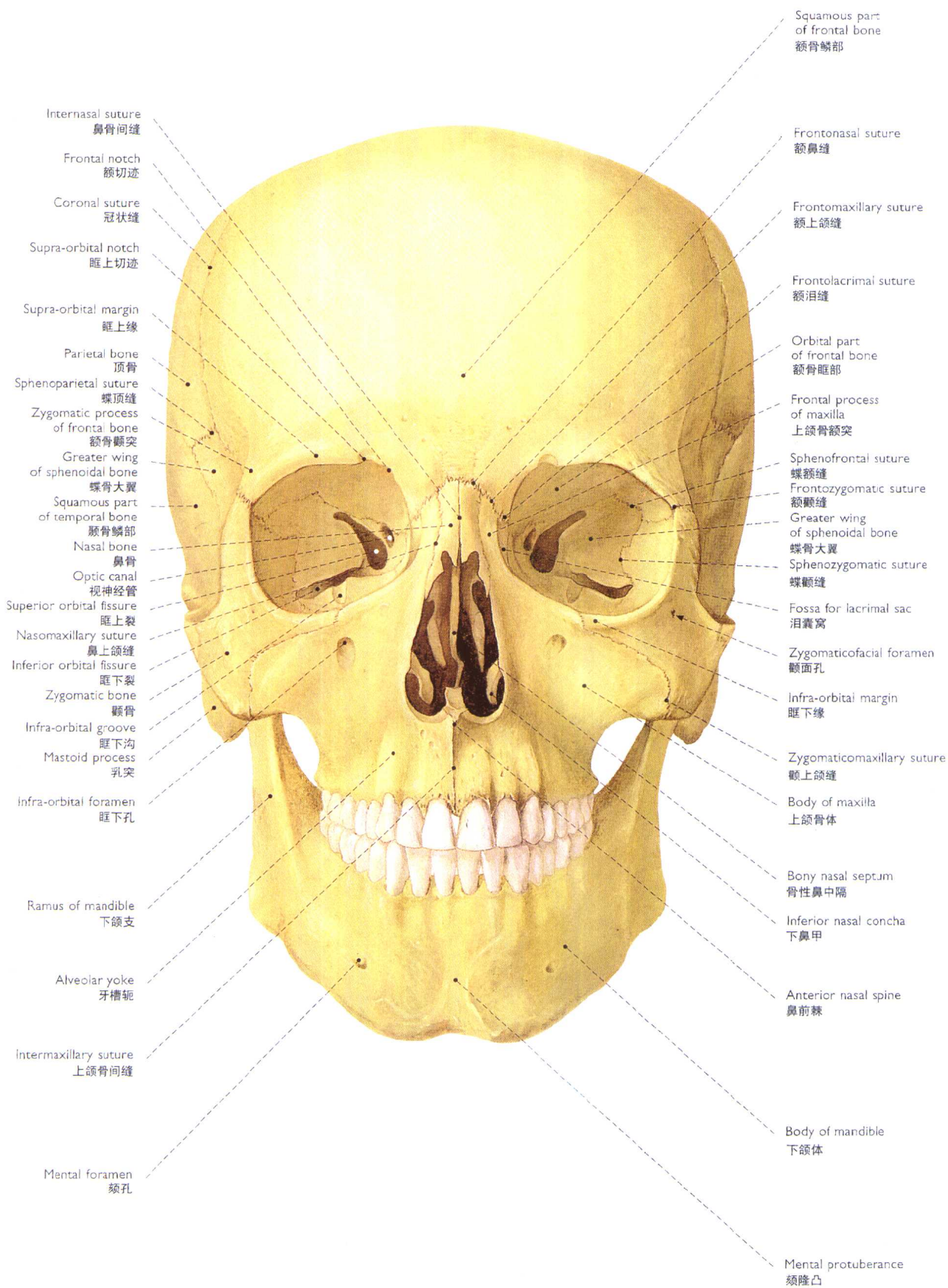

4 Skull = Cranium (75%) 颅
Facial aspect (frontal aspect) 前面观



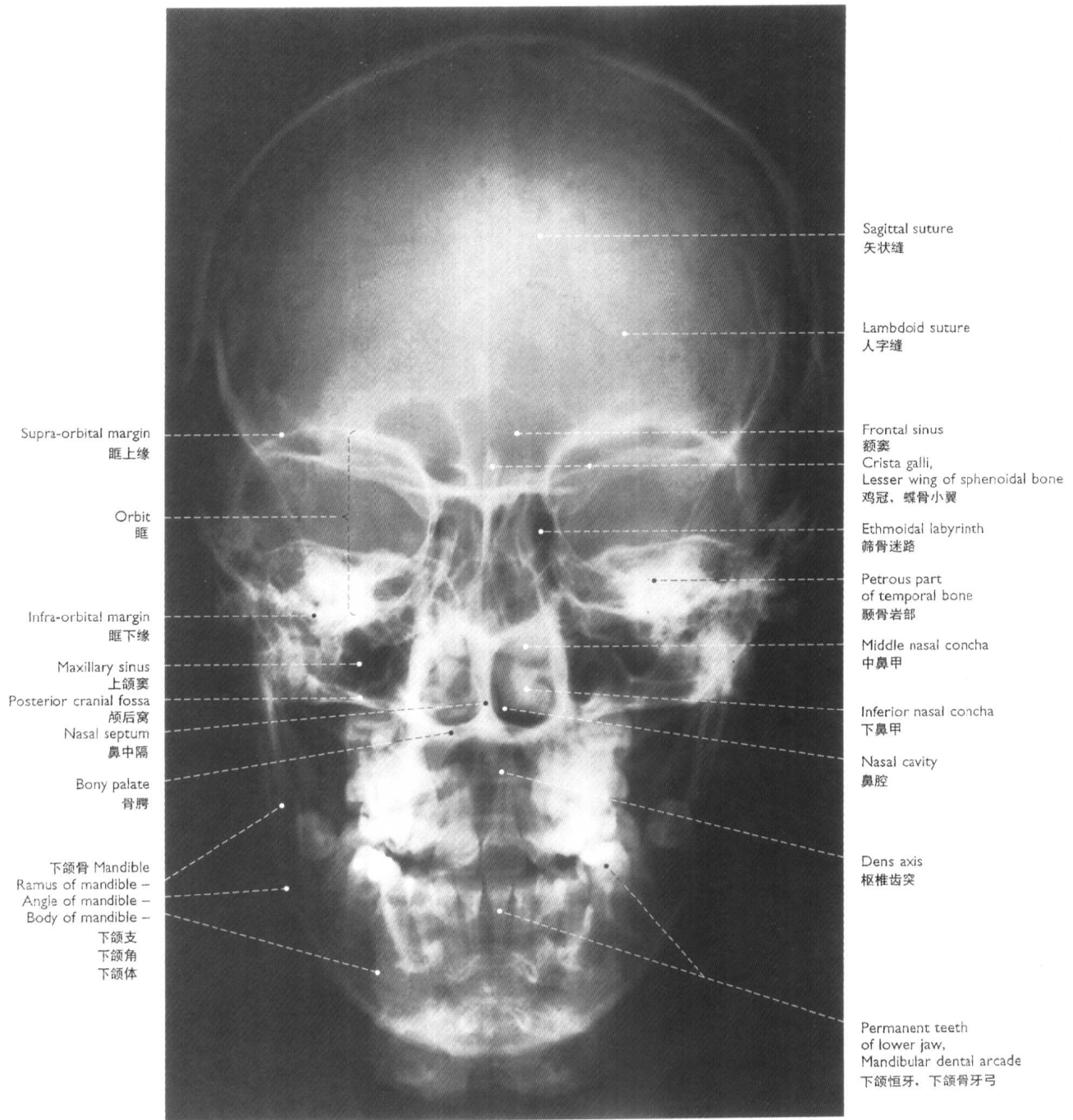

5 Skull = Cranium (75%) 颅

Postero-anterior radiograph of the skull of a young female 年轻女性颅前后位X线照片



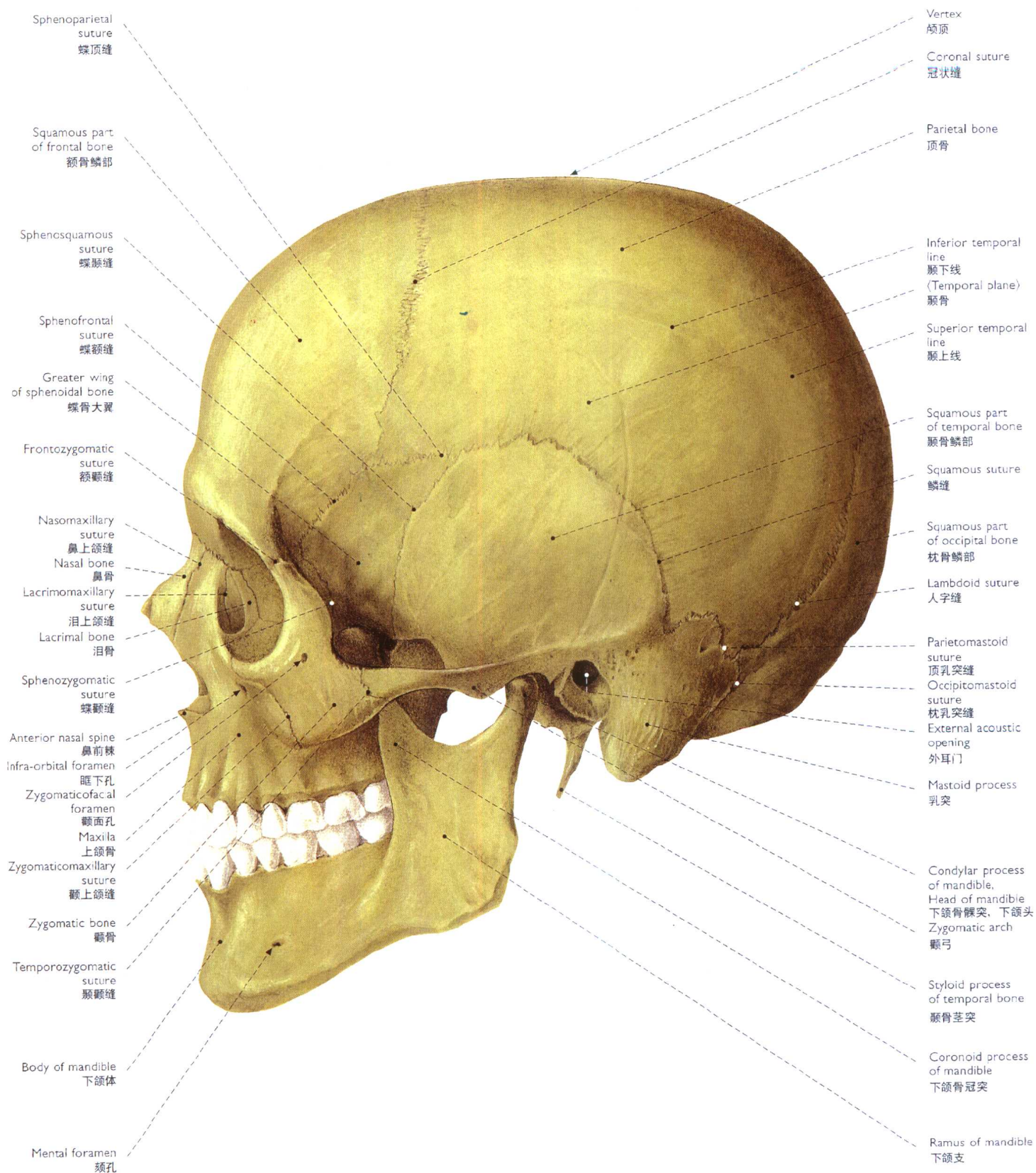

6 Skull = Cranium (75%) 颅

Left lateral aspect 左侧面观



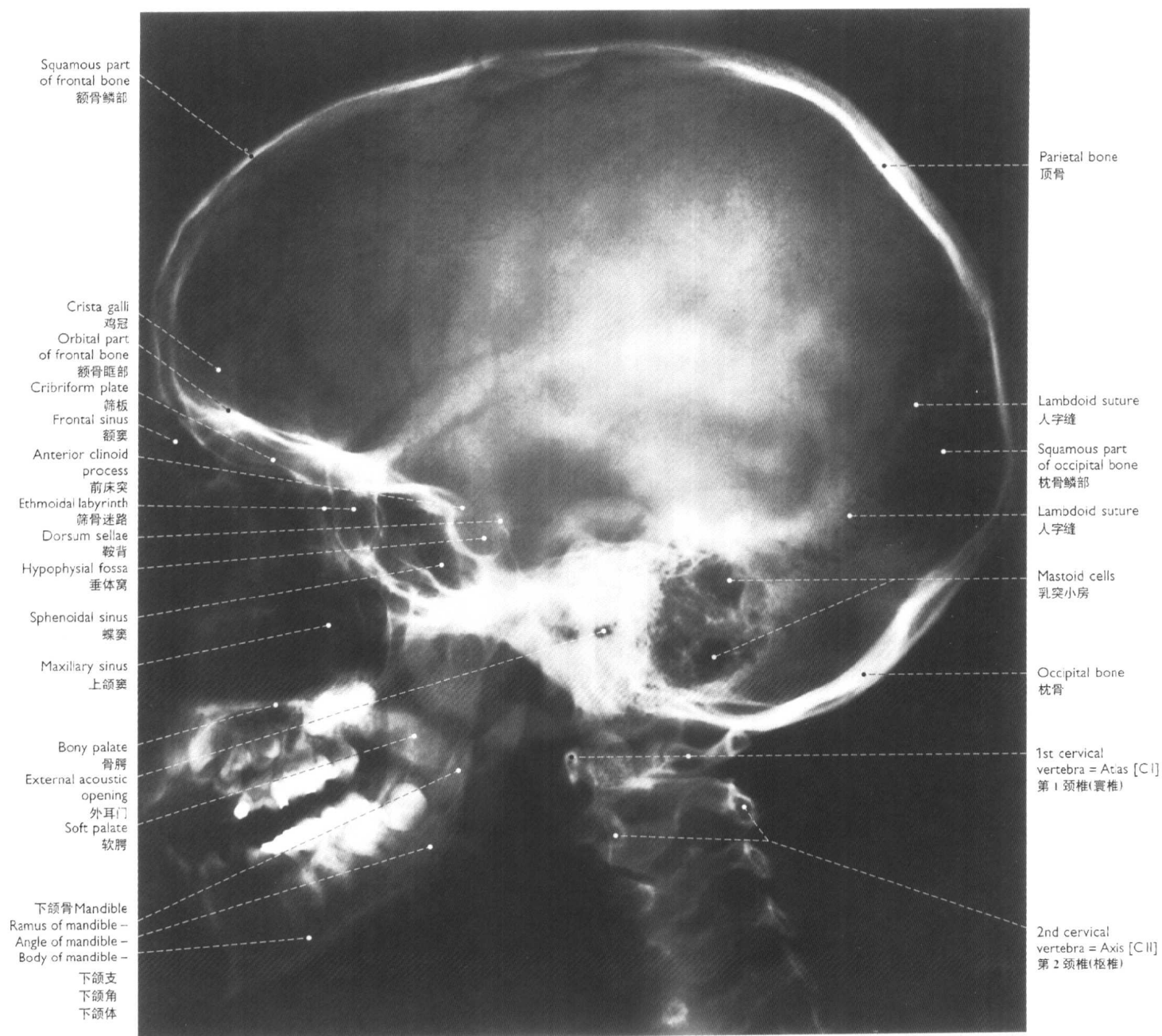

7 Skull = Cranium (75%) 颅

Lateral radiograph of the skull of a young female 年轻女性颅侧位X线照片



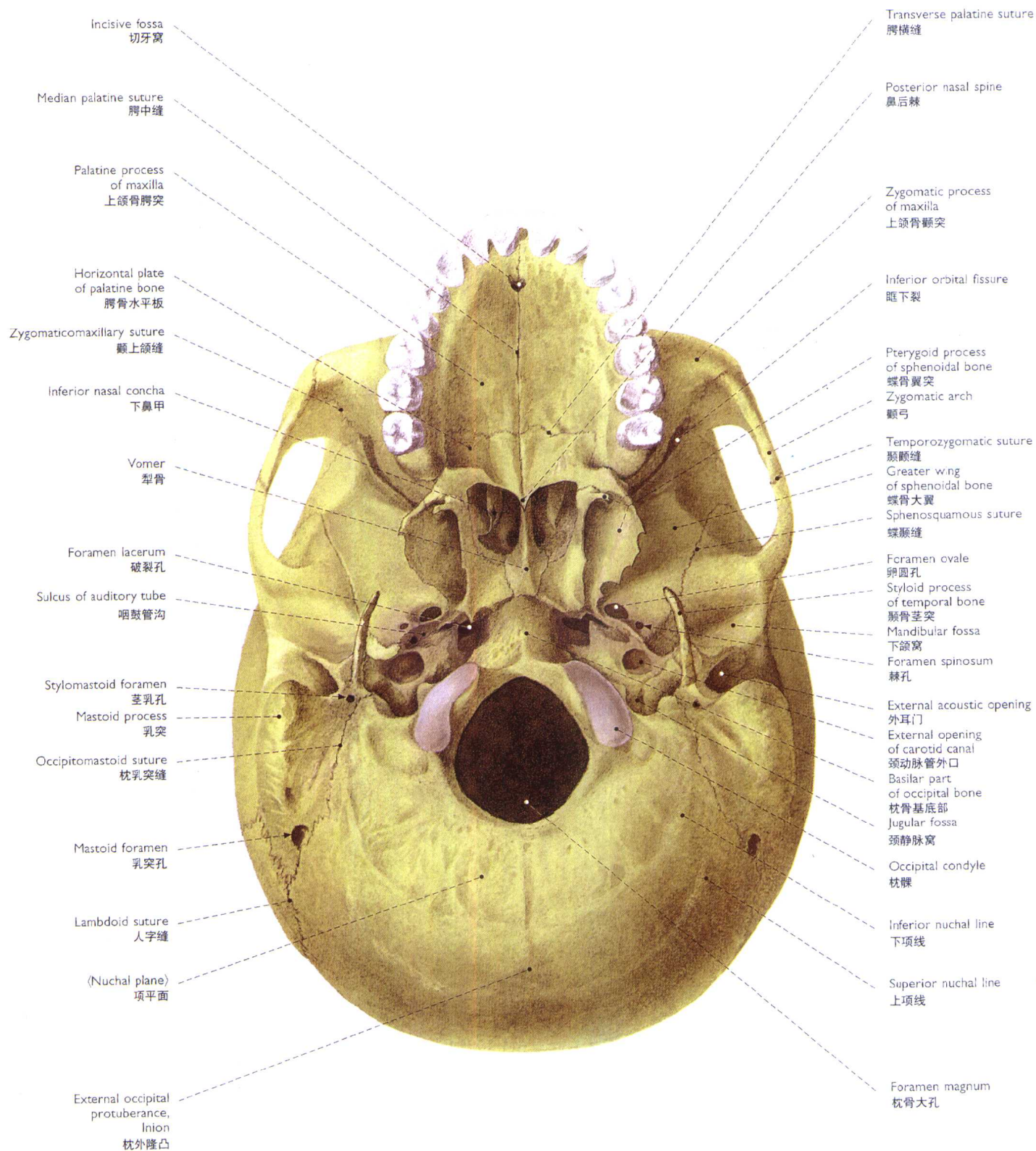

8 External surface of cranial base (75%) 颅底外面

Inferior aspect 下面观



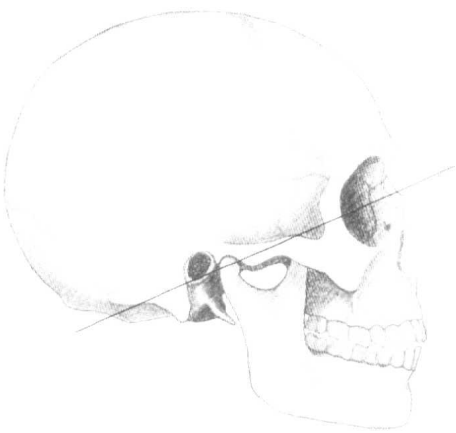

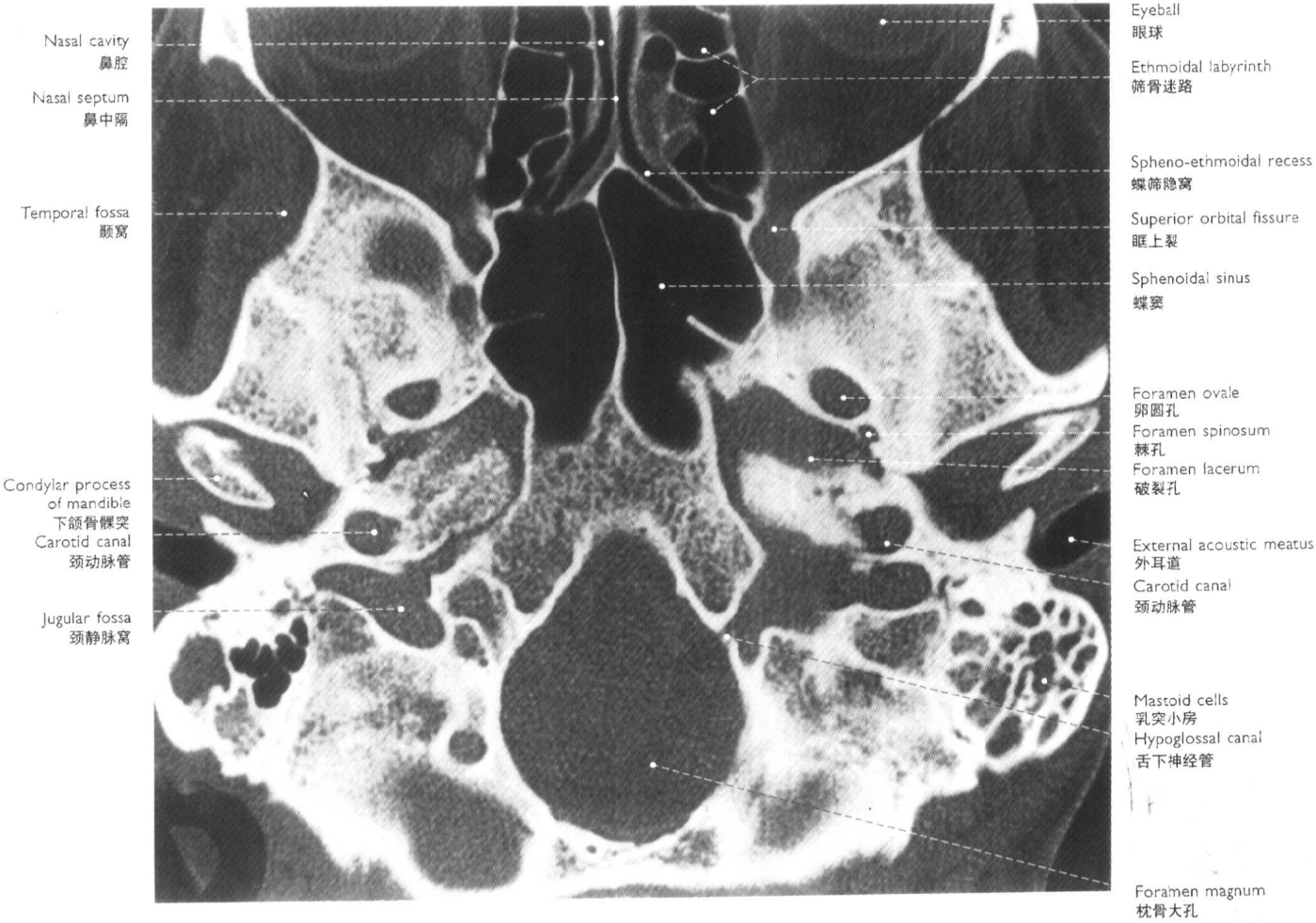

9 Cranial base (100%) 颅底

Transverse computed tomogram (CT), 计算机横断层扫描
bone window, plane as indicated in the sketch above 上图示骨窗所在平面



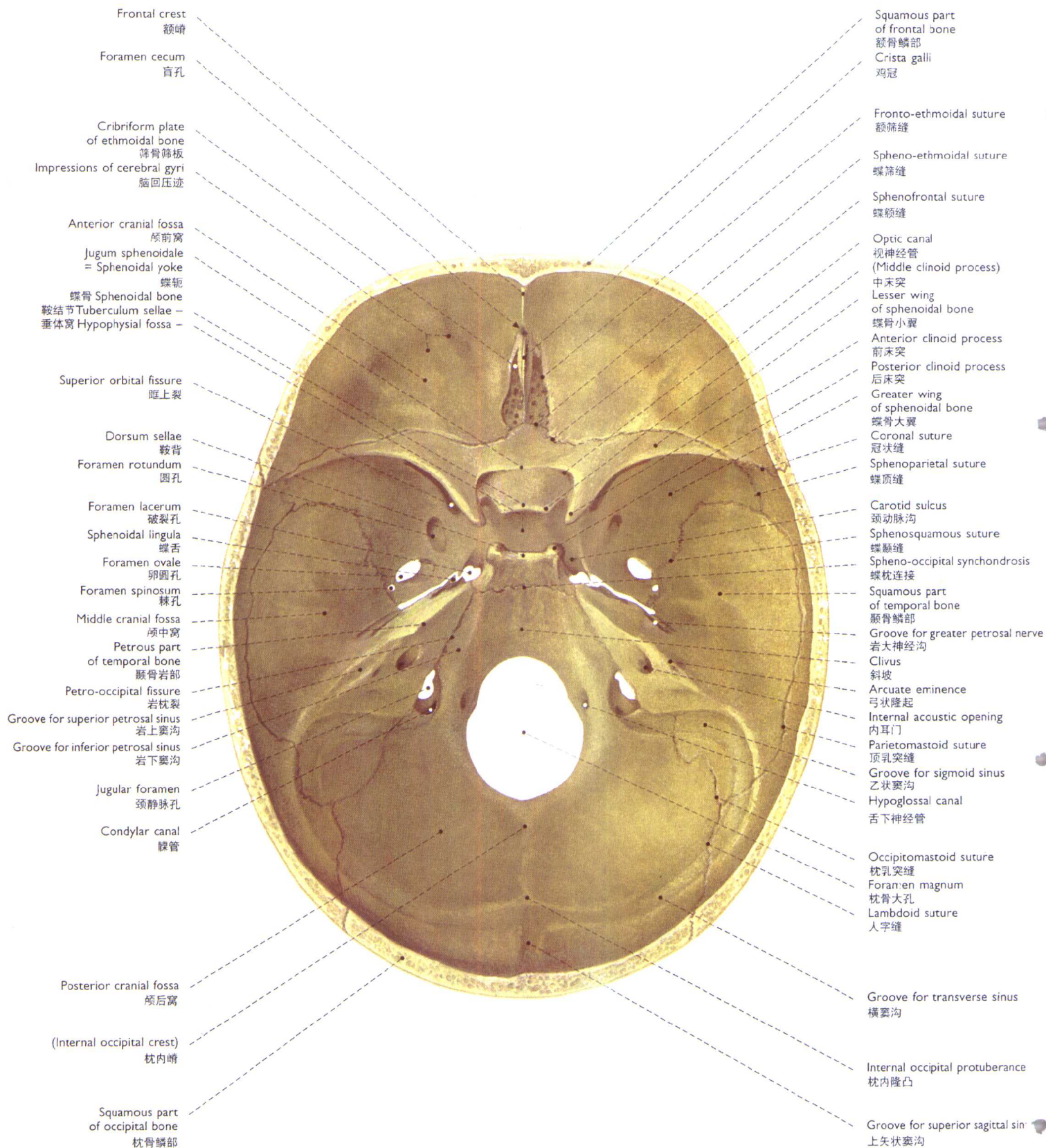

10 Internal surface of cranial base (75%) 颅底内面

Superior aspect (vertical aspect) 上面观



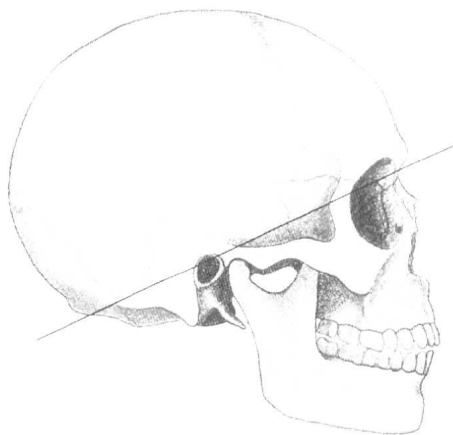

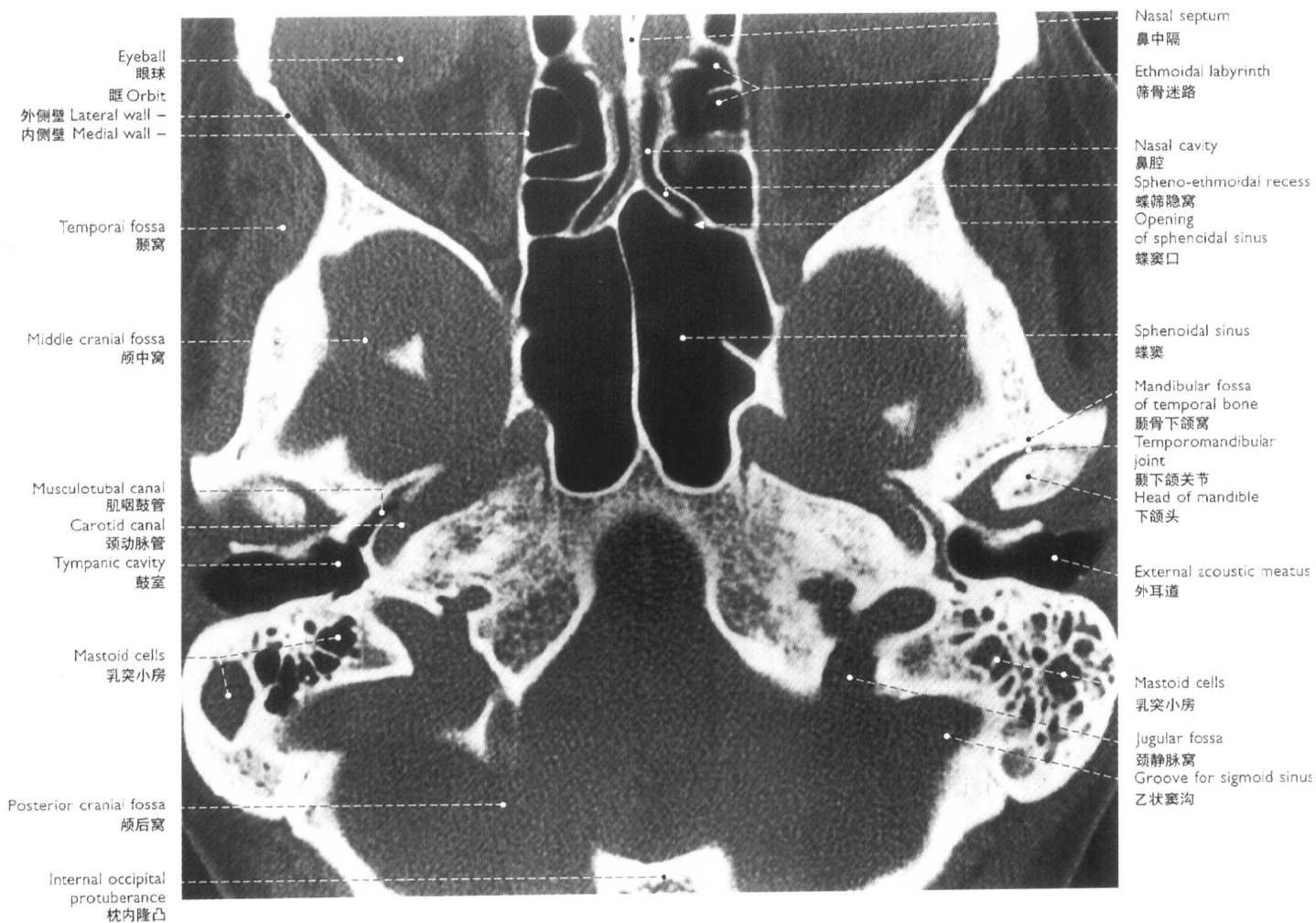

11 Cranial base (100%) 颅底

Transverse computed tomogram (CT), 计算机横断层扫描
bone window, plane as indicated in the sketch above 上图示骨窗所在平面